Axial Image



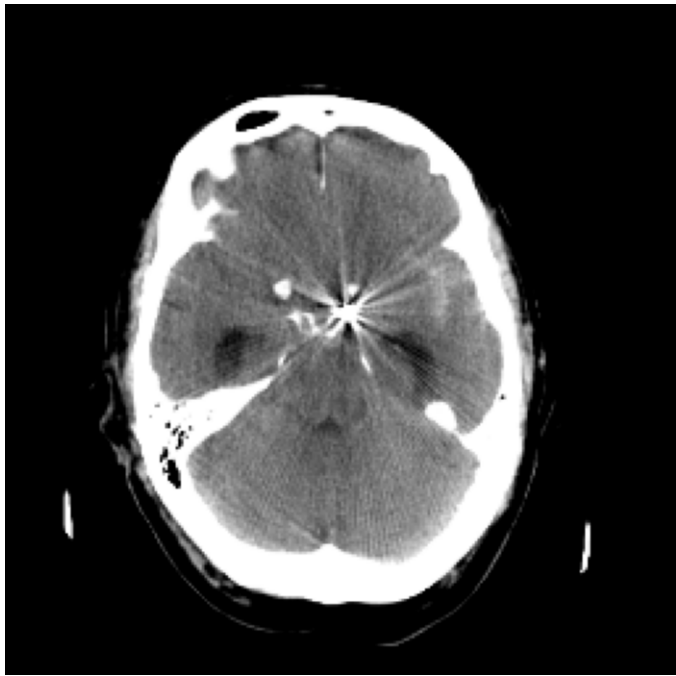

Axial Ground Truth



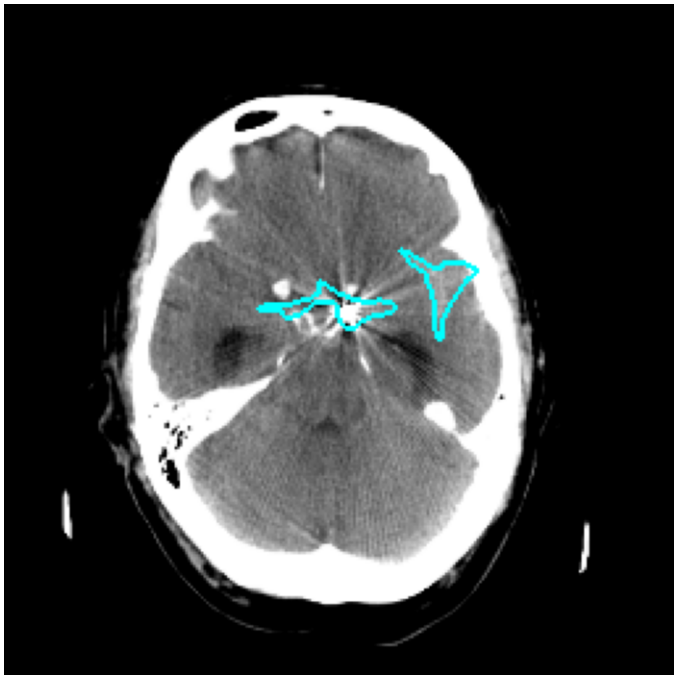

Axial Eval Composite

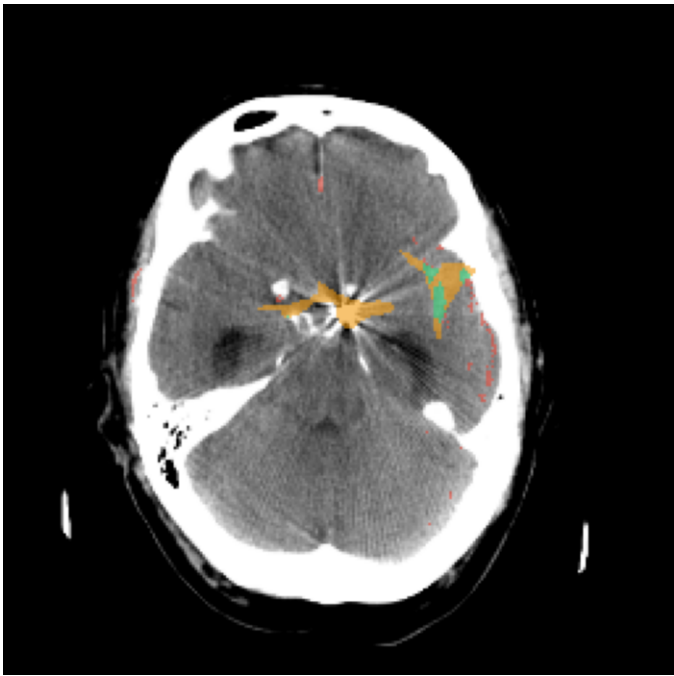

Patient: BHSD_0013
Dice: 0.1252 | IoU: 0.0668
Prec: 0.1235 | Rec: 0.1269 | Spec: 0.9990
TP: 602 | FP: 4274 | FN: 4142 | TN: 4185286
GT Vol: 4744 | Pred Vol: 4876
Over-seg: +90.1% | Under-seg: -87.3%

Diagnosis:
Severe over-segmentation; spurious false-positive clusters present.

- True Positive (TP)
- False Positive (FP)
- False Negative (FN)
- Ground Truth

Coronal Image



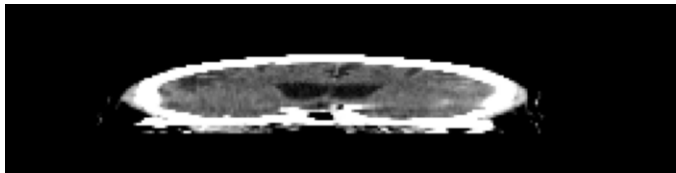

Coronal Ground Truth



Coronal Eval Composite



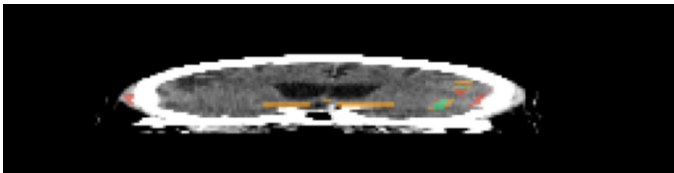

Sagittal Image



Sagittal Ground Truth



Sagittal Eval Composite

