Axial Image



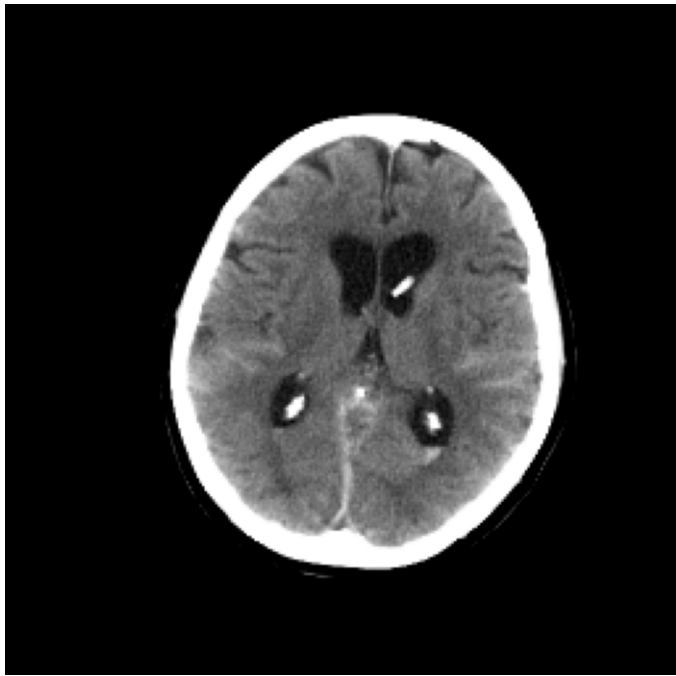

Axial Ground Truth



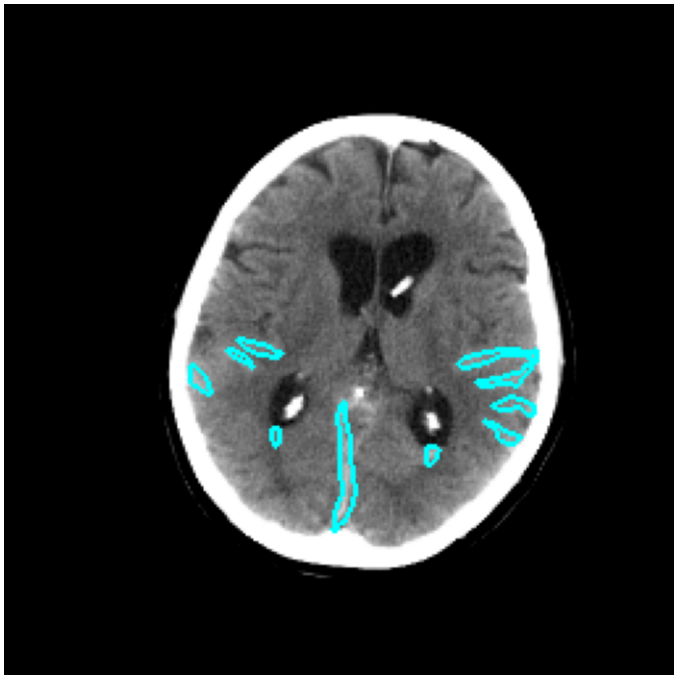

Axial Eval Composite

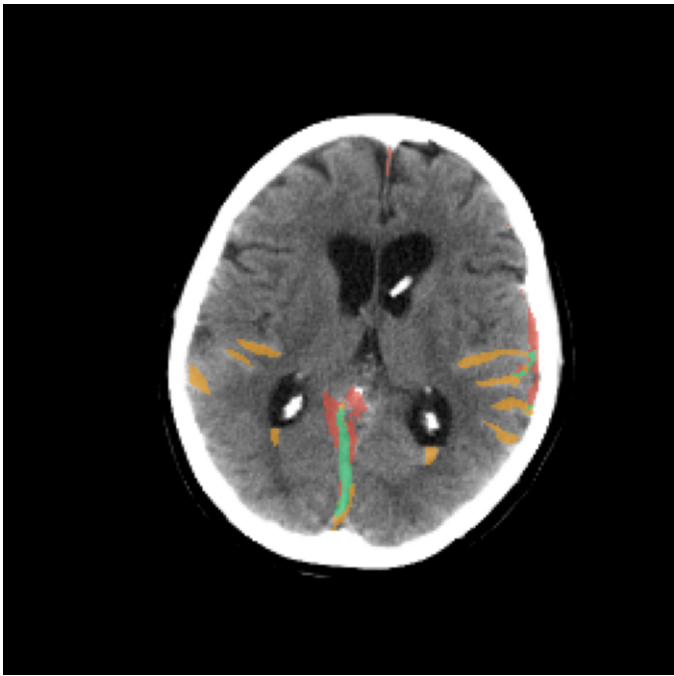

Patient: BHSD_0019
Dice: 0.1810 | IoU: 0.0995
Prec: 0.1212 | Rec: 0.3576 | Spec: 0.9985
TP: 846 | FP: 6134 | FN: 1520 | TN: 4185804
GT Vol: 2366 | Pred Vol: 6980
Over-seg: +259.3% | Under-seg: -64.2%

Diagnosis:
Severe over-segmentation; spurious false-positive clusters present.

- True Positive (TP)
- False Positive (FP)
- False Negative (FN)
- Ground Truth

Coronal Image



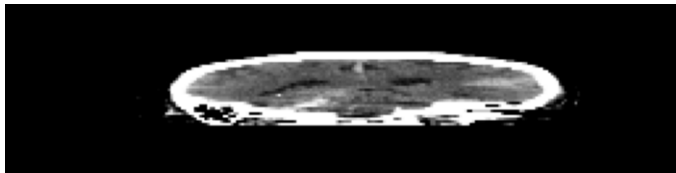

Coronal Ground Truth



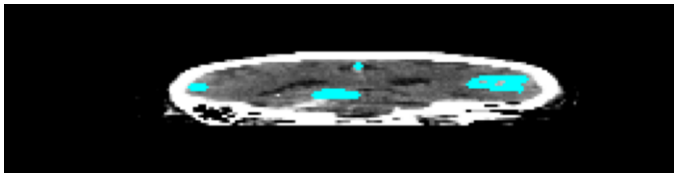

Coronal Eval Composite



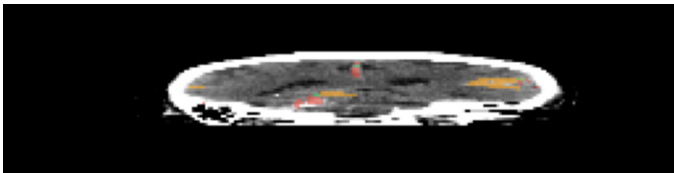

Sagittal Image



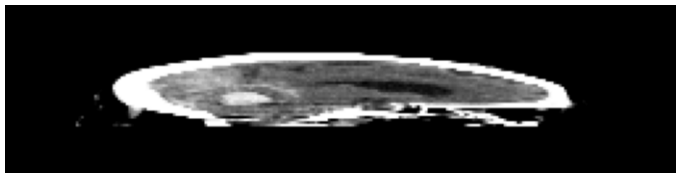

Sagittal Ground Truth



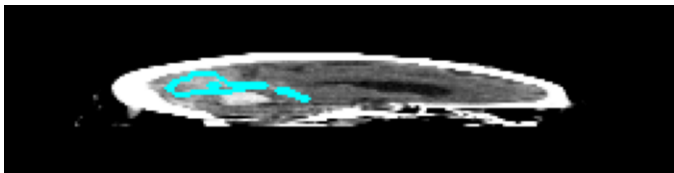

Sagittal Eval Composite

