Axial Image



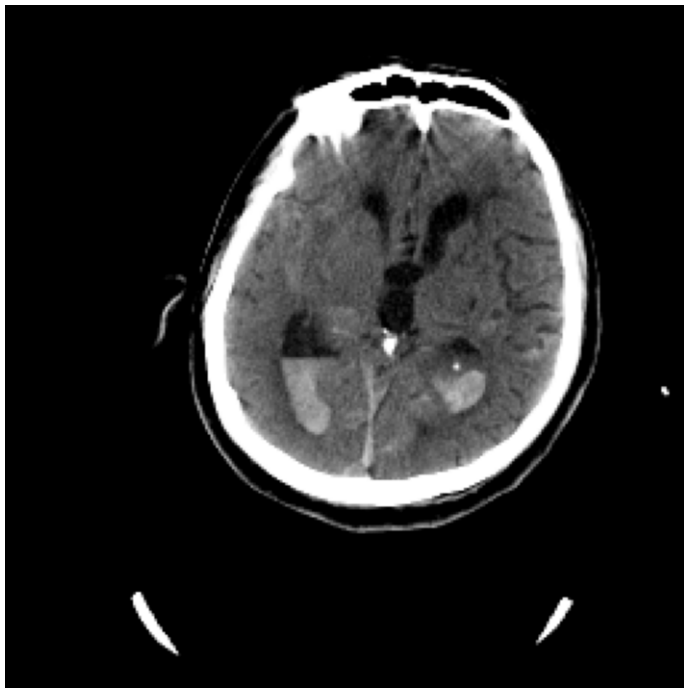

Axial Ground Truth



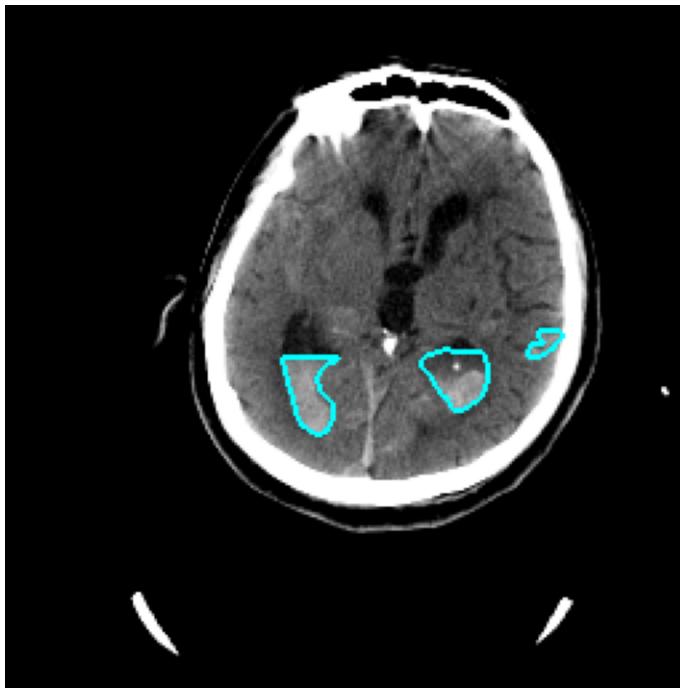

Axial Eval Composite

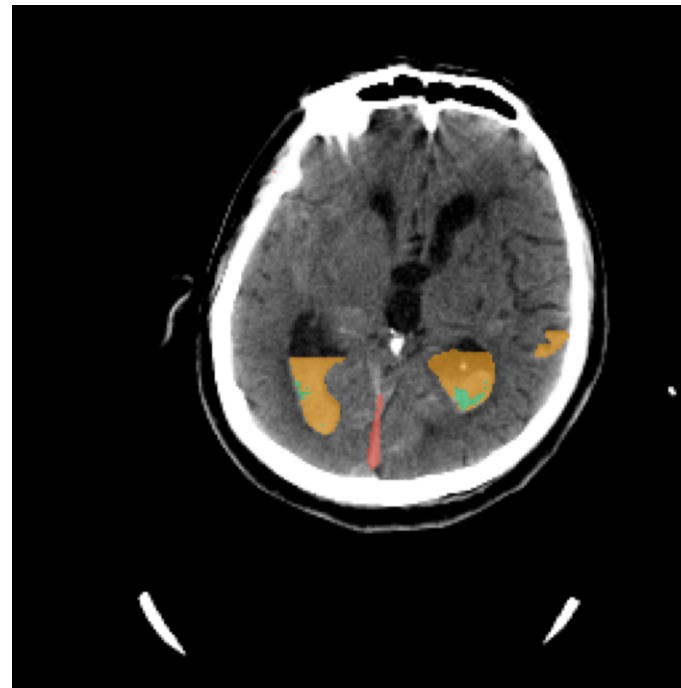

Patient: BHSD_0027
Dice: 0.0586 | IoU: 0.0302
Prec: 0.0738 | Rec: 0.0485 | Spec: 0.9992
TP: 264 | FP: 3311 | FN: 5174 | TN: 4185555
GT Vol: 5438 | Pred Vol: 3575
Over-seg: +60.9% | Under-seg: -95.1%

Diagnosis:
Severe under-segmentation; missed significant hemorrhage portions.

True Positive (TP)
False Positive (FP)
False Negative (FN)
Ground Truth

Coronal Image



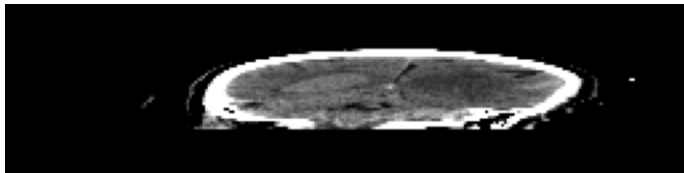

Coronal Ground Truth



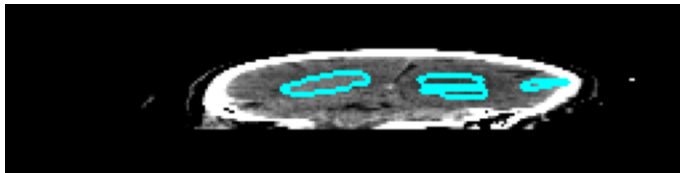

Coronal Eval Composite



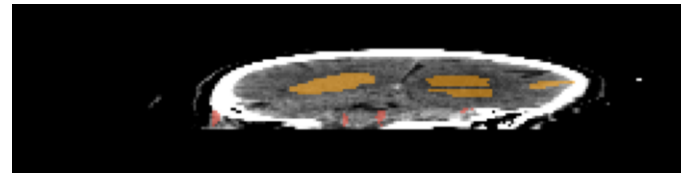

Sagittal Image



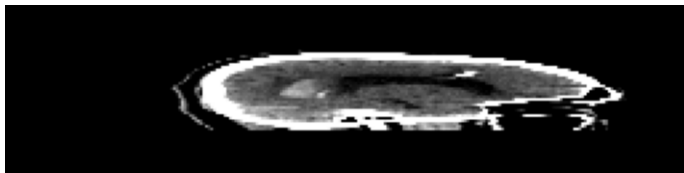

Sagittal Ground Truth



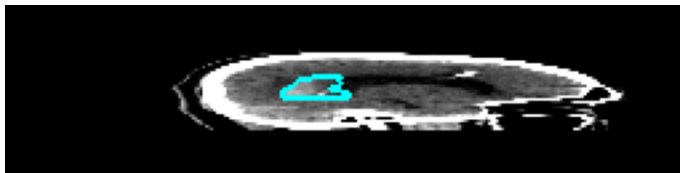

Sagittal Eval Composite

