Axial Image



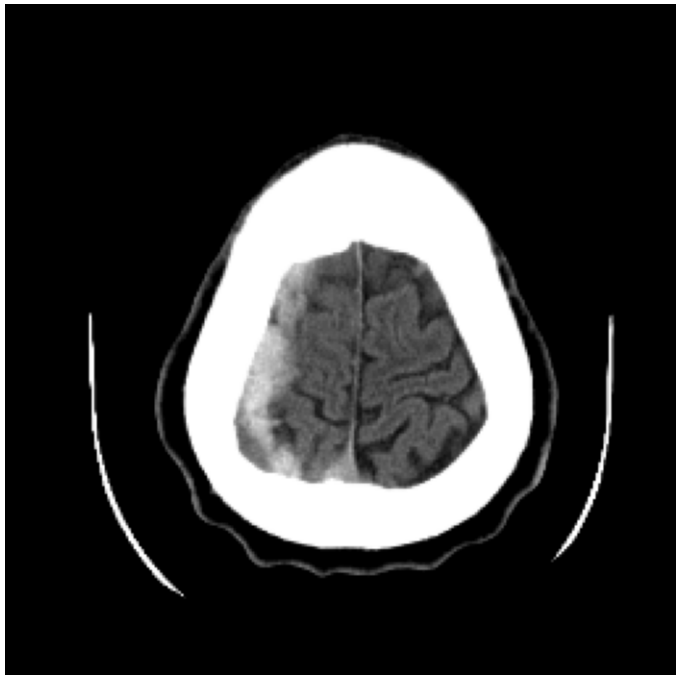

Axial Ground Truth



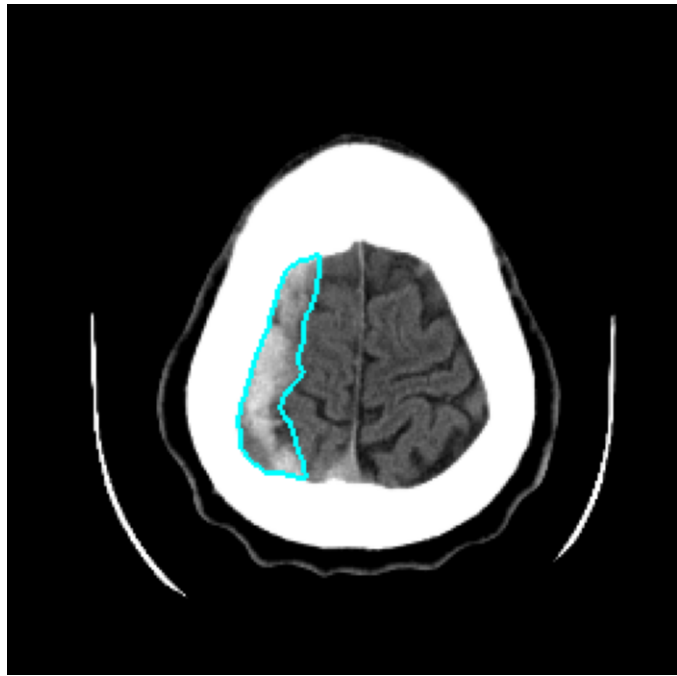

Axial Eval Composite

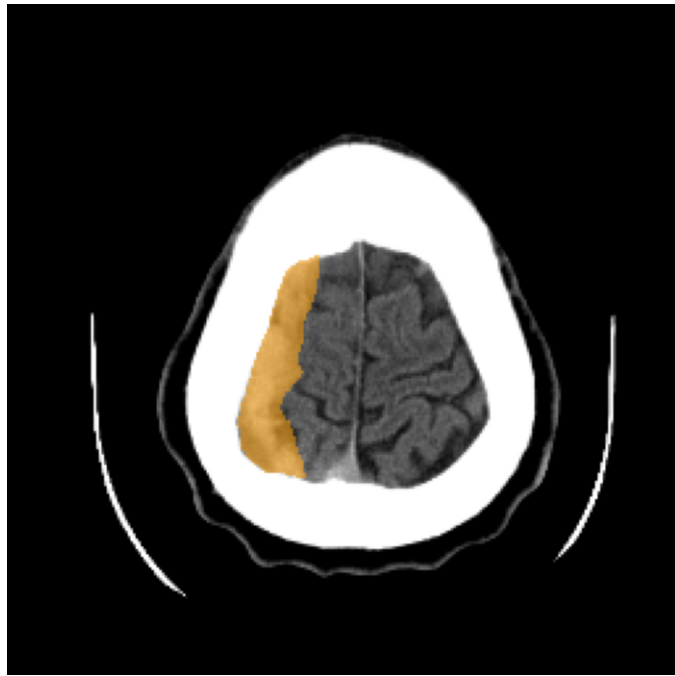

Patient: BHSD_0035
Dice: 0.0000 | IoU: 0.0000
Prec: 0.0000 | Rec: 0.0000 | Spec: 0.9962
TP: 0 | FP: 15844 | FN: 4434 | TN: 4174026
GT Vol: 4434 | Pred Vol: 15844
Over-seg: +357.3% | Under-seg: -100.0%

Diagnosis:
Severe over-segmentation; spurious false-positive clusters present.

True Positive (TP)
False Positive (FP)
False Negative (FN)
Ground Truth

Coronal Image



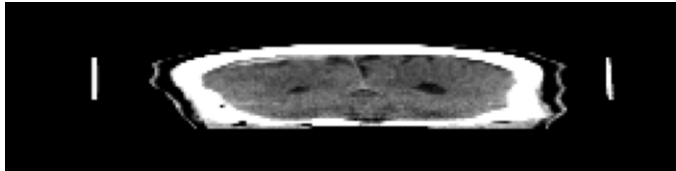

Coronal Ground Truth



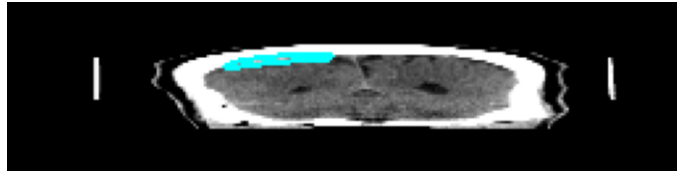

Coronal Eval Composite



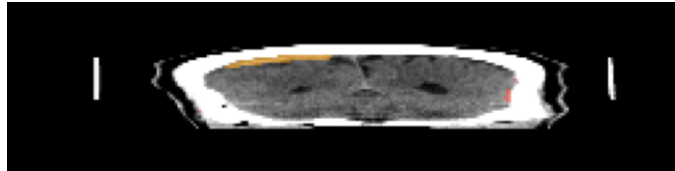

Sagittal Image



Sagittal Ground Truth



Sagittal Eval Composite

