Axial Image



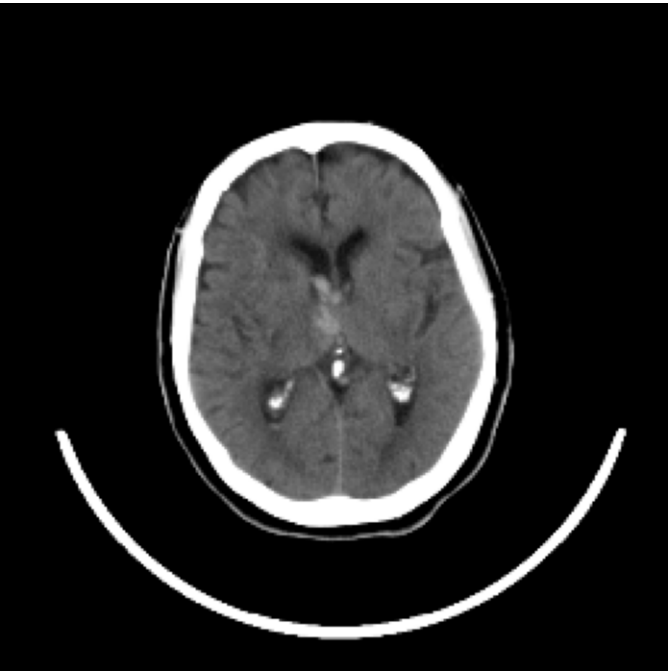

Axial Ground Truth



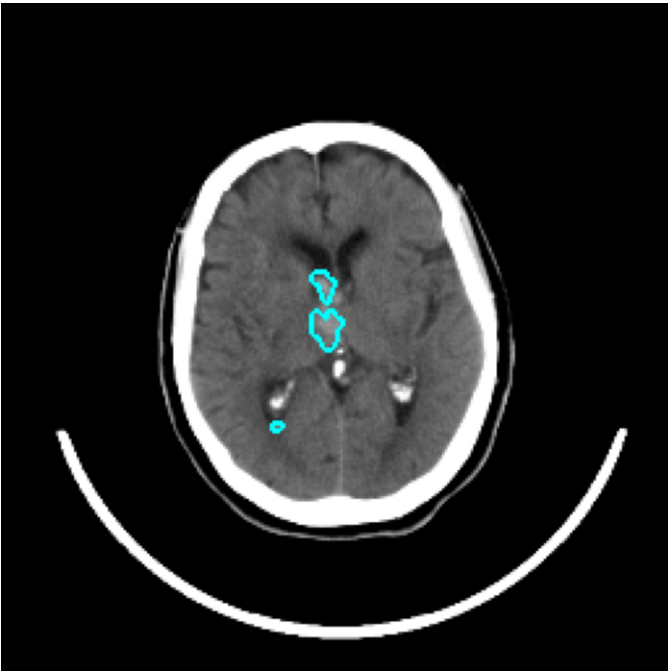

Axial Eval Composite



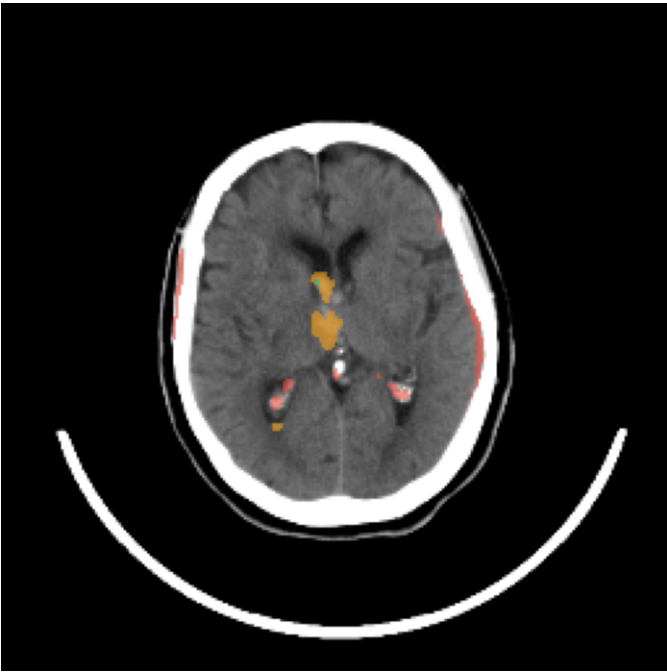

Patient: BHSD_0037
Dice: 0.0165 | IoU: 0.0083
Prec: 0.0102 | Rec: 0.0435 | Spec: 0.9994
TP: 28 | FP: 2714 | FN: 616 | TN: 4190946
GT Vol: 644 | Pred Vol: 2742
Over-seg: +421.4% | Under-seg: -95.7%

Diagnosis:
Model struggled to segment small lesion structure.

- True Positive (TP)
- False Positive (FP)
- False Negative (FN)
- Ground Truth

Coronal Image



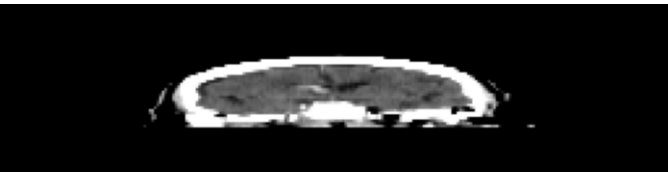

Coronal Ground Truth



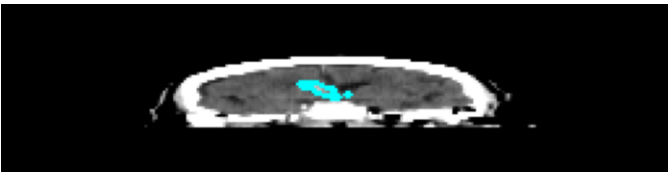

Coronal Eval Composite



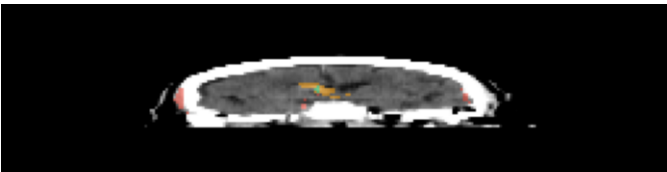

Sagittal Image



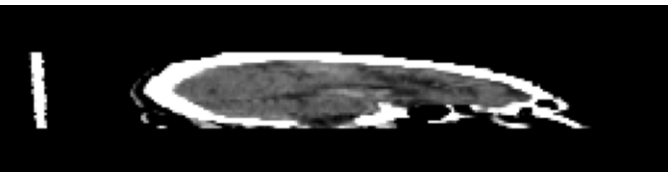

Sagittal Ground Truth



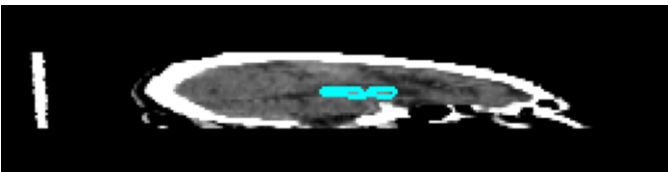

Sagittal Eval Composite

