Axial Image



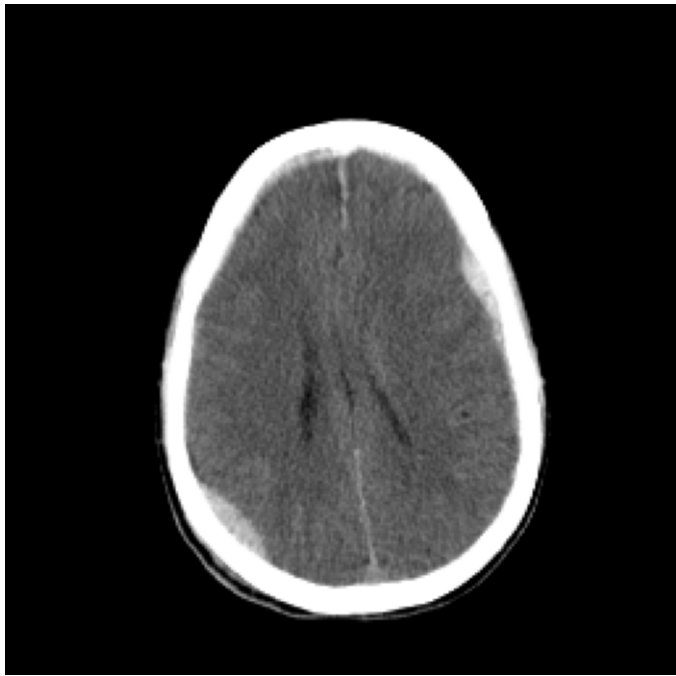

Axial Ground Truth



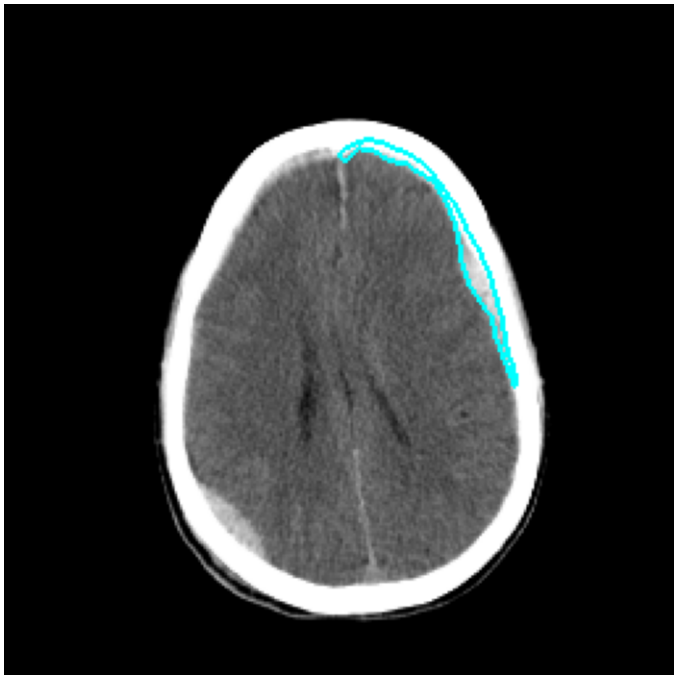

Axial Eval Composite



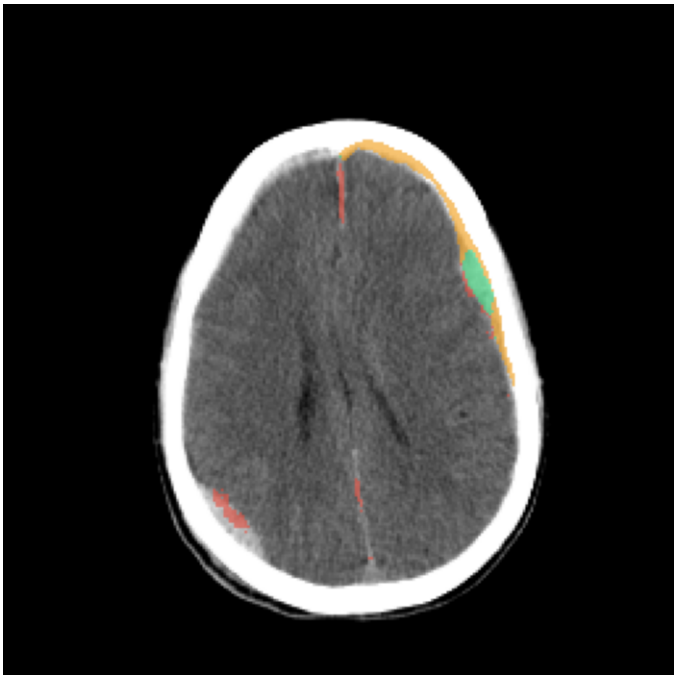

Patient: BHSD_0039
Dice: 0.1701 | IoU: 0.0930
Prec: 0.1271 | Rec: 0.2572 | Spec: 0.9979
TP: 1251 | FP: 8592 | FN: 3612 | TN: 4180849
GT Vol: 4863 | Pred Vol: 9843
Over-seg: +176.7% | Under-seg: -74.3%

Diagnosis:
Severe over-segmentation; spurious false-positive clusters present.

- True Positive (TP)
- False Positive (FP)
- False Negative (FN)
- Ground Truth

Coronal Image



Coronal Ground Truth



Coronal Eval Composite



Sagittal Image



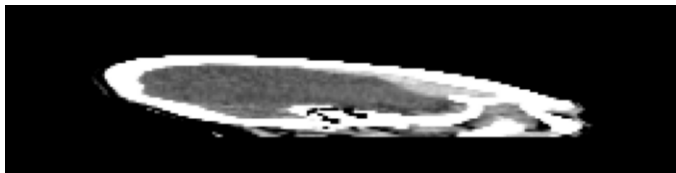

Sagittal Ground Truth



Sagittal Eval Composite

