Axial Image



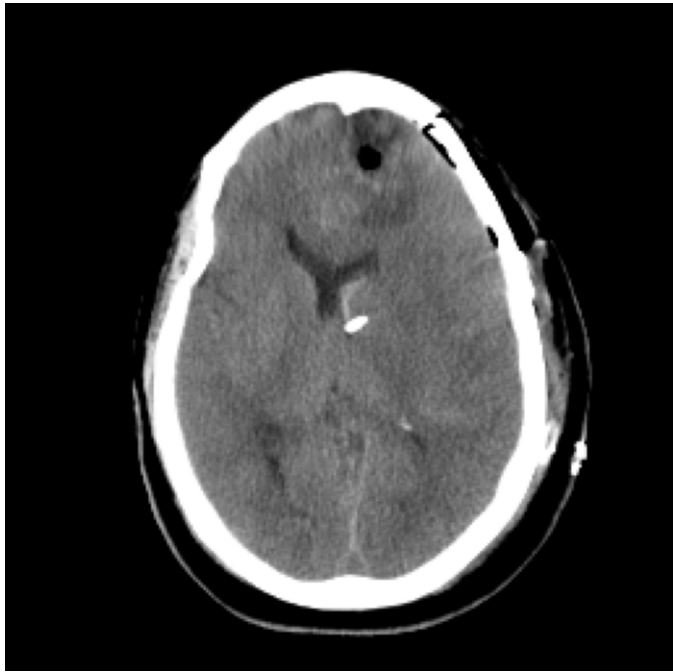

Axial Ground Truth



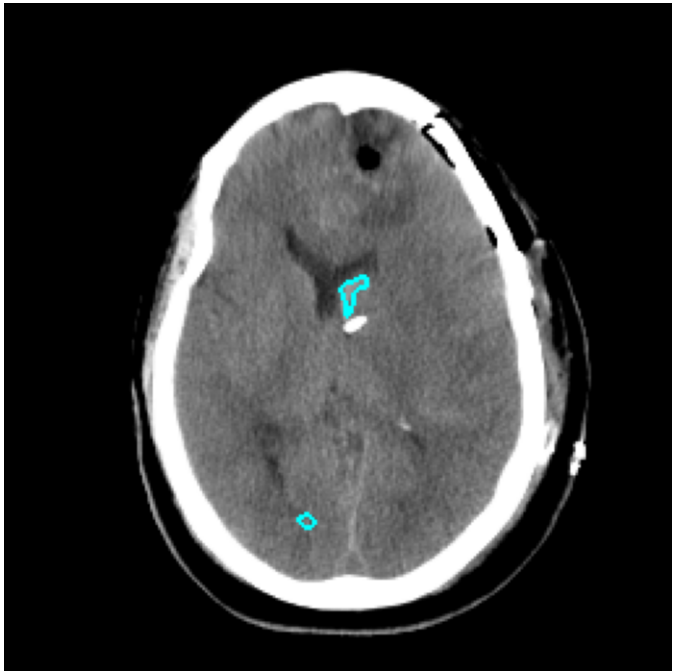

Axial Eval Composite

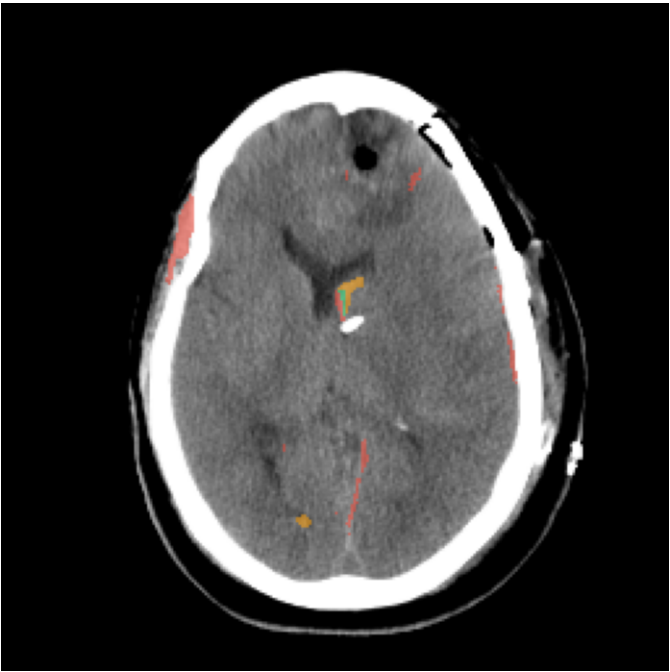

Patient: BHSD_0040
Dice: 0.0081 | IoU: 0.0041
Prec: 0.0044 | Rec: 0.0596 | Spec: 0.9984
TP: 30 | FP: 6833 | FN: 473 | TN: 4186968
GT Vol: 503 | Pred Vol: 6863
Over-seg: +1358.4% | Under-seg: -94.0%

Diagnosis:
Model struggled to segment small lesion structure.

- True Positive (TP)
- False Positive (FP)
- False Negative (FN)
- Ground Truth

Coronal Image



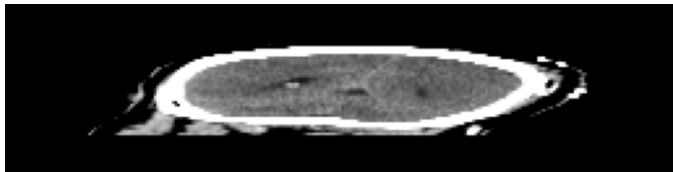

Coronal Ground Truth



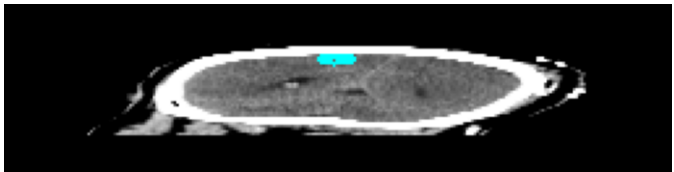

Coronal Eval Composite



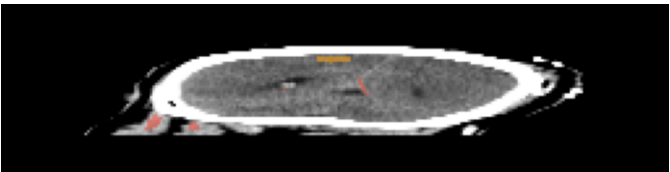

Sagittal Image



Sagittal Ground Truth



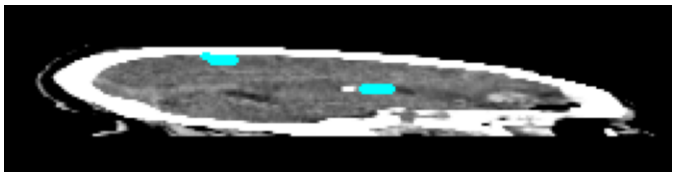

Sagittal Eval Composite

