Axial Image



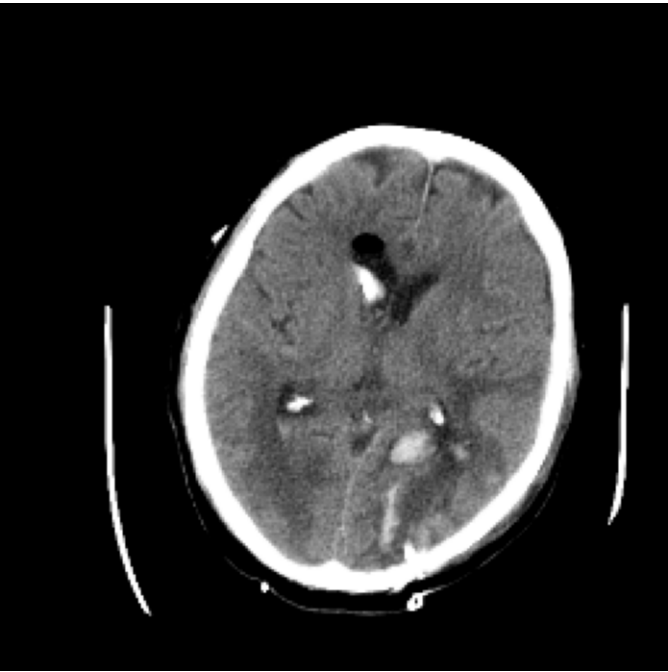

Axial Ground Truth



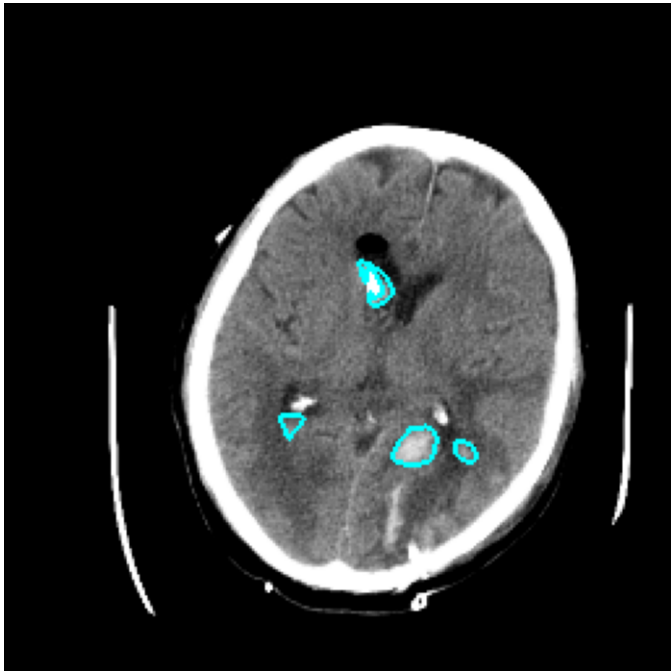

Axial Eval Composite

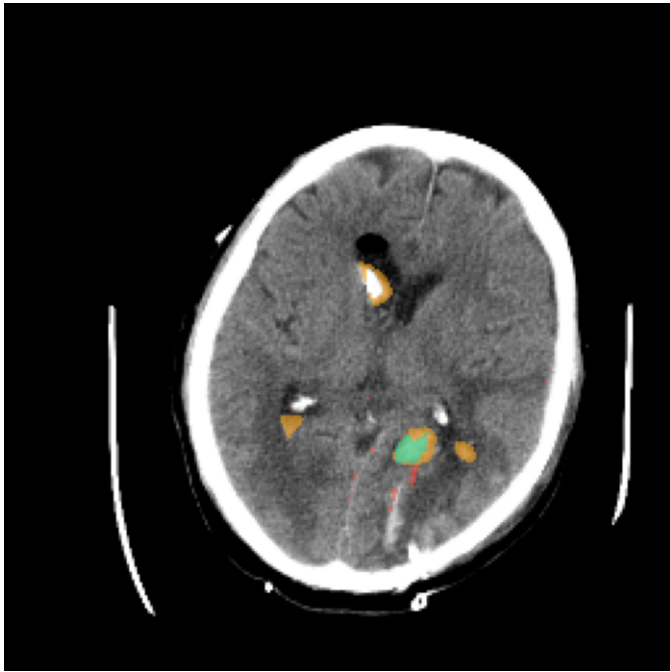

Patient: BHSD_0043
Dice: 0.1488 | IoU: 0.0804
Prec: 0.1027 | Rec: 0.2706 | Spec: 0.9997
TP: 151 | FP: 1320 | FN: 407 | TN: 4192426
GT Vol: 558 | Pred Vol: 1471
Over-seg: +236.6% | Under-seg: -72.9%

Diagnosis:
Model struggled to segment small lesion structure.

- True Positive (TP)
- False Positive (FP)
- False Negative (FN)
- Ground Truth

Coronal Image



Coronal Ground Truth



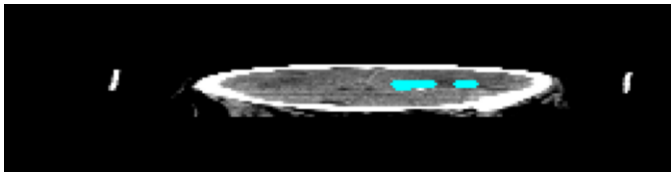

Coronal Eval Composite



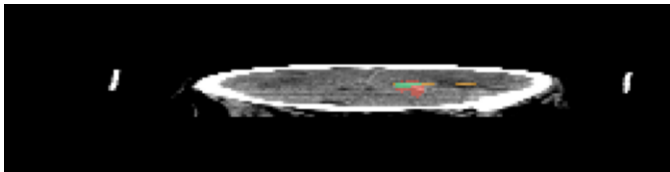

Sagittal Image



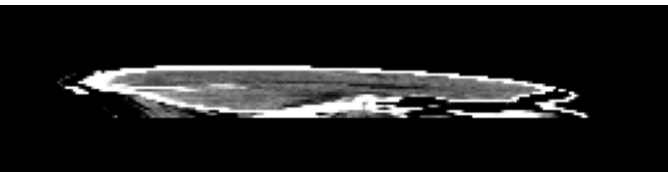

Sagittal Ground Truth



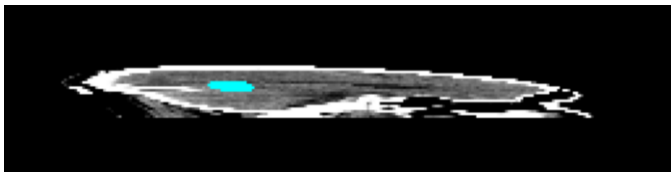

Sagittal Eval Composite

