Axial Image



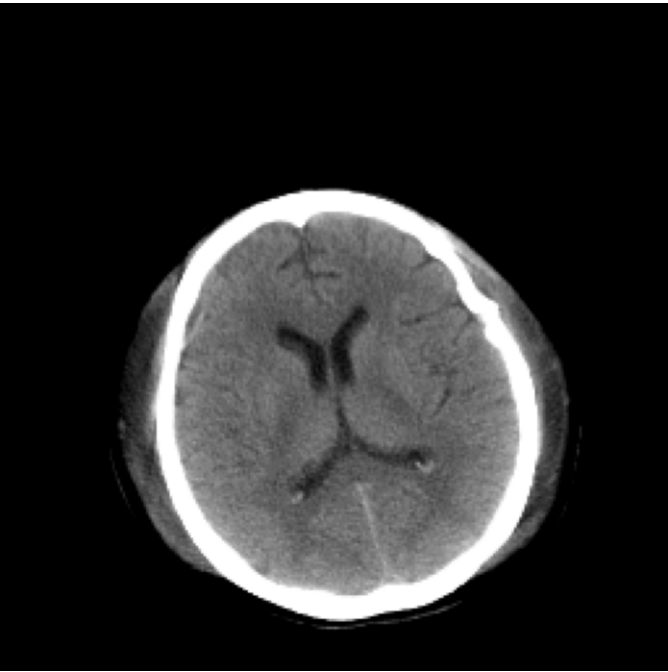

Axial Ground Truth



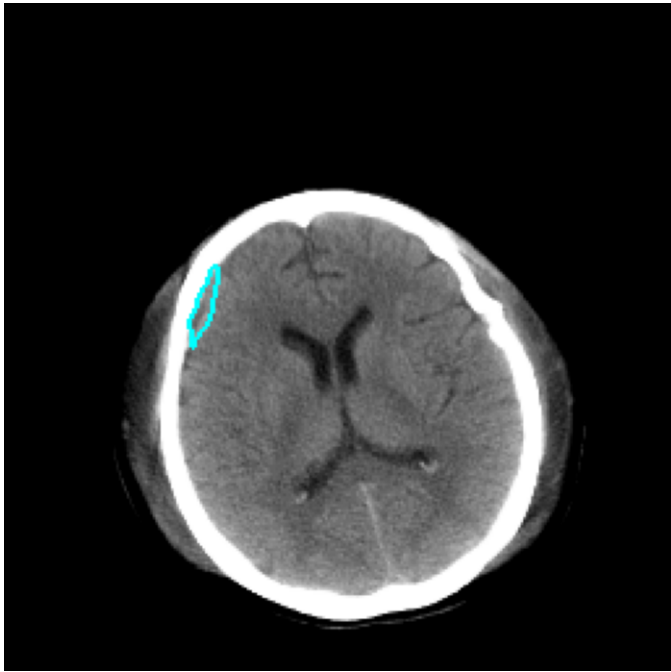

Axial Eval Composite

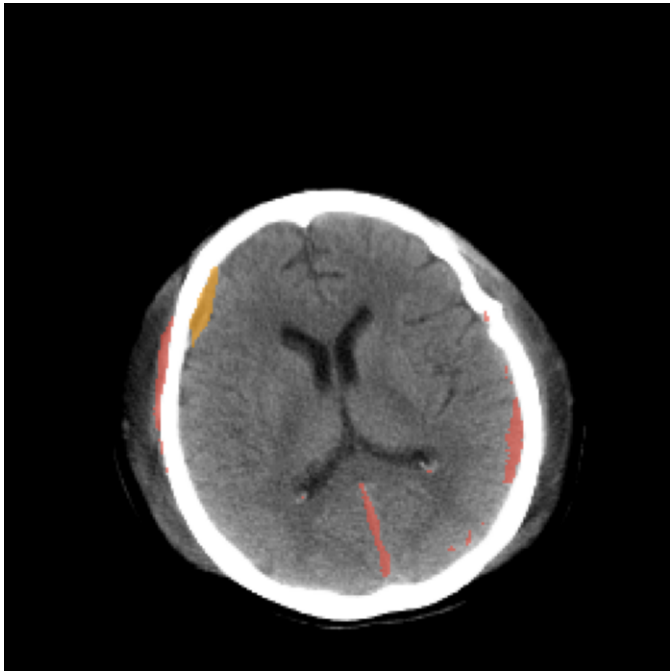

Patient: BHSD_0046
Dice: 0.0000 | IoU: 0.0000
Prec: 0.0000 | Rec: 0.0000 | Spec: 0.9987
TP: 0 | FP: 5294 | FN: 706 | TN: 4188304
GT Vol: 706 | Pred Vol: 5294
Over-seg: +749.9% | Under-seg: -100.0%

Diagnosis:
Model struggled to segment small lesion structure.

- True Positive (TP)
- False Positive (FP)
- False Negative (FN)
- Ground Truth

Coronal Image



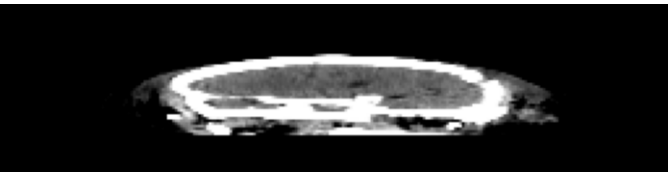

Coronal Ground Truth



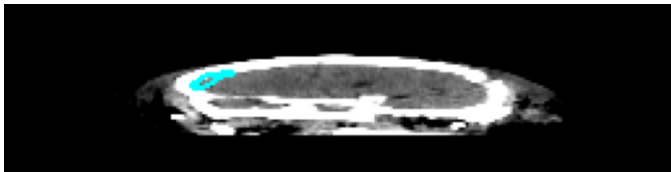

Coronal Eval Composite



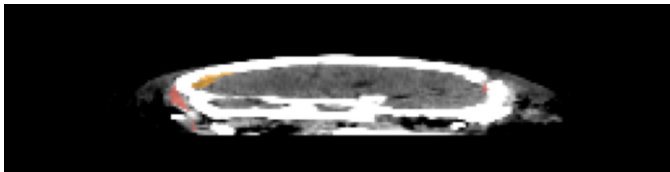

Sagittal Image



Sagittal Ground Truth



Sagittal Eval Composite

