Axial Image



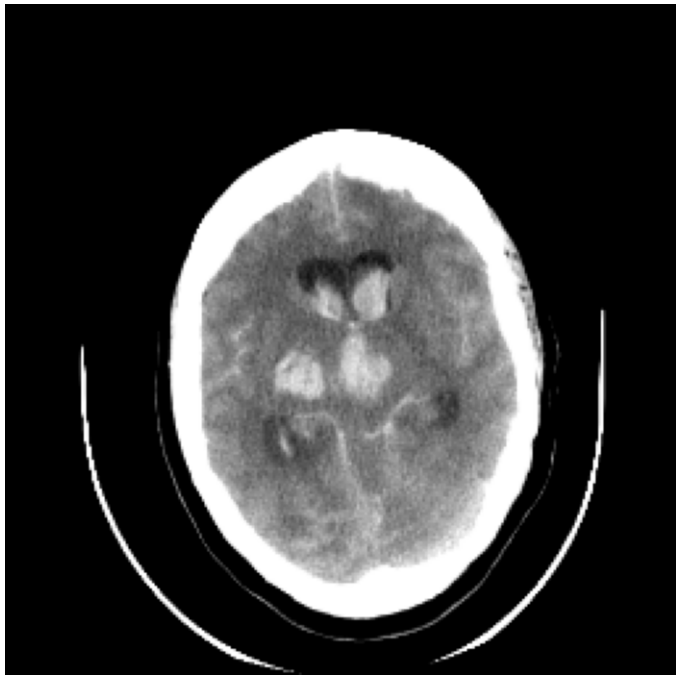

Axial Ground Truth



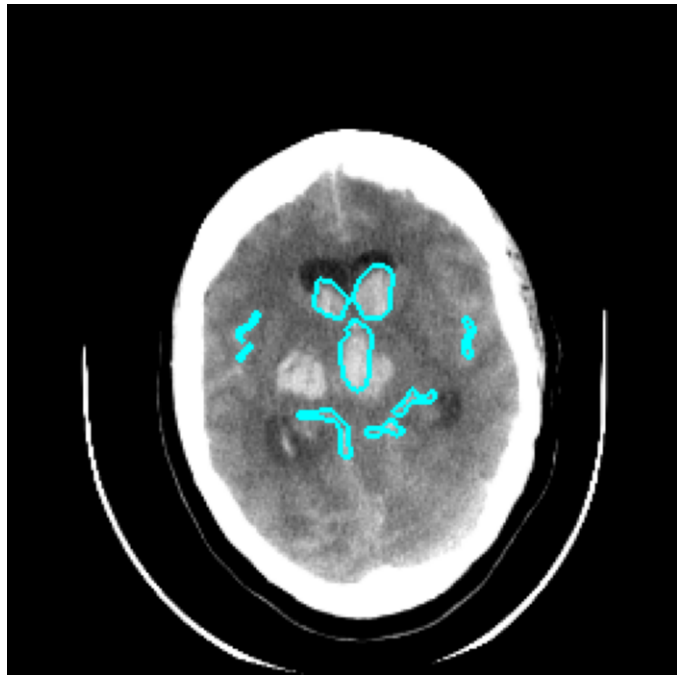

Axial Eval Composite



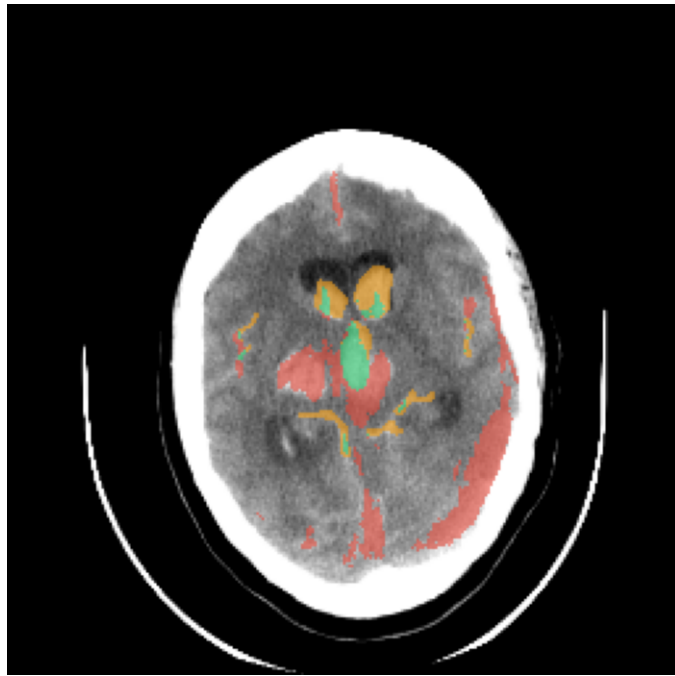

Patient: BHSD_0048
Dice: 0.1131 | IoU: 0.0599
Prec: 0.0671 | Rec: 0.3603 | Spec: 0.9951
TP: 1476 | FP: 20536 | FN: 2621 | TN: 4169671
GT Vol: 4097 | Pred Vol: 22012
Over-seg: +501.2% | Under-seg: -64.0%

Diagnosis:
Severe over-segmentation; spurious false-positive clusters present.

True Positive (TP)
False Positive (FP)
False Negative (FN)
Ground Truth

Coronal Image



Coronal Ground Truth



Coronal Eval Composite



Sagittal Image



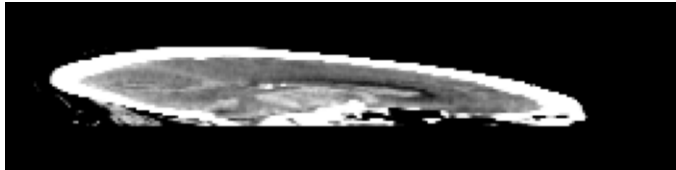

Sagittal Ground Truth



Sagittal Eval Composite

