Axial Image



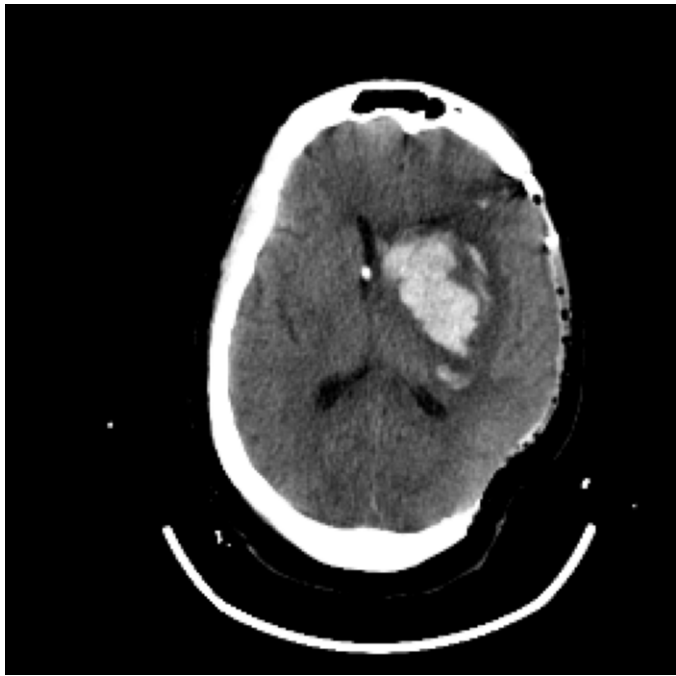

Axial Ground Truth



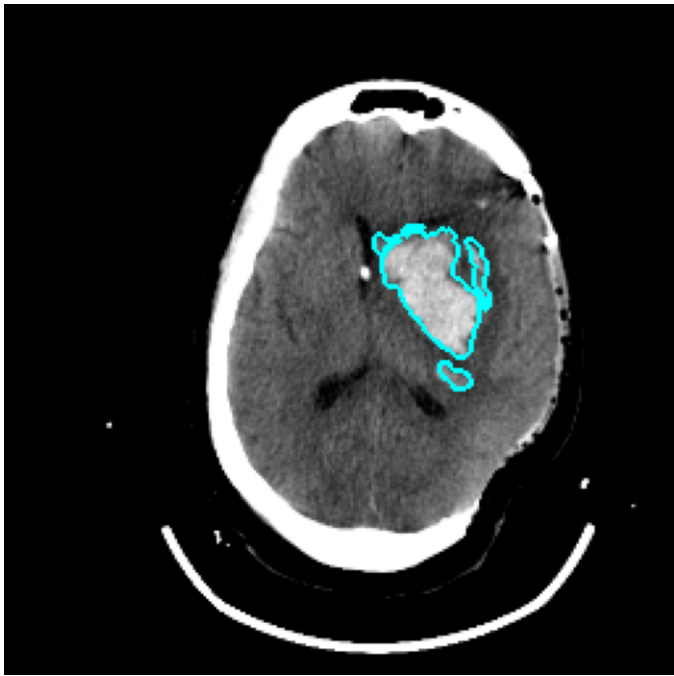

Axial Eval Composite



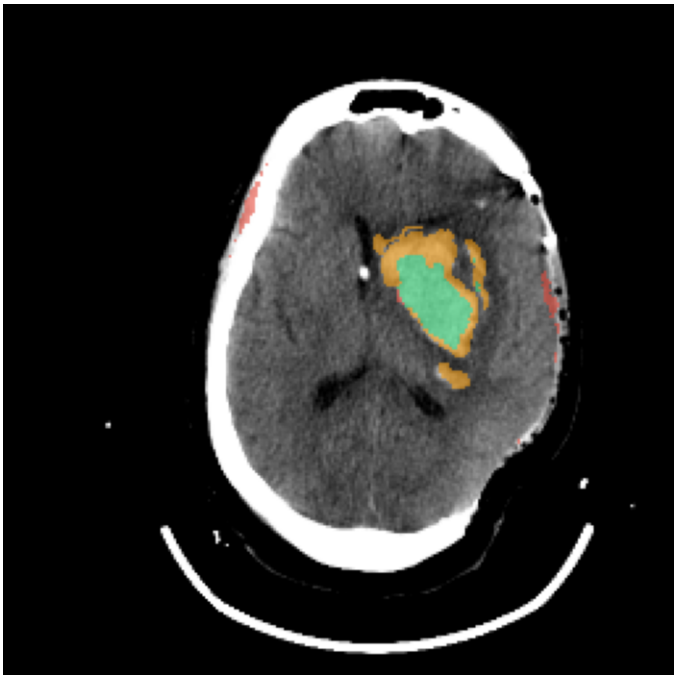

Patient: BHSD_0054
Dice: 0.2660 | IoU: 0.1534
Prec: 0.1930 | Rec: 0.4279 | Spec: 0.9971
TP: 2885 | FP: 12066 | FN: 3857 | TN: 4175496
GT Vol: 6742 | Pred Vol: 14951
Over-seg: +179.0% | Under-seg: -57.2%

Diagnosis:
Severe over-segmentation; spurious false-positive clusters present.

- True Positive (TP)
- False Positive (FP)
- False Negative (FN)
- Ground Truth

Coronal Image



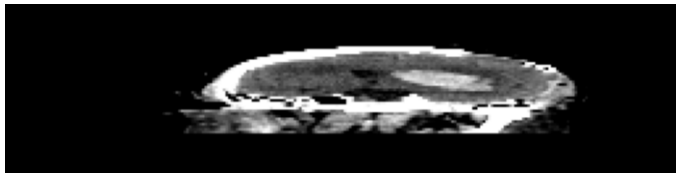

Coronal Ground Truth



Coronal Eval Composite



Sagittal Image



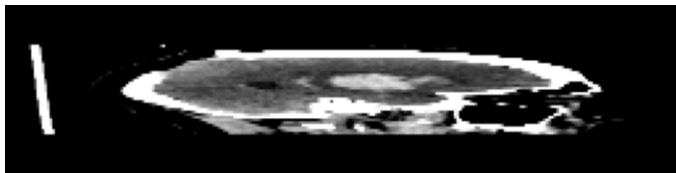

Sagittal Ground Truth



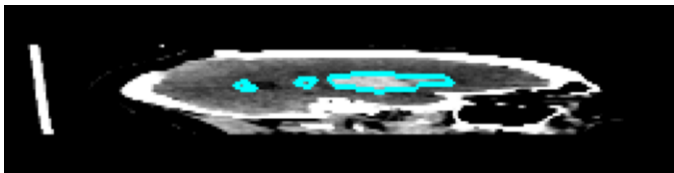

Sagittal Eval Composite

