Axial Image



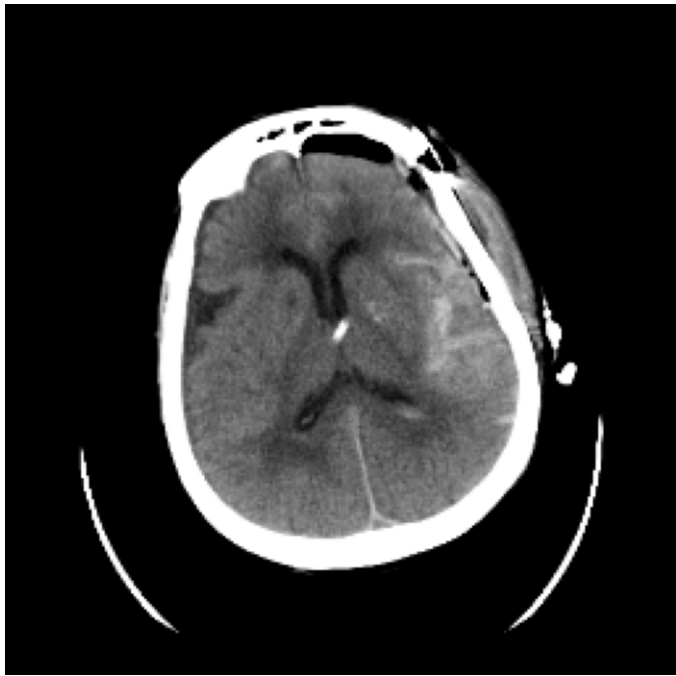

Axial Ground Truth



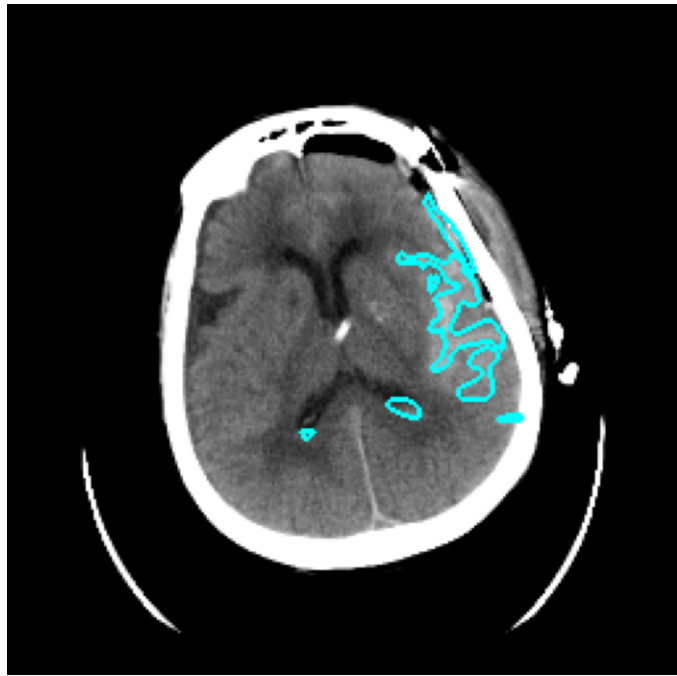

Axial Eval Composite

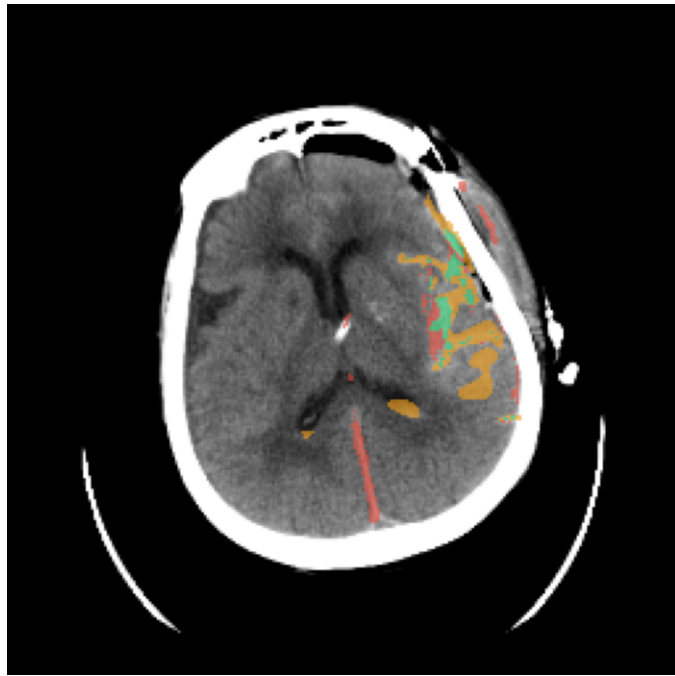

Patient: BHSD_0060
Dice: 0.2256 | IoU: 0.1272
Prec: 0.2244 | Rec: 0.2269 | Spec: 0.9990
TP: 1192 | FP: 4121 | FN: 4061 | TN: 4184930
GT Vol: 5253 | Pred Vol: 5313
Over-seg: +78.5% | Under-seg: -77.3%

Diagnosis:
Severe over-segmentation; spurious false-positive clusters present.

True Positive (TP)
False Positive (FP)
False Negative (FN)
Ground Truth

Coronal Image



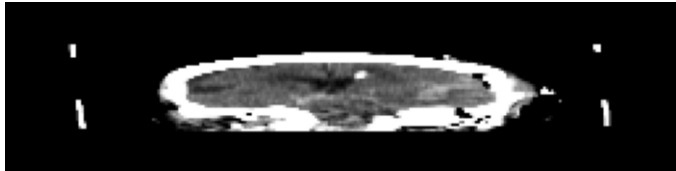

Coronal Ground Truth



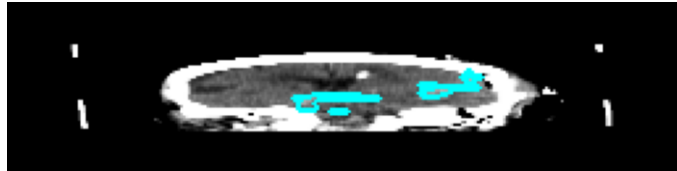

Coronal Eval Composite



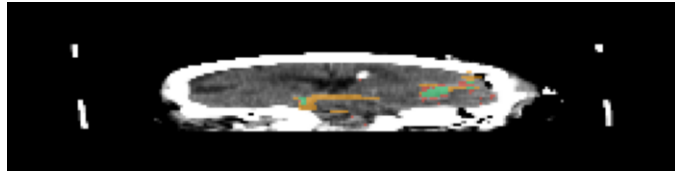

Sagittal Image



Sagittal Ground Truth



Sagittal Eval Composite

