

Axial Image



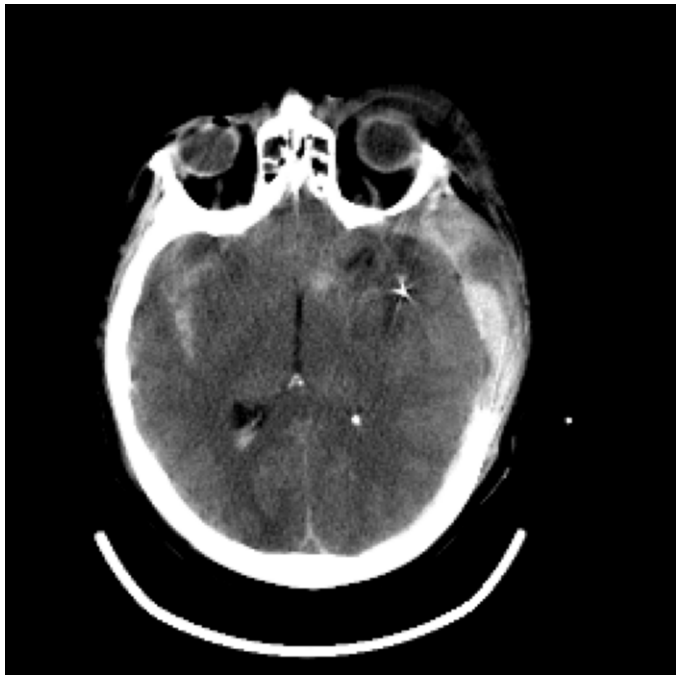

Axial Ground Truth



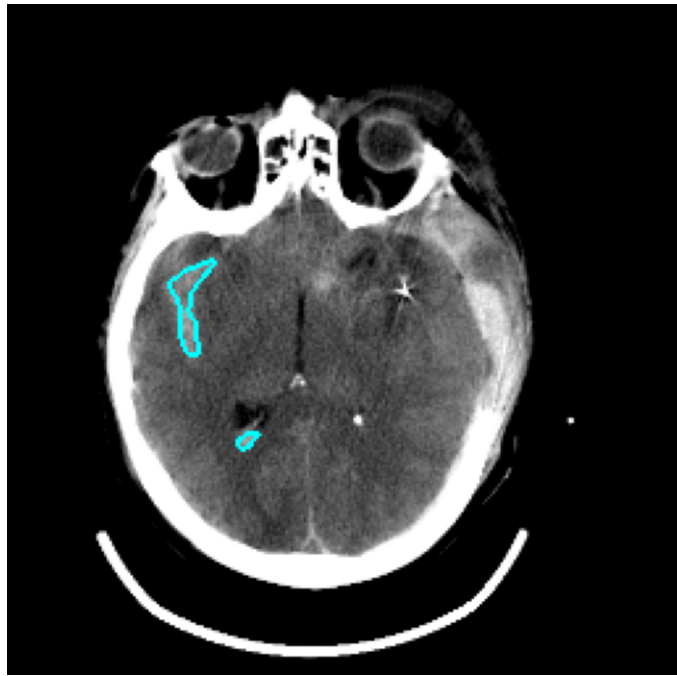

Axial Eval Composite

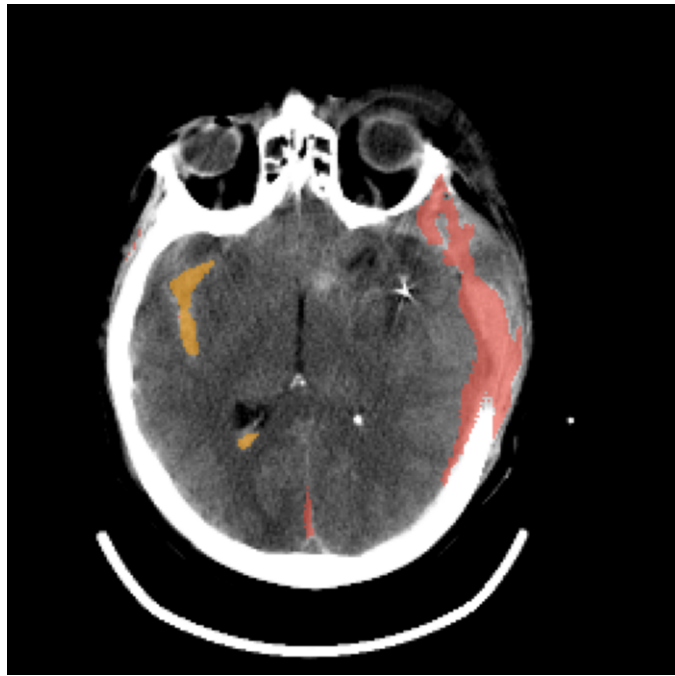

Patient: BHSD_0063
Dice: 0.0055 | IoU: 0.0028
Prec: 0.0030 | Rec: 0.0381 | Spec: 0.9961
TP: 49 | FP: 16526 | FN: 1237 | TN: 4176492
GT Vol: 1286 | Pred Vol: 16575
Over-seg: +1285.1% | Under-seg: -96.2%

Diagnosis:
Severe over-segmentation; spurious false-positive clusters present.

True Positive (TP)
False Positive (FP)
False Negative (FN)
Ground Truth

Coronal Image



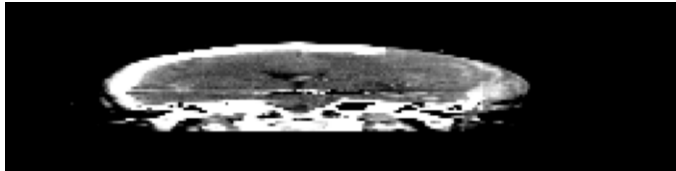

Coronal Ground Truth



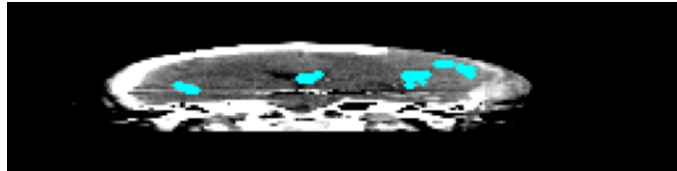

Coronal Eval Composite



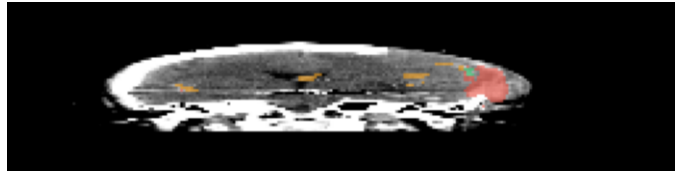

Sagittal Image



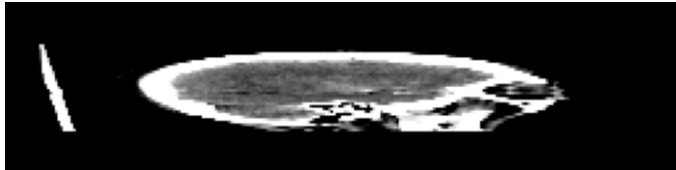

Sagittal Ground Truth



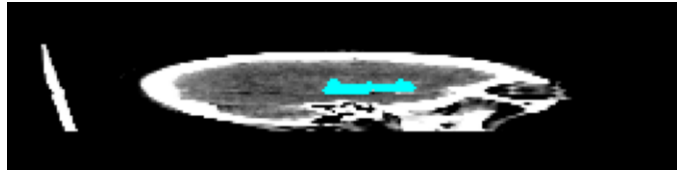

Sagittal Eval Composite

