Axial Image



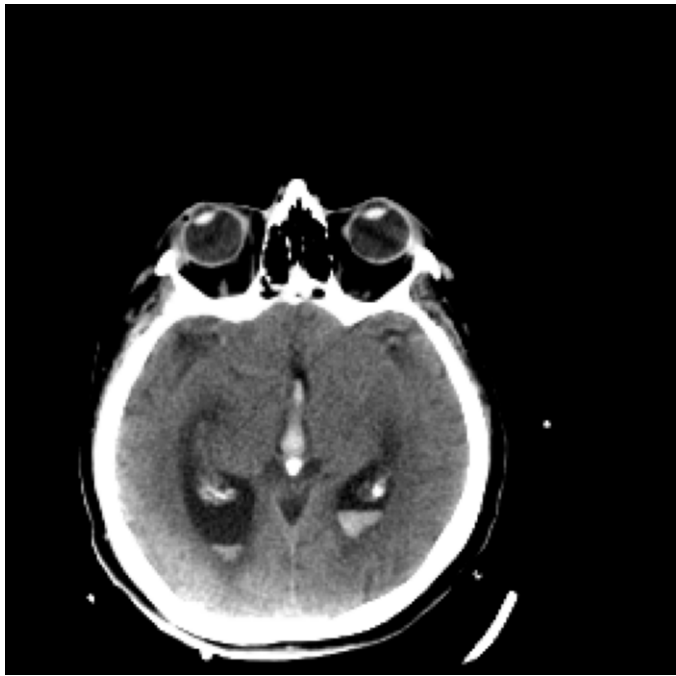

Axial Ground Truth



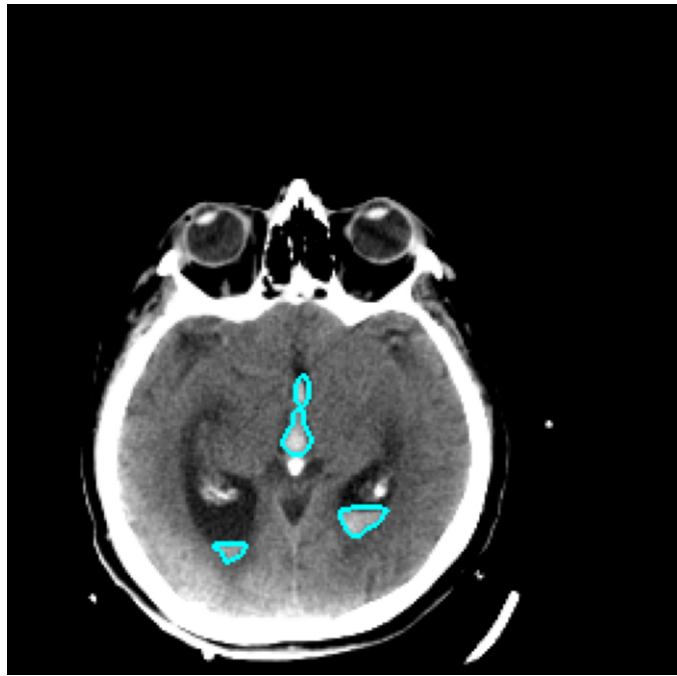

Axial Eval Composite

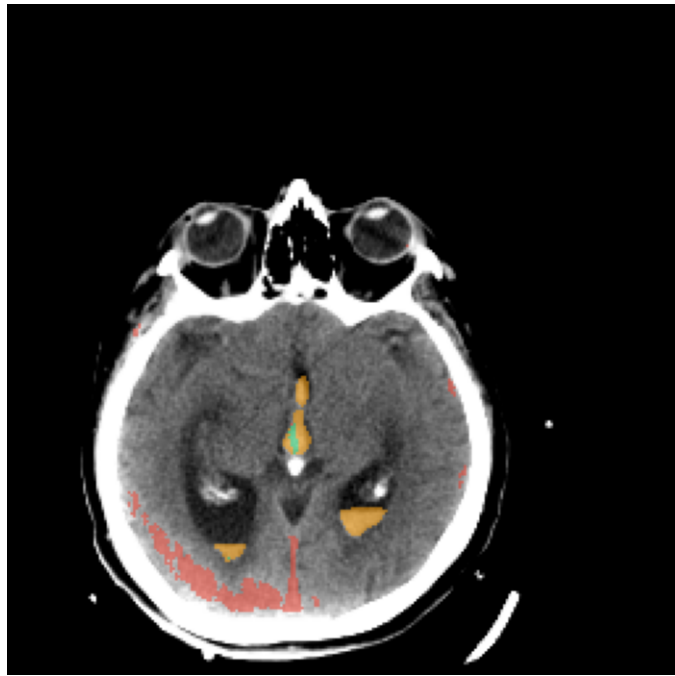

Patient: BHSD_0067
Dice: 0.0559 | IoU: 0.0287
Prec: 0.0339 | Rec: 0.1596 | Spec: 0.9980
TP: 293 | FP: 8361 | FN: 1543 | TN: 4184107
GT Vol: 1836 | Pred Vol: 8654
Over-seg: +455.4% | Under-seg: -84.0%

Diagnosis:
Severe over-segmentation; spurious false-positive clusters present.

True Positive (TP)
False Positive (FP)
False Negative (FN)
Ground Truth

Coronal Image



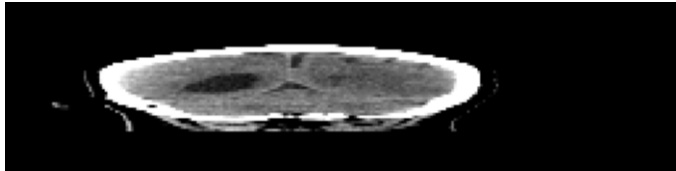

Coronal Ground Truth



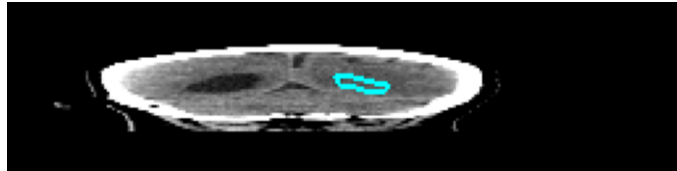

Coronal Eval Composite



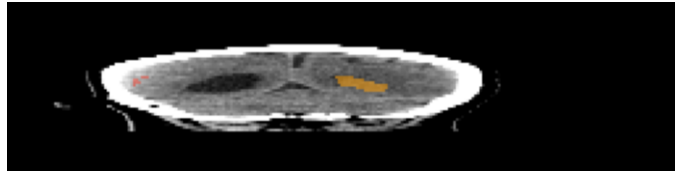

Sagittal Image



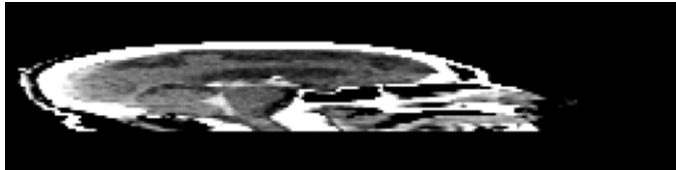

Sagittal Ground Truth



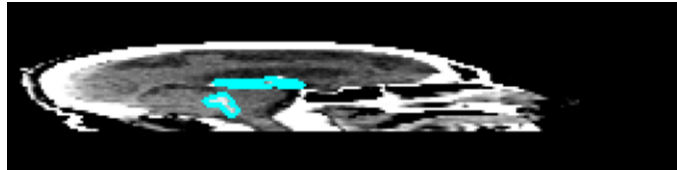

Sagittal Eval Composite

