Axial Image



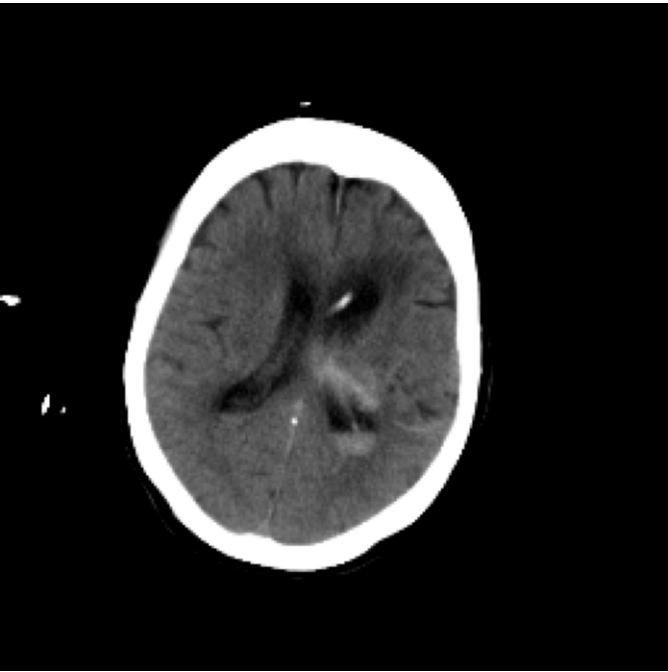

Axial Ground Truth



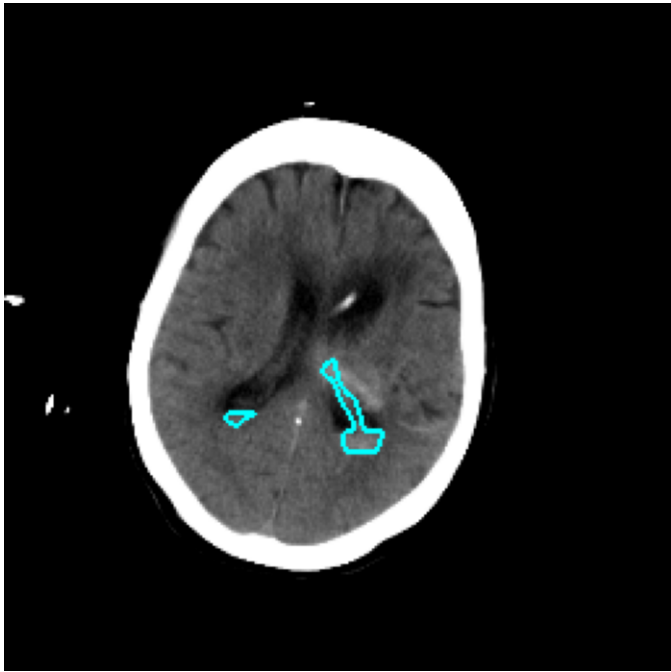

Axial Eval Composite

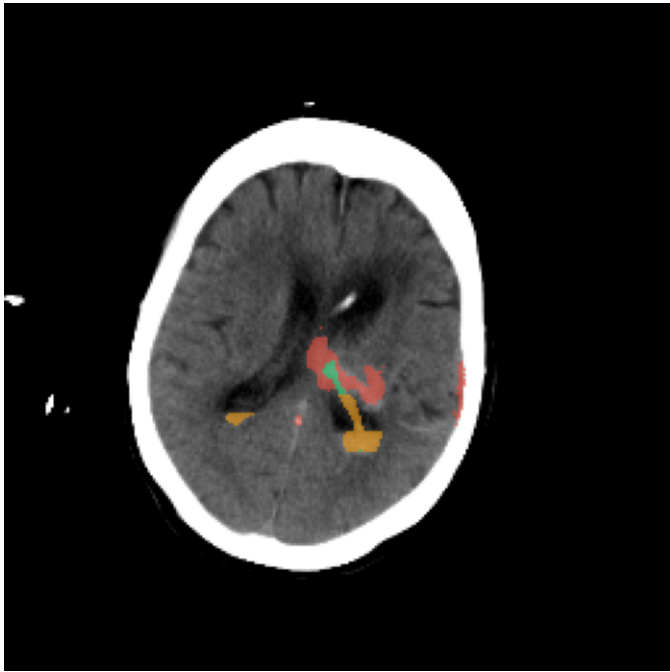

Patient: BHSD_0072
Dice: 0.0221 | $\overline{\text{IoU}}$: 0.0112
Prec: 0.0131 | Rec: 0.0710 | Spec: 0.9988
TP: 64 | FP: 4825 | FN: 838 | TN: 4188577
GT Vol: 902 | Pred Vol: 4889
Over-seg: +534.9% | Under-seg: -92.9%

Diagnosis:
Model struggled to segment small lesion structure.

- True Positive (TP)
- False Positive (FP)
- False Negative (FN)
- Ground Truth

Coronal Image



Coronal Ground Truth



Coronal Eval Composite



Sagittal Image



Sagittal Ground Truth



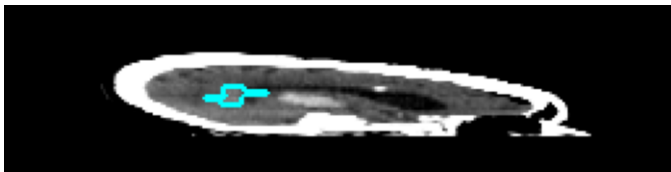

Sagittal Eval Composite

