Axial Image



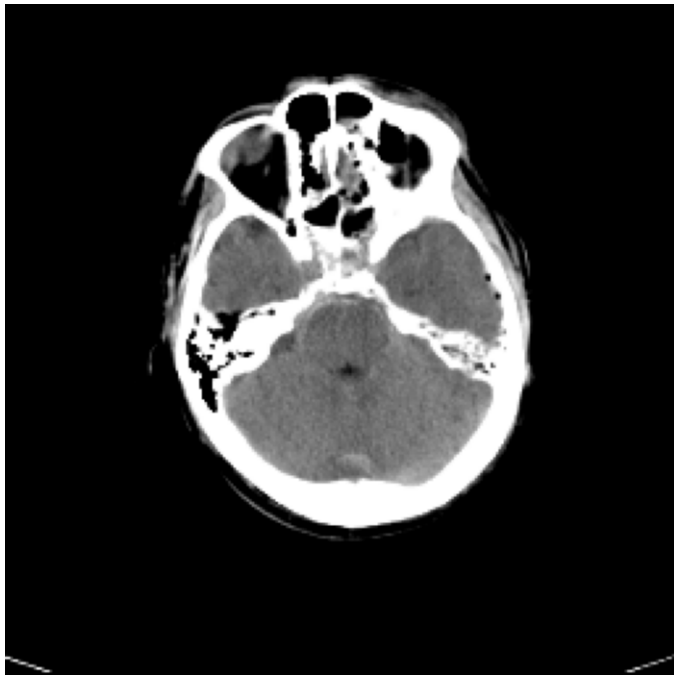

Axial Ground Truth



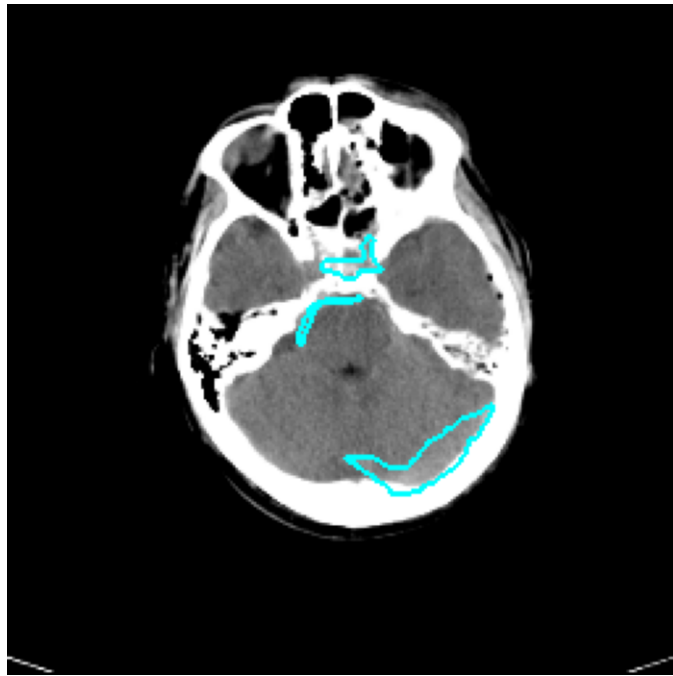

Axial Eval Composite



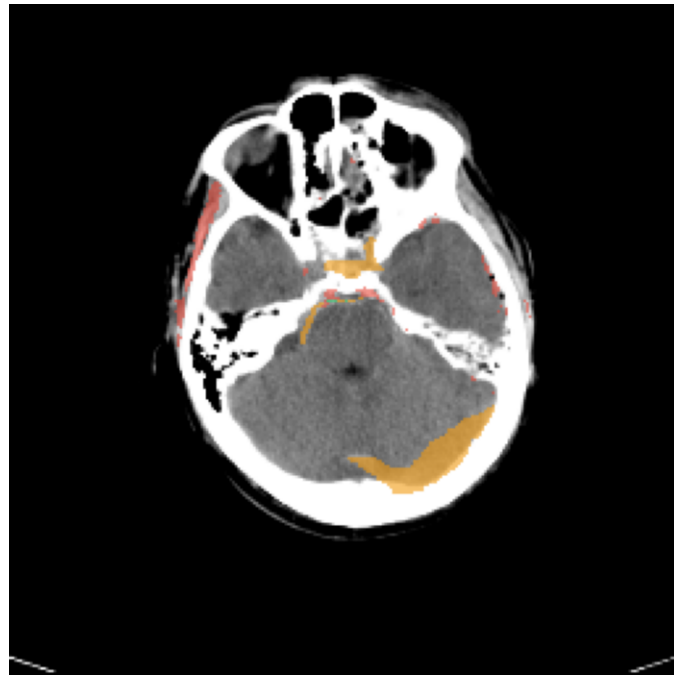

Patient: BHSD_0083
Dice: 0.0271 | IoU: 0.0137
Prec: 0.0253 | Rec: 0.0292 | Spec: 0.9990
TP: 112 | FP: 4316 | FN: 3730 | TN: 4186146
GT Vol: 3842 | Pred Vol: 4428
Over-seg: +112.3% | Under-seg: -97.1%

Diagnosis:
Severe over-segmentation; spurious false-positive clusters present.

True Positive (TP)
False Positive (FP)
False Negative (FN)
Ground Truth

Coronal Image



Coronal Ground Truth



Coronal Eval Composite



Sagittal Image



Sagittal Ground Truth



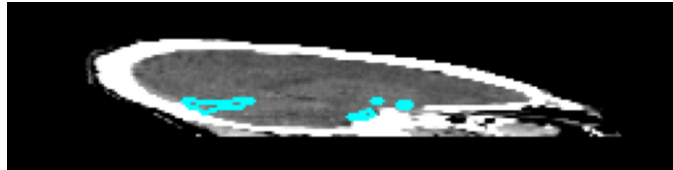

Sagittal Eval Composite

