Axial Image



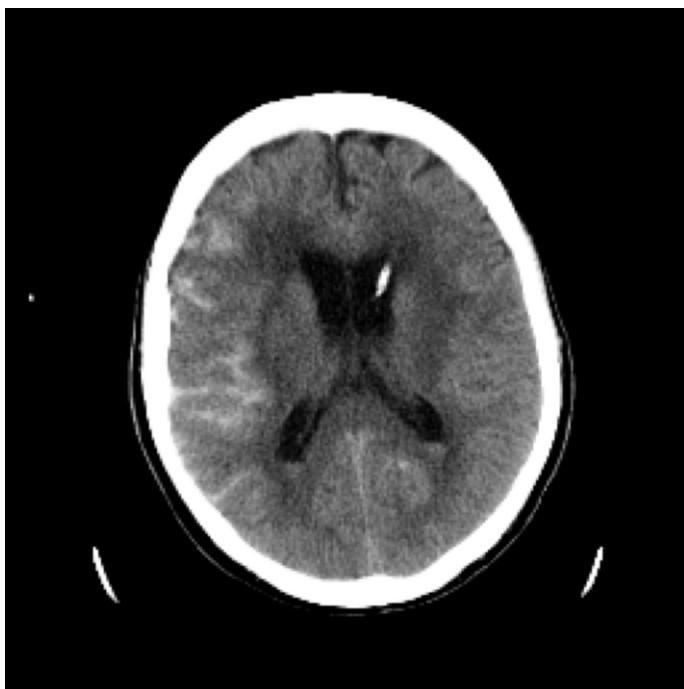

Axial Ground Truth



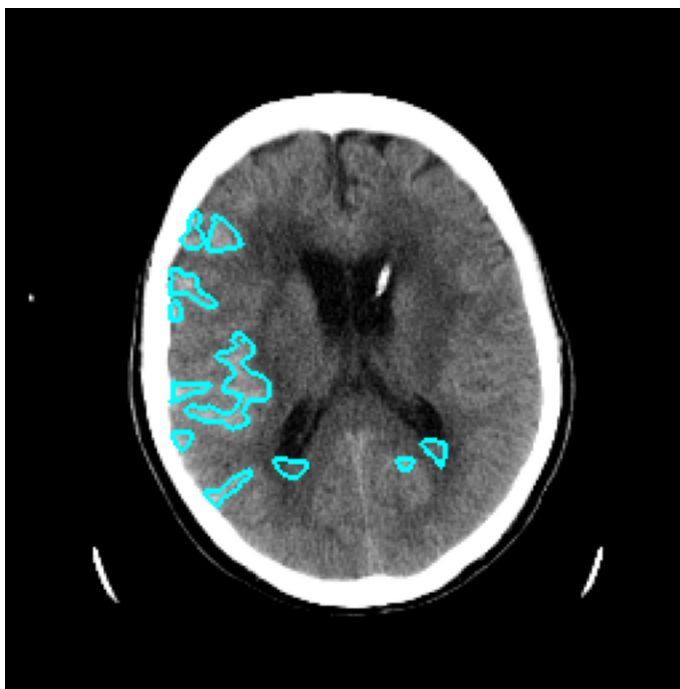

Axial Eval Composite

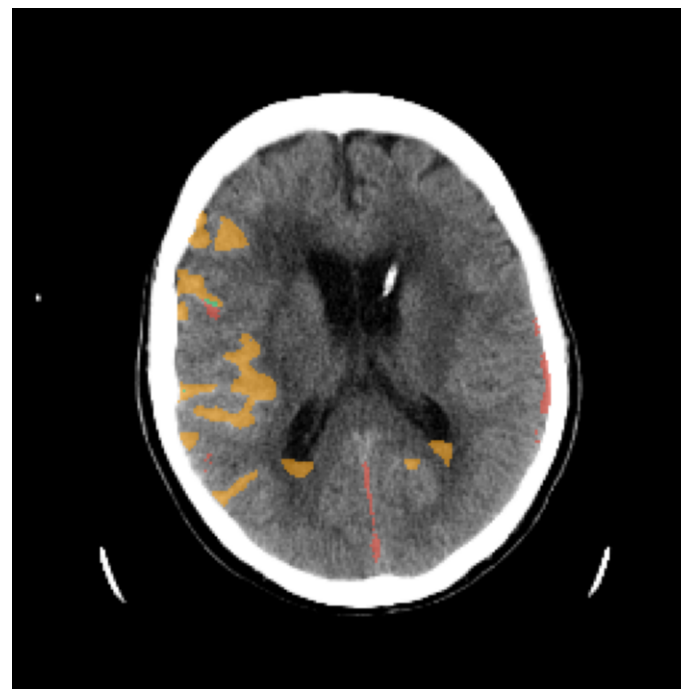

Patient: BHSD_0084
 Dice: 0.0738 | IoU: 0.0383
 Prec: 0.2089 | Rec: 0.0448 | Spec: 0.9995
 TP: 505 | FP: 1912 | FN: 10768 | TN: 4181119
 GT Vol: 11273 | Pred Vol: 2417
 Over-seg: +17.0% | Under-seg: -95.5%

Diagnosis:
 Severe under-segmentation; missed significant hemorrhage portions.

True Positive (TP)
 False Positive (FP)
 False Negative (FN)
 Ground Truth

Coronal Image



Coronal Ground Truth



Coronal Eval Composite



Sagittal Image



Sagittal Ground Truth



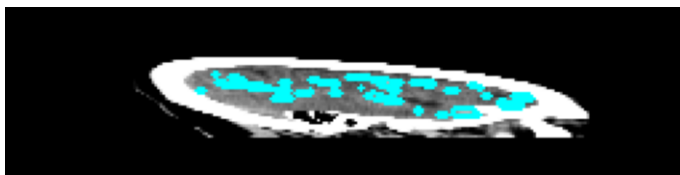

Sagittal Eval Composite

