Axial Image



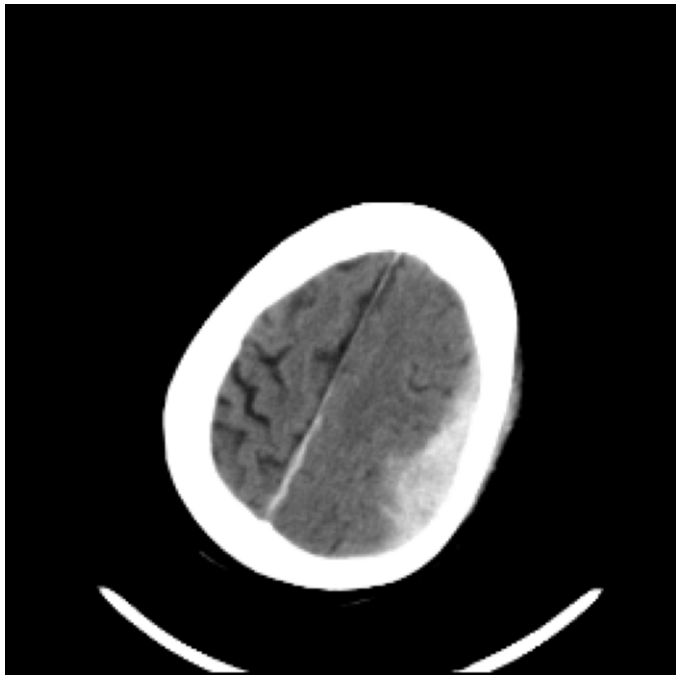

Axial Ground Truth



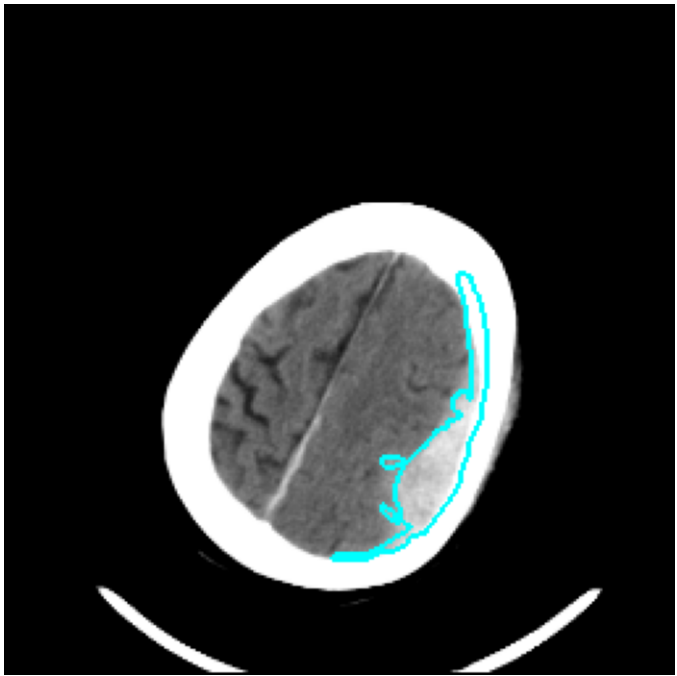

Axial Eval Composite



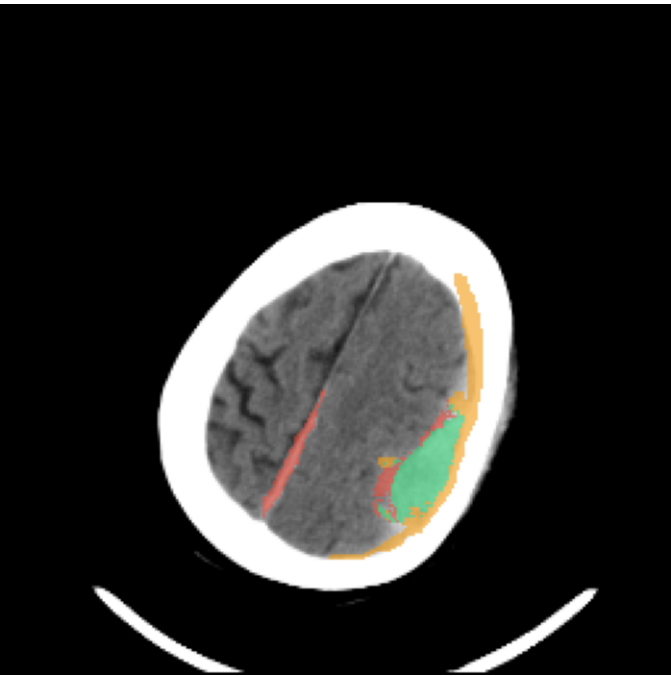

Patient: BHSD_0085
Dice: 0.4241 | IoU: 0.2691
Prec: 0.3862 | Rec: 0.4702 | Spec: 0.9978
TP: 5868 | FP: 9328 | FN: 6611 | TN: 4172497
GT Vol: 12479 | Pred Vol: 15196
Over-seg: +74.7% | Under-seg: -53.0%

Diagnosis:
Severe over-segmentation; spurious false-positive clusters present.

- True Positive (TP)
- False Positive (FP)
- False Negative (FN)
- Ground Truth

Coronal Image



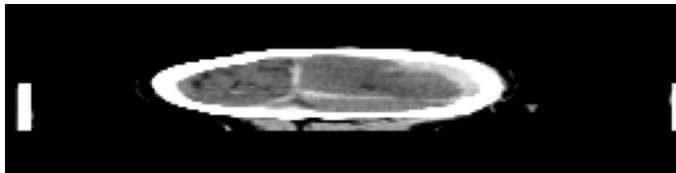

Coronal Ground Truth



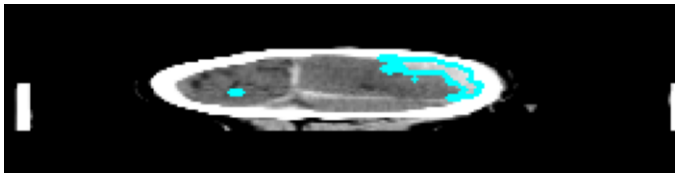

Coronal Eval Composite



Sagittal Image



Sagittal Ground Truth



Sagittal Eval Composite

