Axial Image



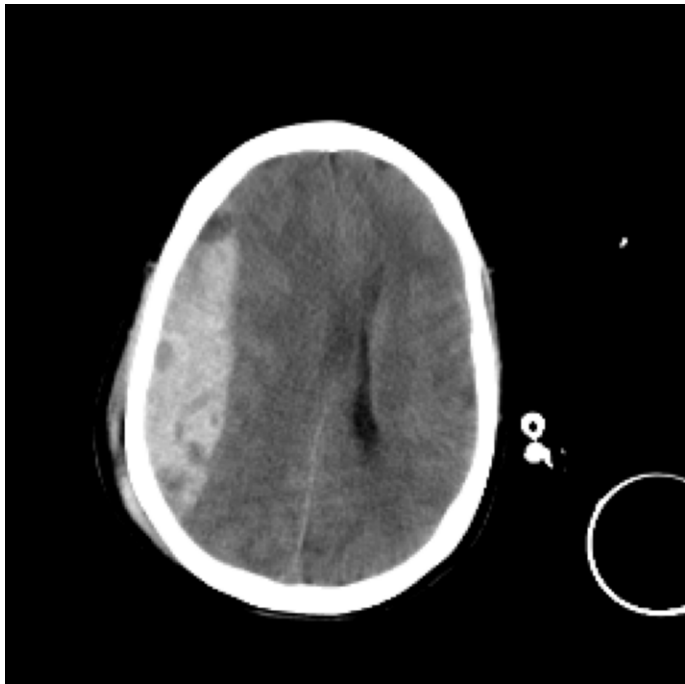

Axial Ground Truth



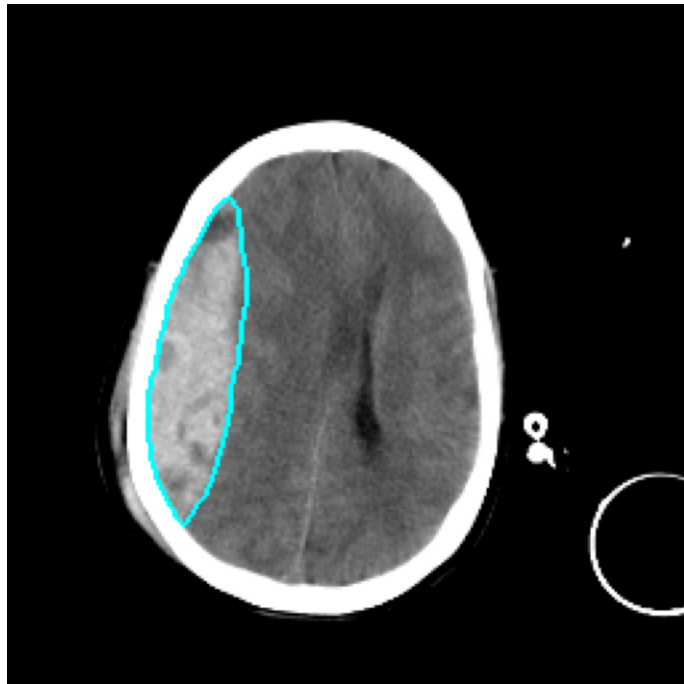

Axial Eval Composite

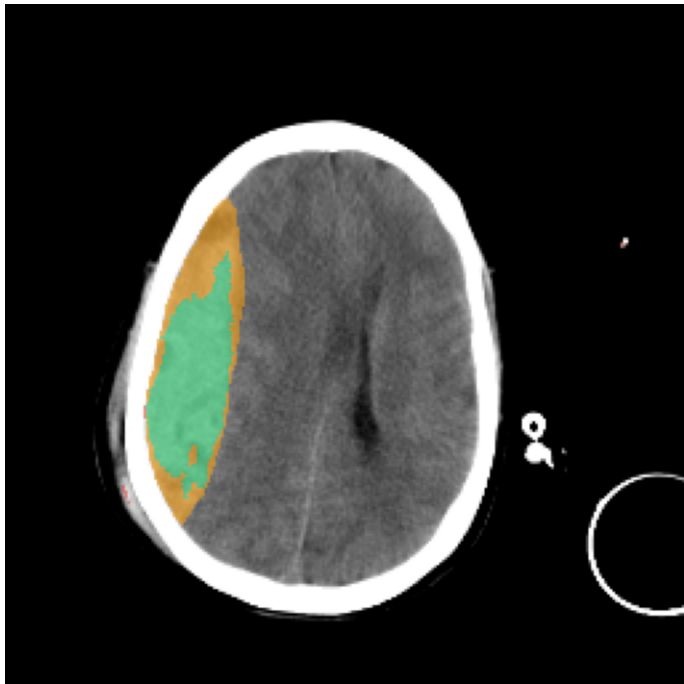

Patient: BHSD\_0086  
Dice: 0.5412 |  $\bar{IoU}$ : 0.3709  
Prec: 0.7570 | Rec: 0.4211 | Spec: 0.9991  
TP: 12087 | FP: 3881 | FN: 16616 | TN: 4161720  
GT Vol: 28703 | Pred Vol: 15968  
Over-seg: +13.5% | Under-seg: -57.9%

Diagnosis:  
Severe under-segmentation; missed significant hemorrhage portions.

True Positive (TP)  
False Positive (FP)  
False Negative (FN)  
Ground Truth

Coronal Image



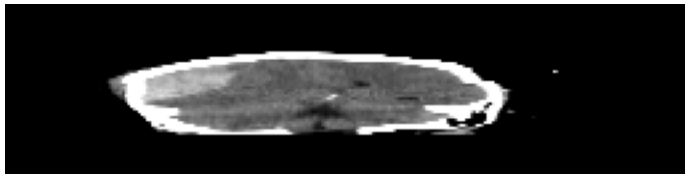

Coronal Ground Truth



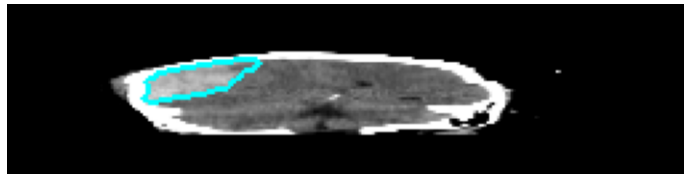

Coronal Eval Composite



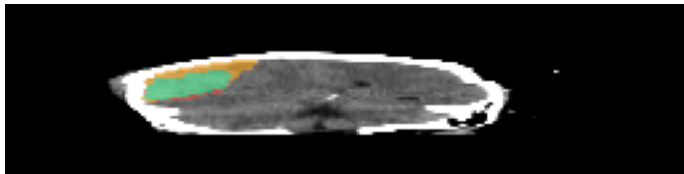

Sagittal Image



Sagittal Ground Truth



Sagittal Eval Composite

