Axial Image



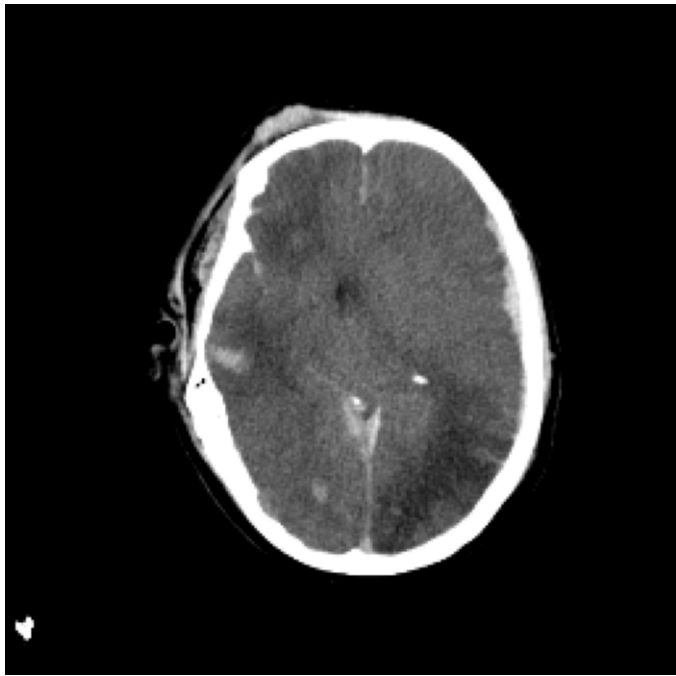

Axial Ground Truth



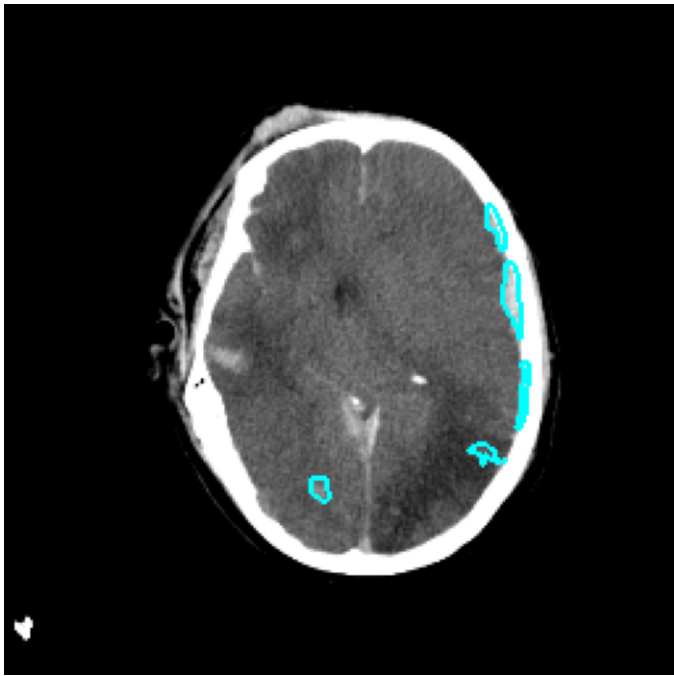

Axial Eval Composite

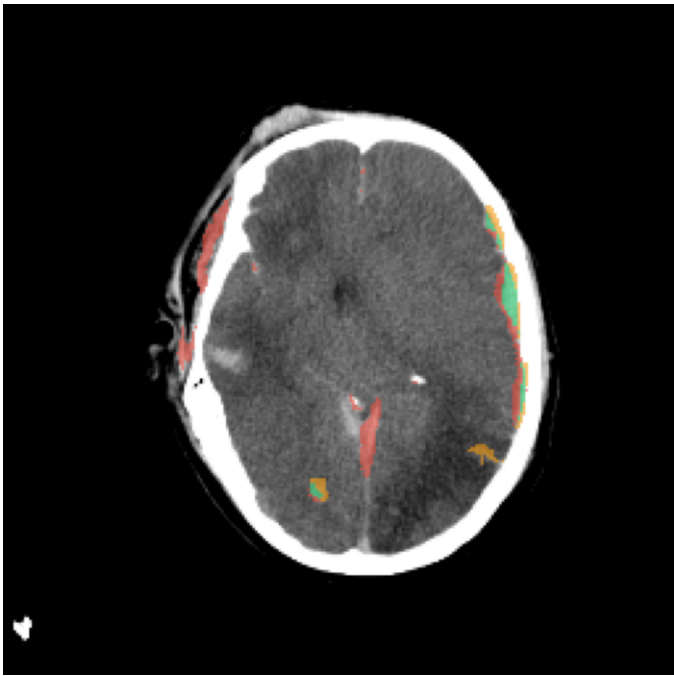

Patient: BHSD_0087
Dice: 0.1516 | IoU: 0.0820
Prec: 0.1070 | Rec: 0.2599 | Spec: 0.9986
TP: 697 | FP: 5818 | FN: 1985 | TN: 4185804
GT Vol: 2682 | Pred Vol: 6515
Over-seg: +216.9% | Under-seg: -74.0%

Diagnosis:
Severe over-segmentation; spurious false-positive clusters present.

- True Positive (TP)
- False Positive (FP)
- False Negative (FN)
- Ground Truth

Coronal Image



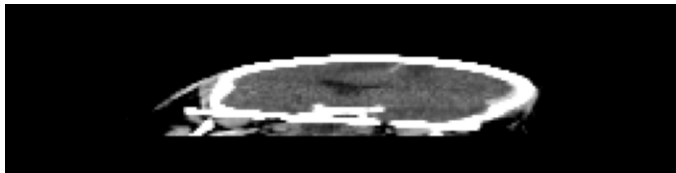

Coronal Ground Truth



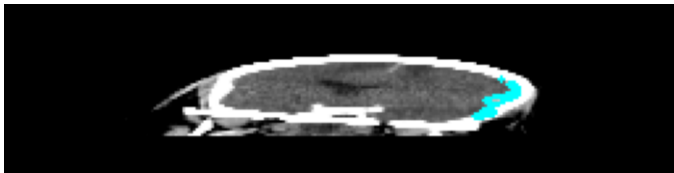

Coronal Eval Composite



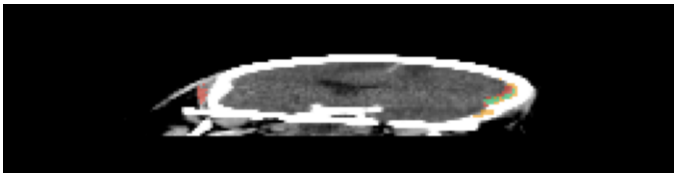

Sagittal Image



Sagittal Ground Truth



Sagittal Eval Composite

