Axial Image



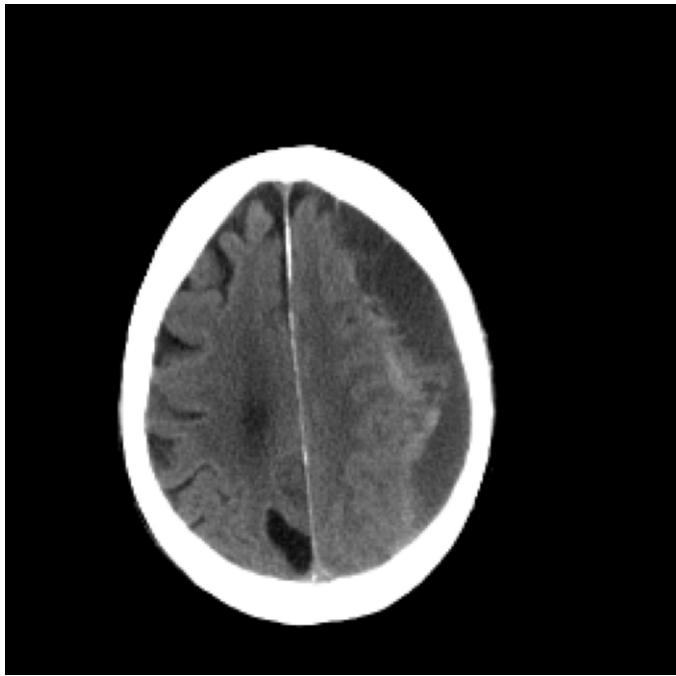

Axial Ground Truth



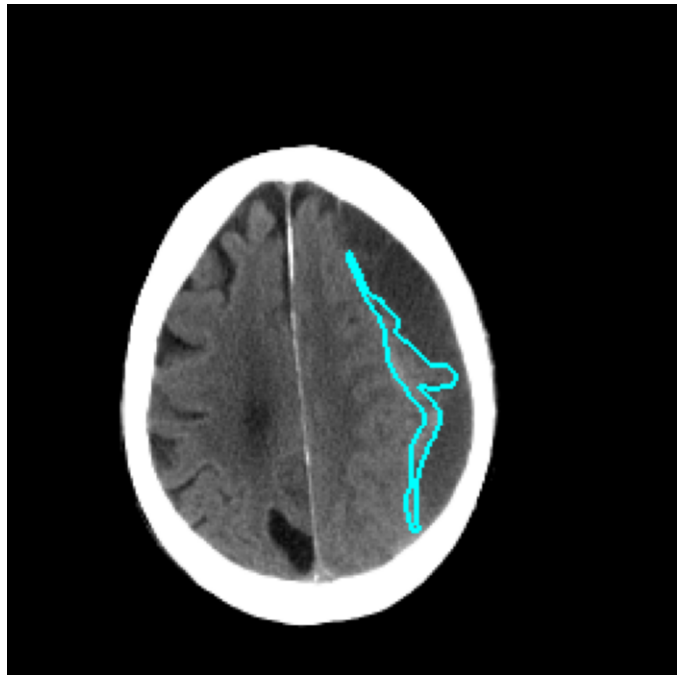

Axial Eval Composite

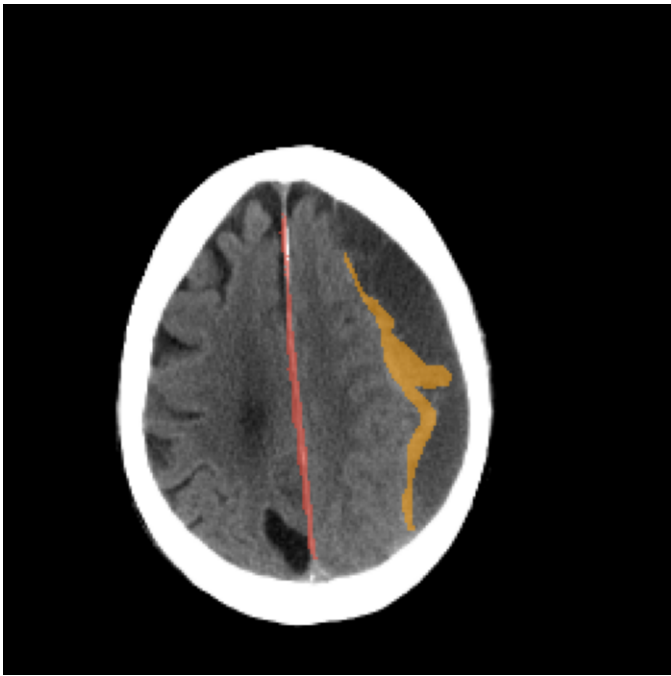

Patient: BHSD_0091
Dice: 0.0335 | IoU: 0.0170
Prec: 0.0288 | Rec: 0.0399 | Spec: 0.9991
TP: 115 | FP: 3879 | FN: 2766 | TN: 4187544
GT Vol: 2881 | Pred Vol: 3994
Over-seg: +134.6% | Under-seg: -96.0%

Diagnosis:
Severe over-segmentation; spurious false-positive clusters present.

True Positive (TP)
False Positive (FP)
False Negative (FN)
Ground Truth

Coronal Image



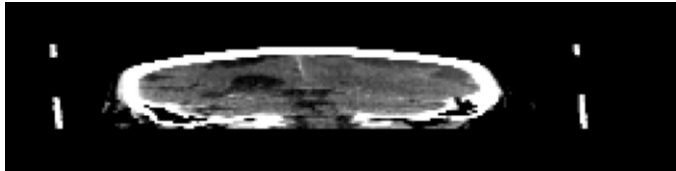

Coronal Ground Truth



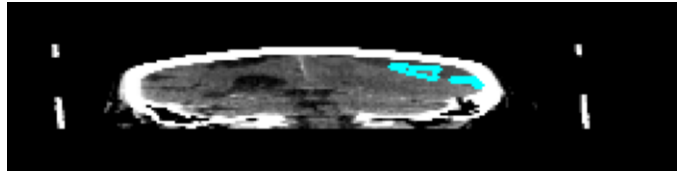

Coronal Eval Composite



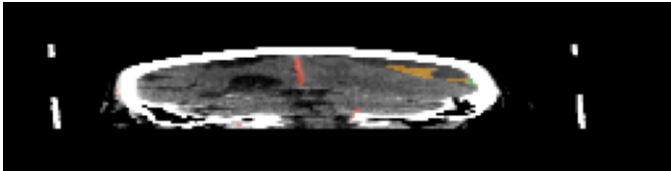

Sagittal Image



Sagittal Ground Truth



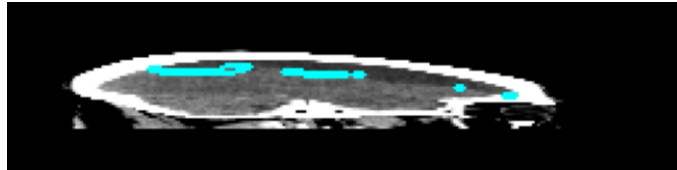

Sagittal Eval Composite

