Axial Image



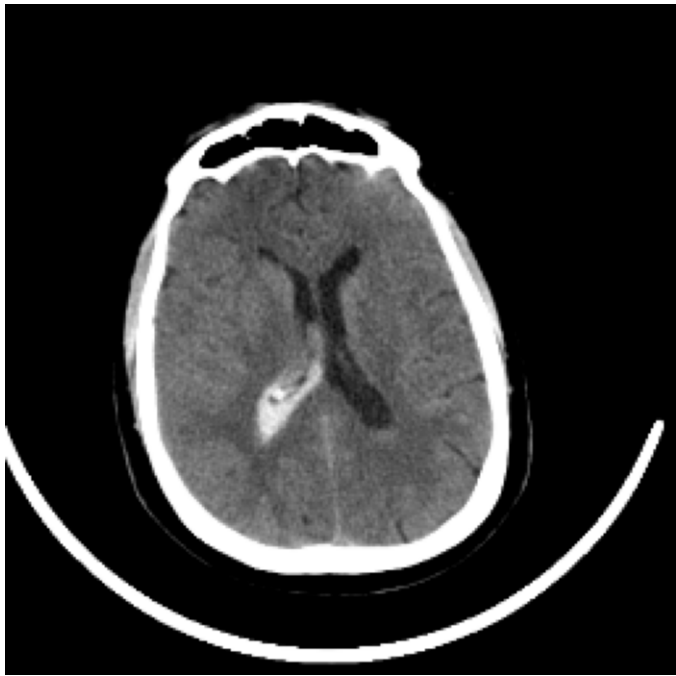

Axial Ground Truth



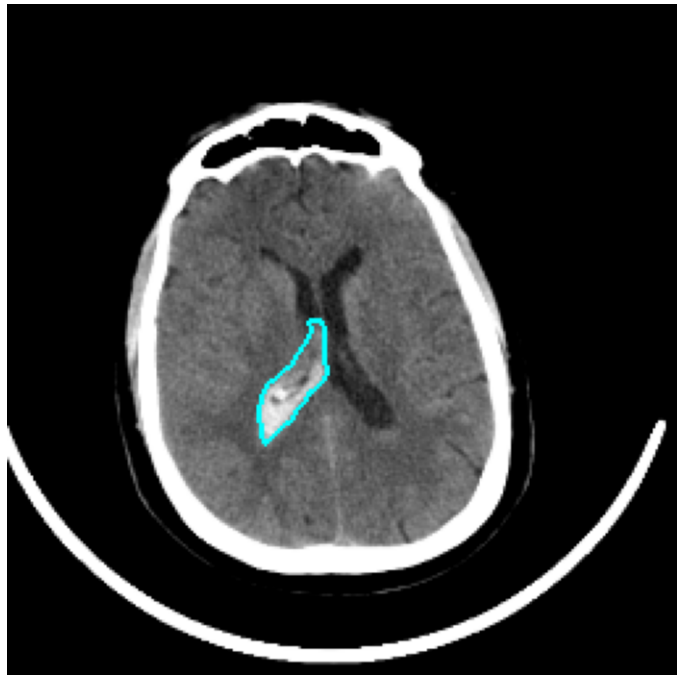

Axial Eval Composite

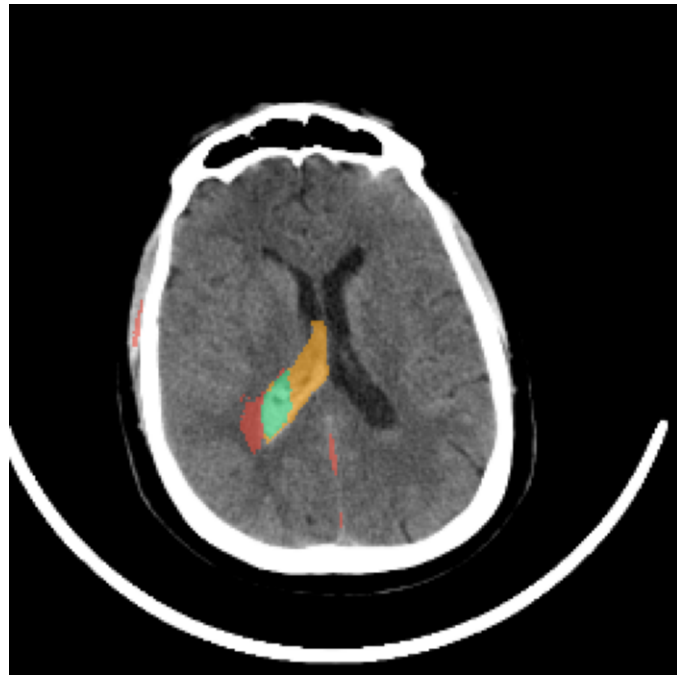

Patient: BHSD_0093
Dice: 0.0443 | IoU: 0.0226
Prec: 0.0242 | Rec: 0.2572 | Spec: 0.9958
TP: 440 | FP: 17727 | FN: 1271 | TN: 4174866
GT Vol: 1711 | Pred Vol: 18167
Over-seg: +1036.1% | Under-seg: -74.3%

Diagnosis:
Severe over-segmentation; spurious false-positive clusters present.

- True Positive (TP)
- False Positive (FP)
- False Negative (FN)
- Ground Truth

Coronal Image



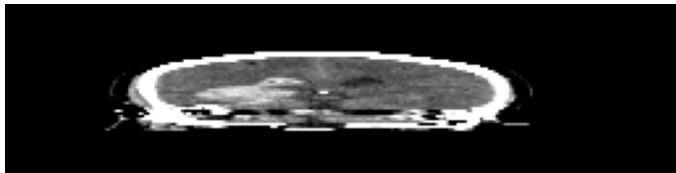

Coronal Ground Truth



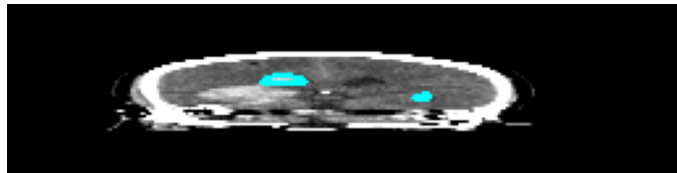

Coronal Eval Composite



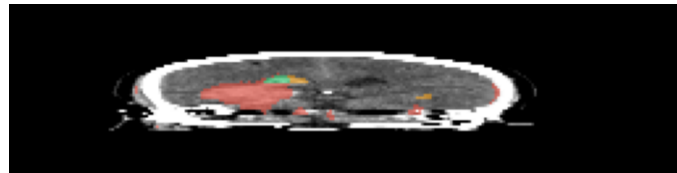

Sagittal Image



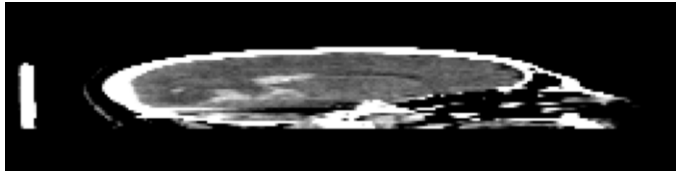

Sagittal Ground Truth



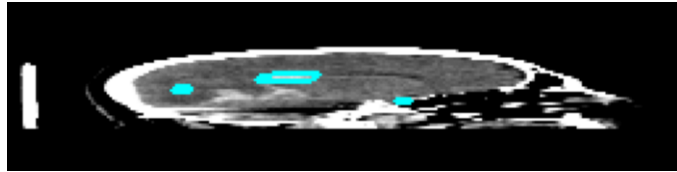

Sagittal Eval Composite

