Axial Image



Axial Ground Truth



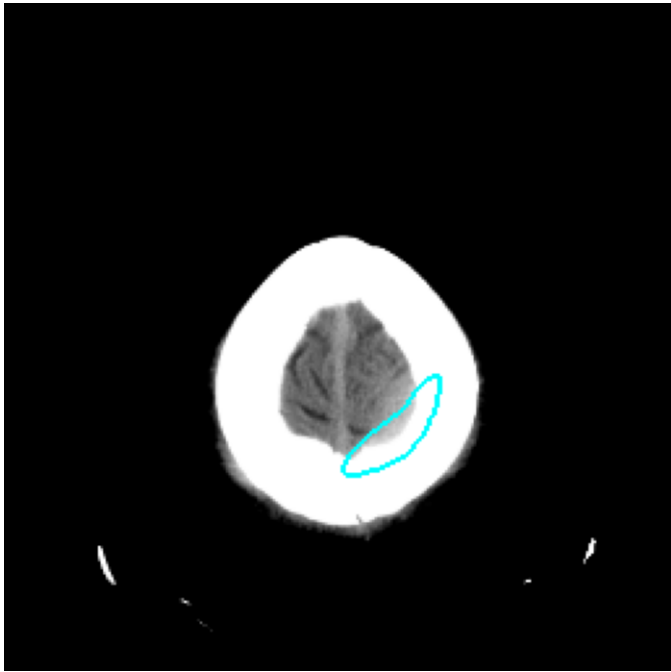

Axial Eval Composite

Patient: BHSD_0094
Dice: 0.0000 | IoU: 0.0000
Prec: 0.0000 | Rec: 0.0000 | Spec: 0.9983
TP: 0 | FP: 7182 | FN: 974 | TN: 4186148
GT Vol: 974 | Pred Vol: 7182
Over-seg: +737.4% | Under-seg: -100.0%

Diagnosis:
Model struggled to segment small lesion structure.

- True Positive (TP)
- False Positive (FP)
- False Negative (FN)
- Ground Truth

Coronal Image



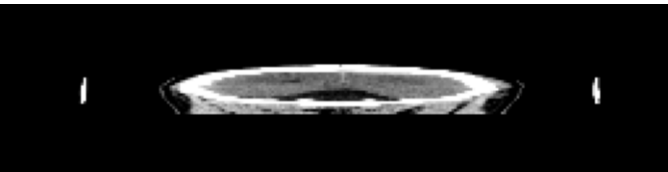

Coronal Ground Truth



Coronal Eval Composite



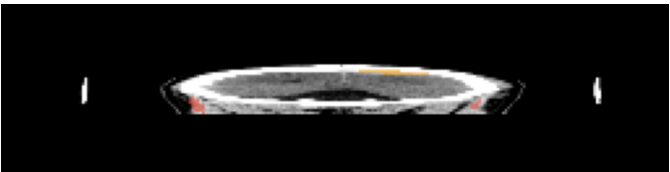

Sagittal Image



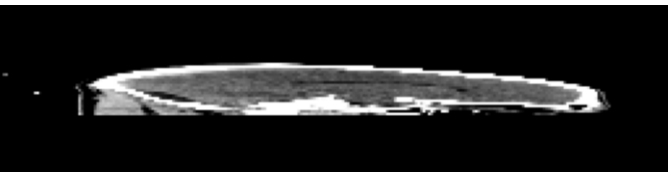

Sagittal Ground Truth



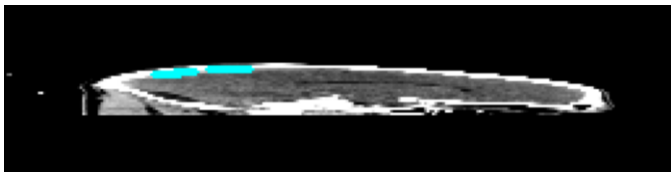

Sagittal Eval Composite

