Axial Image



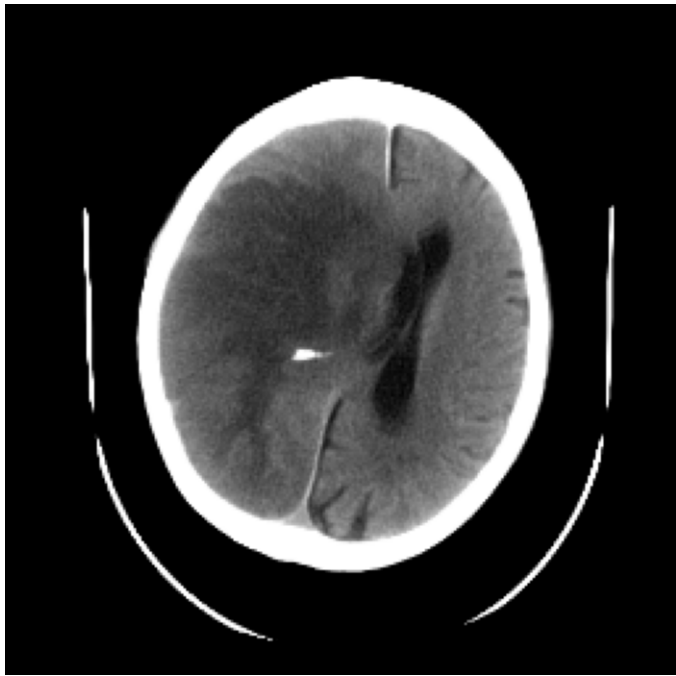

Axial Ground Truth



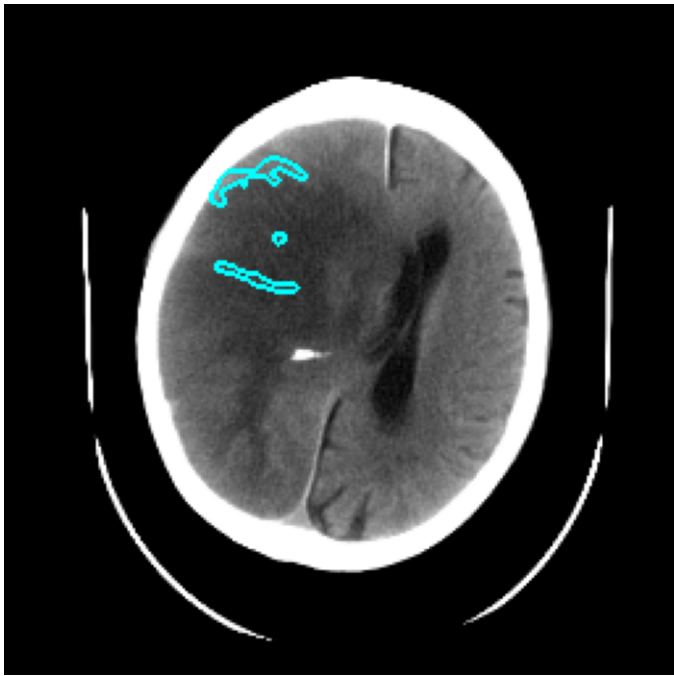

Axial Eval Composite



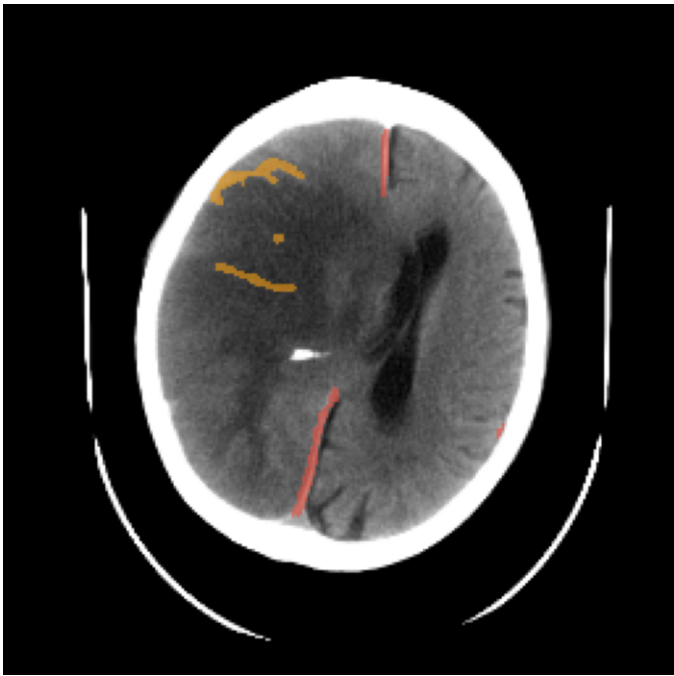

Patient: BHSD_0102
Dice: 0.0000 | IoU: 0.0000
Prec: 0.0000 | Rec: 0.0000 | Spec: 0.9991
TP: 0 | FP: 3745 | FN: 1466 | TN: 4189093
GT Vol: 1466 | Pred Vol: 3745
Over-seg: +255.5% | Under-seg: -100.0%

Diagnosis:
Severe over-segmentation; spurious false-positive clusters present.

- True Positive (TP)
- False Positive (FP)
- False Negative (FN)
- Ground Truth

Coronal Image



Coronal Ground Truth



Coronal Eval Composite



Sagittal Image



Sagittal Ground Truth



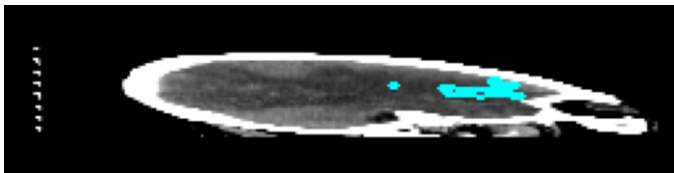

Sagittal Eval Composite

