Axial Image



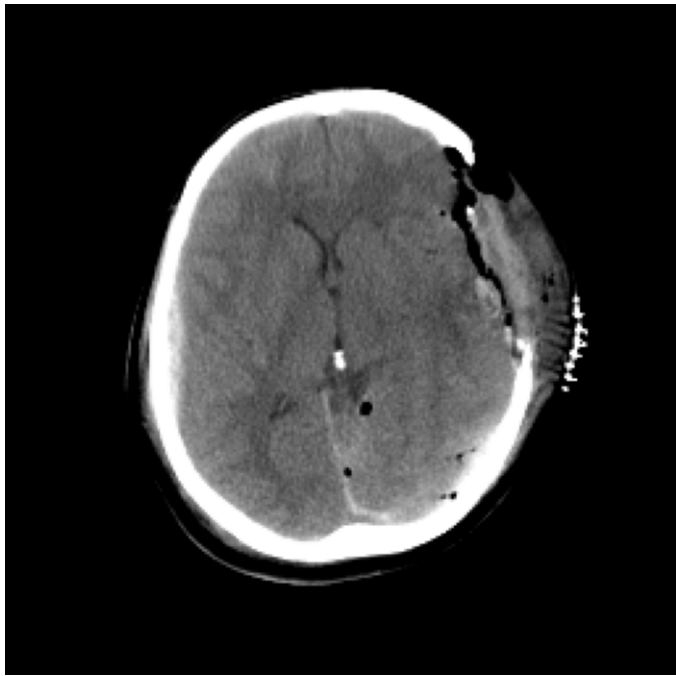

Axial Ground Truth



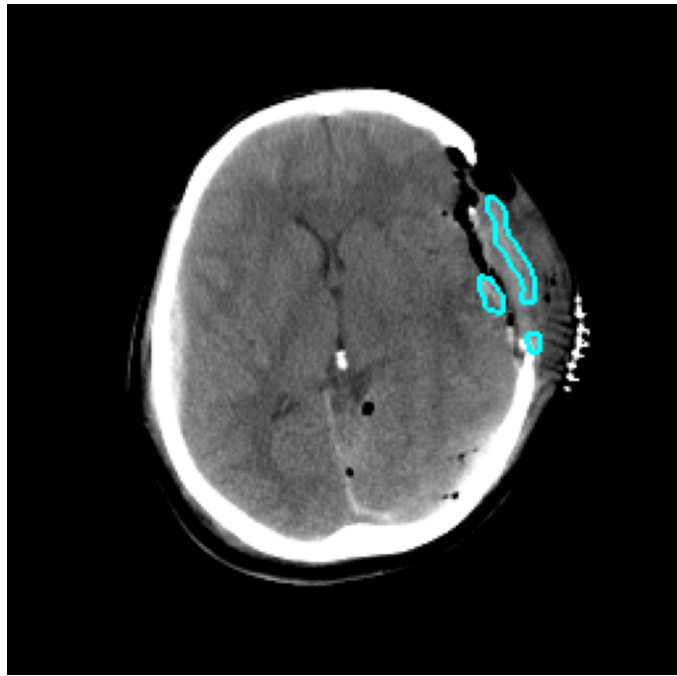

Axial Eval Composite

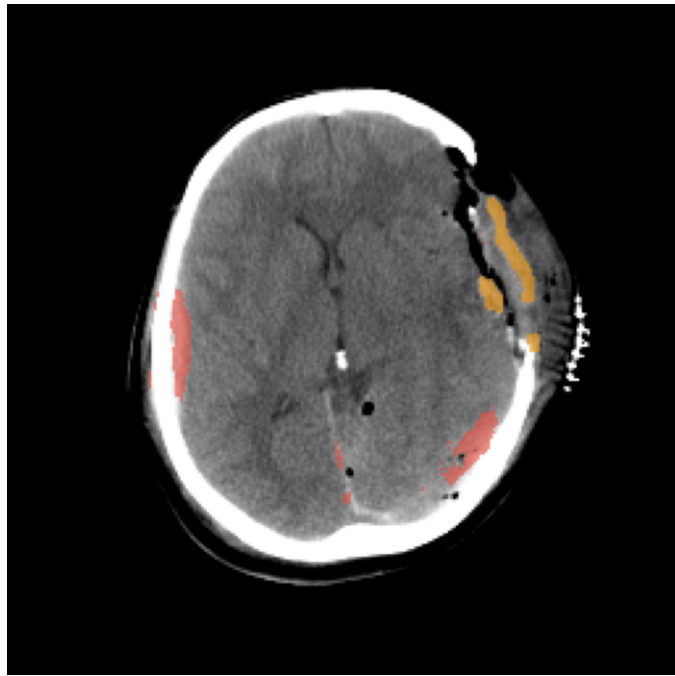

Patient: BHSD_0105
Dice: 0.0101 | IoU: 0.0051
Prec: 0.0068 | Rec: 0.0195 | Spec: 0.9981
TP: 54 | FP: 7879 | FN: 2716 | TN: 4183655
GT Vol: 2770 | Pred Vol: 7933
Over-seg: +284.4% | Under-seg: -98.1%

Diagnosis:
Severe over-segmentation; spurious false-positive clusters present.

- True Positive (TP)
- False Positive (FP)
- False Negative (FN)
- Ground Truth

Coronal Image



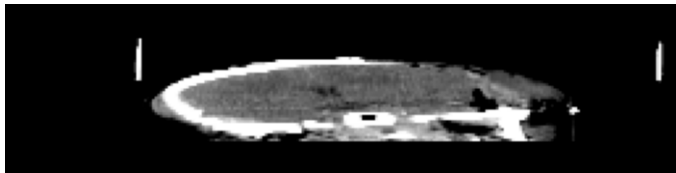

Coronal Ground Truth



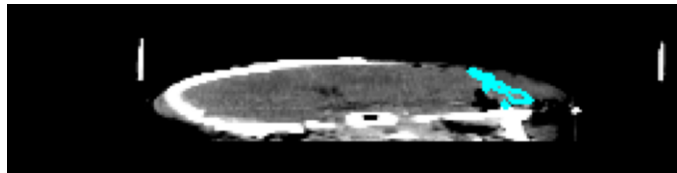

Coronal Eval Composite



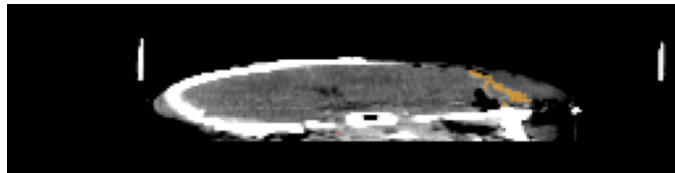

Sagittal Image



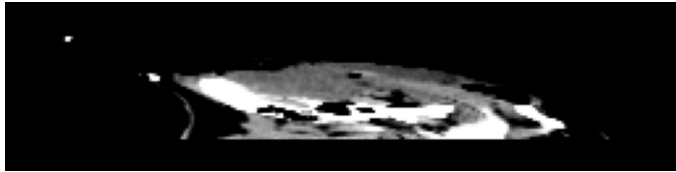

Sagittal Ground Truth



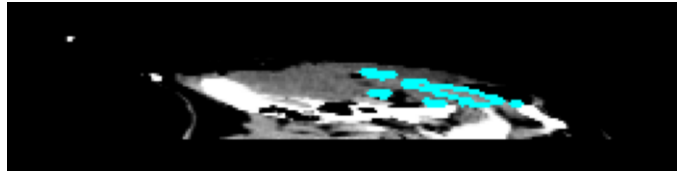

Sagittal Eval Composite

