Axial Image



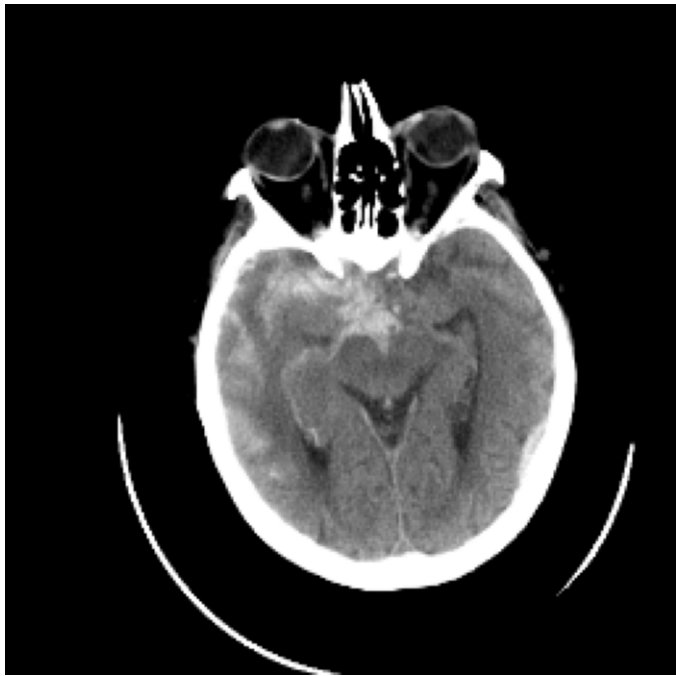

Axial Ground Truth



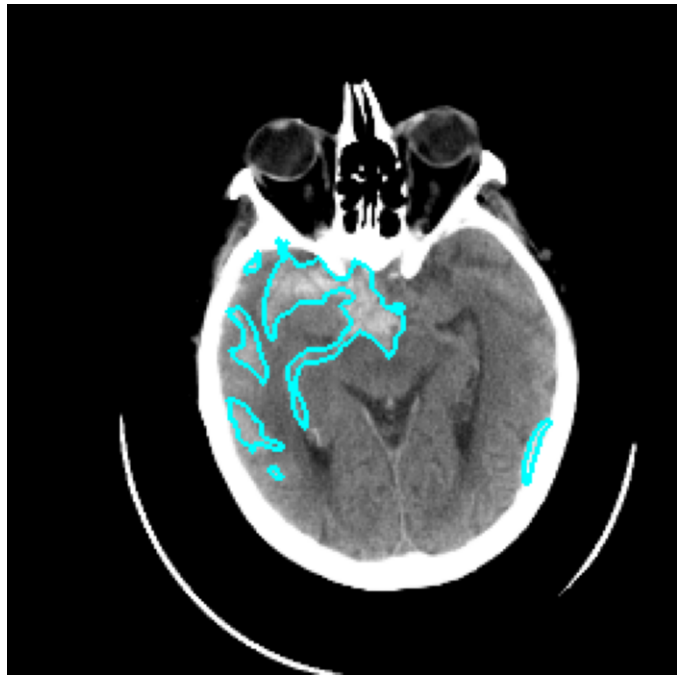

Axial Eval Composite

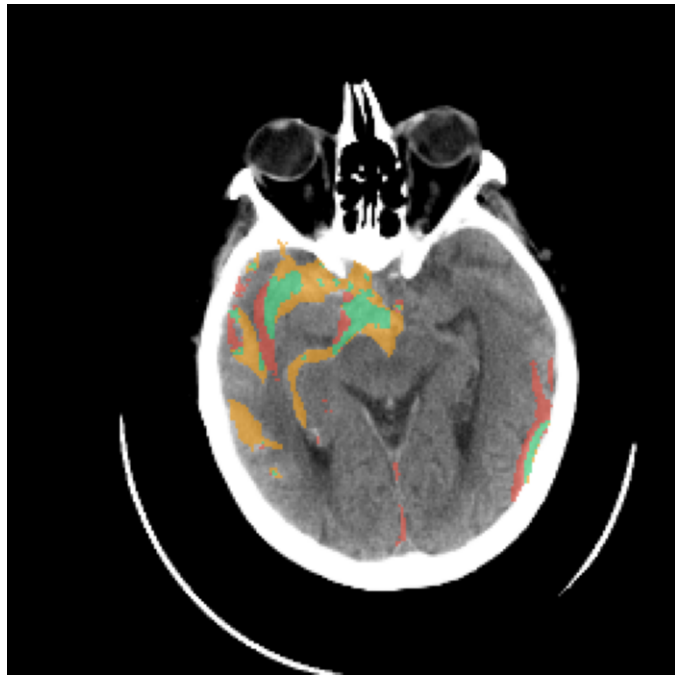

Patient: BHSD_0107
Dice: 0.4078 | IoU: 0.2561
Prec: 0.3434 | Rec: 0.5020 | Spec: 0.9983
TP: 3701 | FP: 7076 | FN: 3672 | TN: 4179855
GT Vol: 7373 | Pred Vol: 10777
Over-seg: +96.0% | Under-seg: -49.8%

Diagnosis:
Severe over-segmentation; spurious false-positive clusters present.

- True Positive (TP)
- False Positive (FP)
- False Negative (FN)
- Ground Truth

Coronal Image



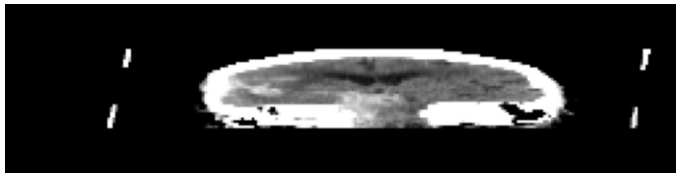

Coronal Ground Truth



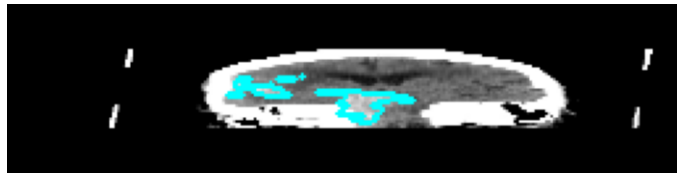

Coronal Eval Composite



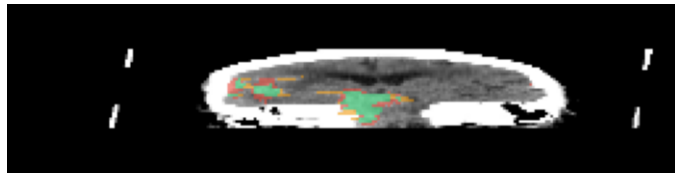

Sagittal Image



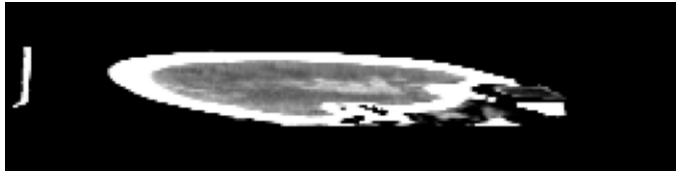

Sagittal Ground Truth



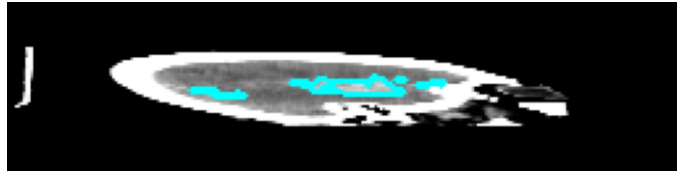

Sagittal Eval Composite

