Axial Image



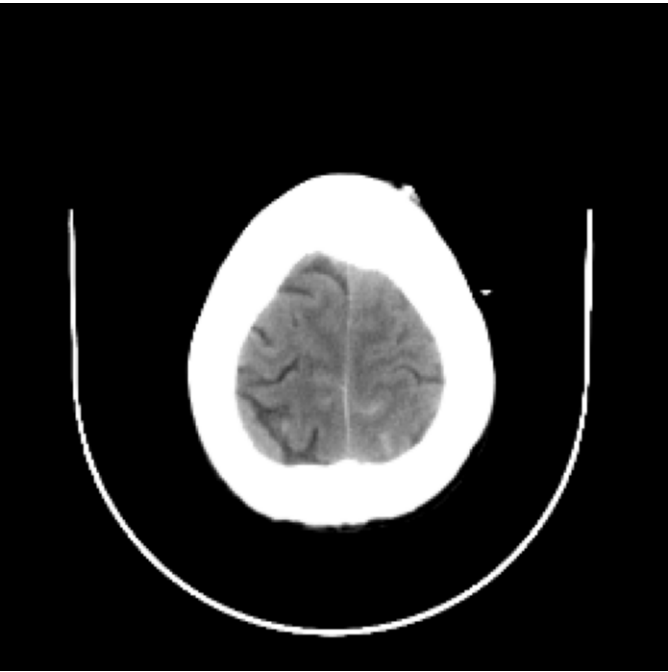

Axial Ground Truth



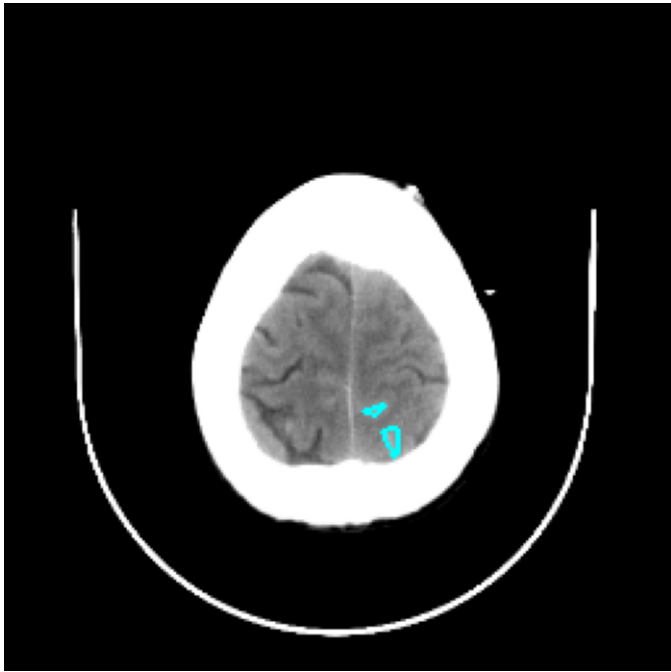

Axial Eval Composite

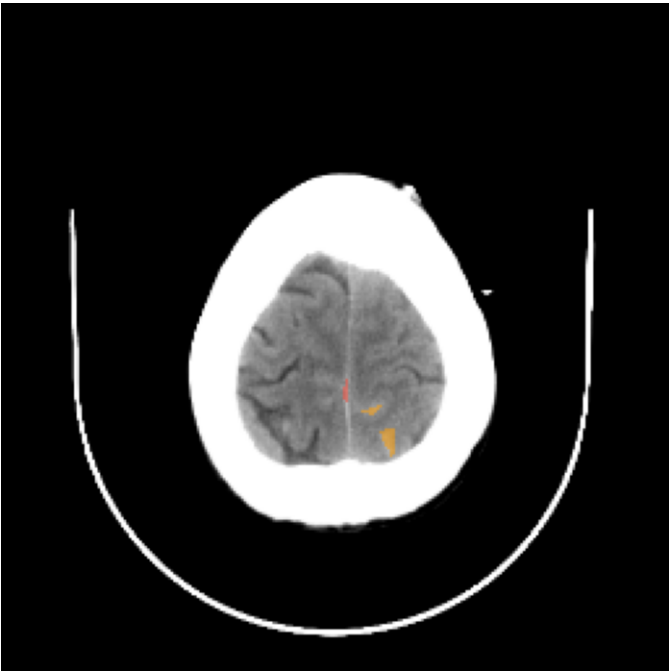

Patient: BHSD_0113
Dice: 0.0004 | IoU: 0.0002
Prec: 0.0002 | Rec: 0.0074 | Spec: 0.9987
TP: 1 | FP: 5258 | FN: 134 | TN: 4188911
GT Vol: 135 | Pred Vol: 5259
Over-seg: +3894.8% | Under-seg: -99.3%

Diagnosis:
Model struggled to segment small lesion structure.

- True Positive (TP)
- False Positive (FP)
- False Negative (FN)
- Ground Truth

Coronal Image



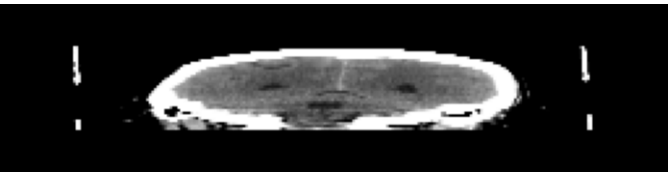

Coronal Ground Truth



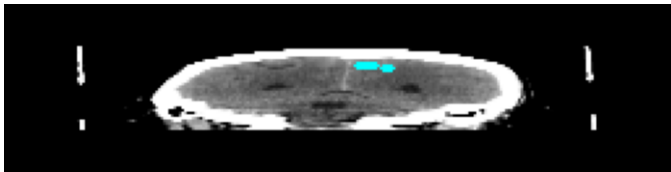

Coronal Eval Composite



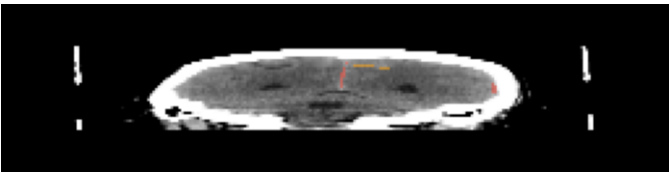

Sagittal Image



Sagittal Ground Truth



Sagittal Eval Composite

