Axial Image



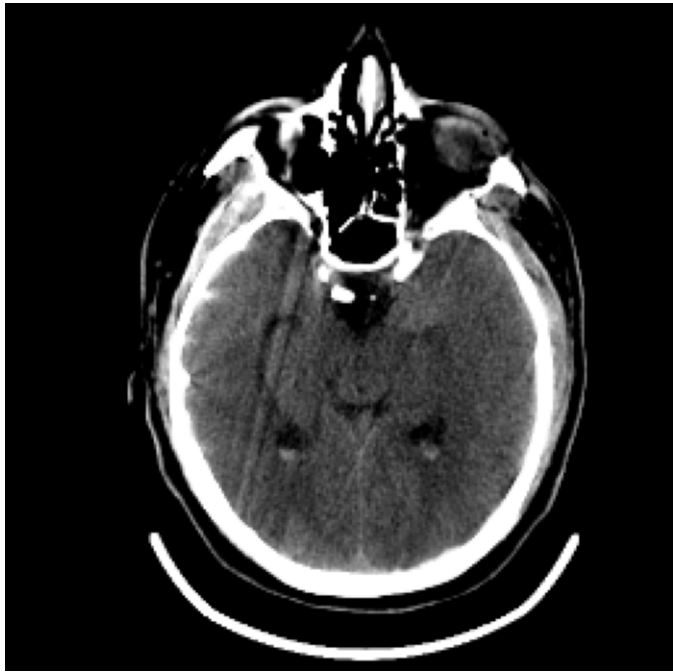

Axial Ground Truth



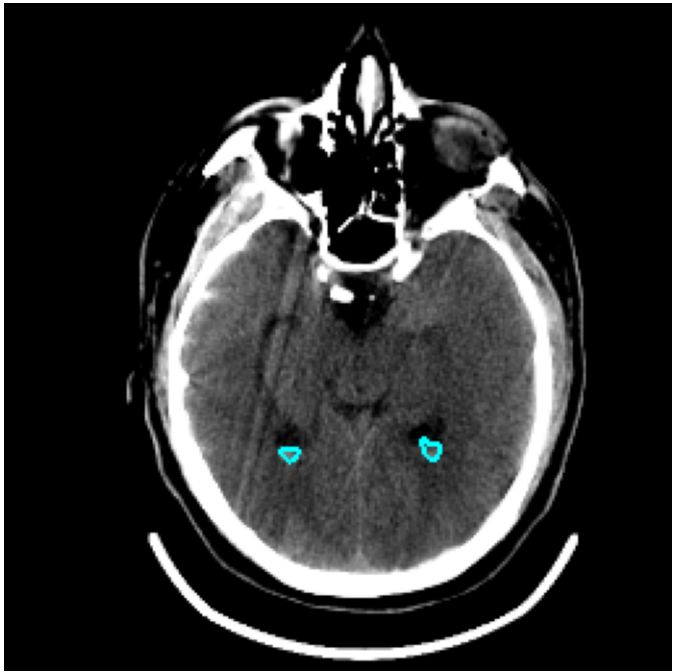

Axial Eval Composite



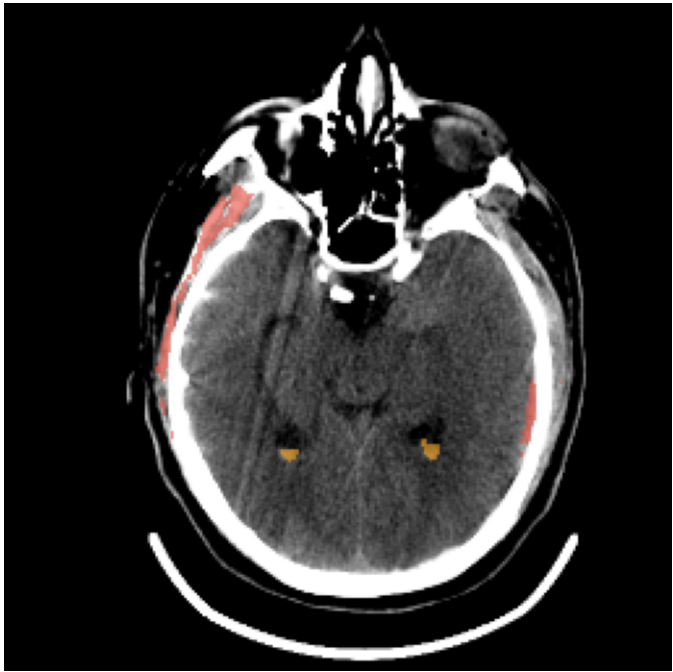

Patient: BHSD_0114
Dice: 0.0000 | IoU: 0.0000
Prec: 0.0000 | Rec: 0.0000 | Spec: 0.9976
TP: 0 | FP: 9917 | FN: 159 | TN: 4184228
GT Vol: 159 | Pred Vol: 9917
Over-seg: +6237.1% | Under-seg: -100.0%

Diagnosis:
Model struggled to segment small lesion structure.

- True Positive (TP)
- False Positive (FP)
- False Negative (FN)
- Ground Truth

Coronal Image



Coronal Ground Truth



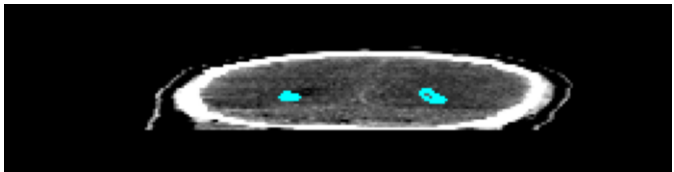

Coronal Eval Composite



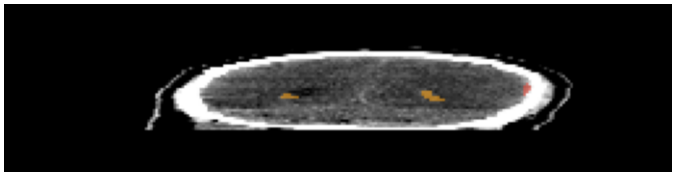

Sagittal Image



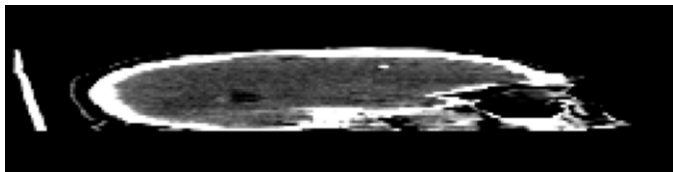

Sagittal Ground Truth



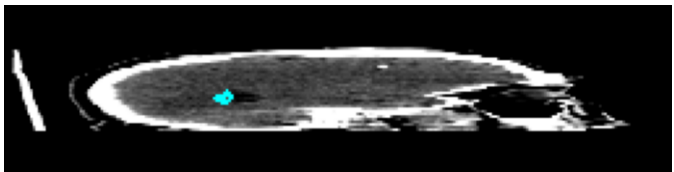

Sagittal Eval Composite

