Axial Image



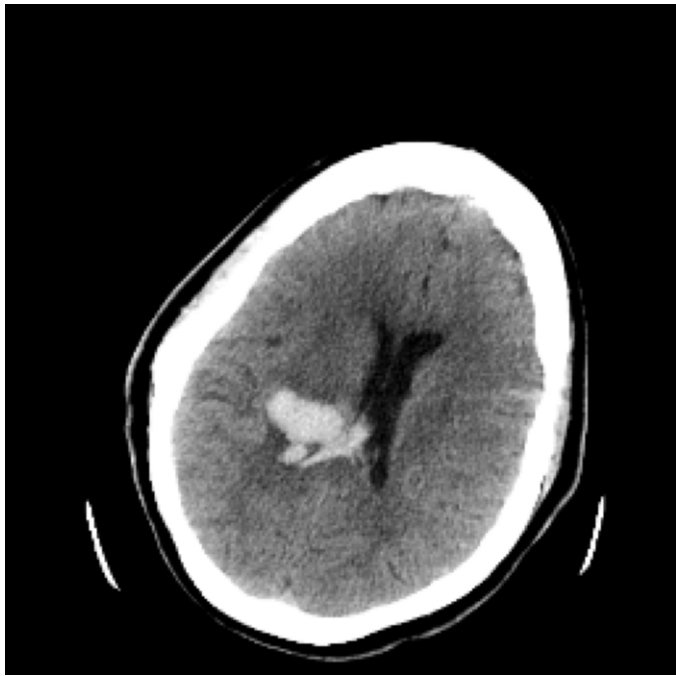

Axial Ground Truth



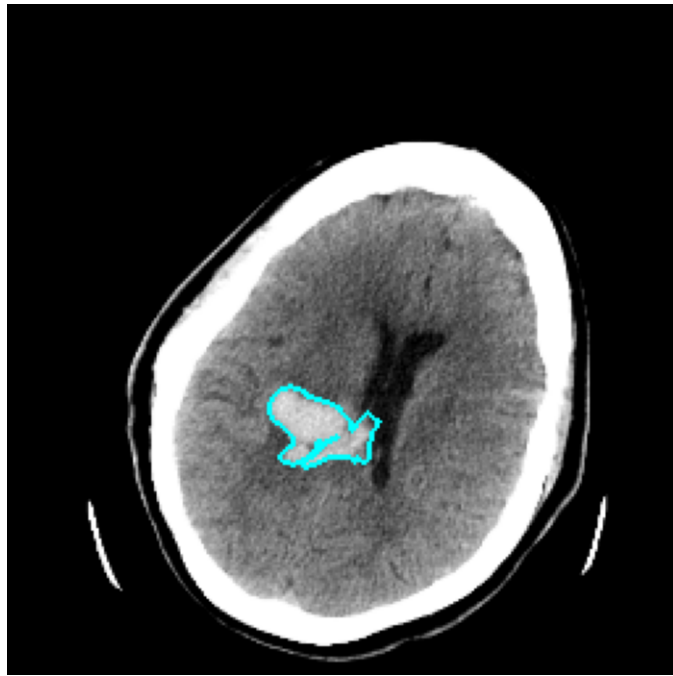

Axial Eval Composite



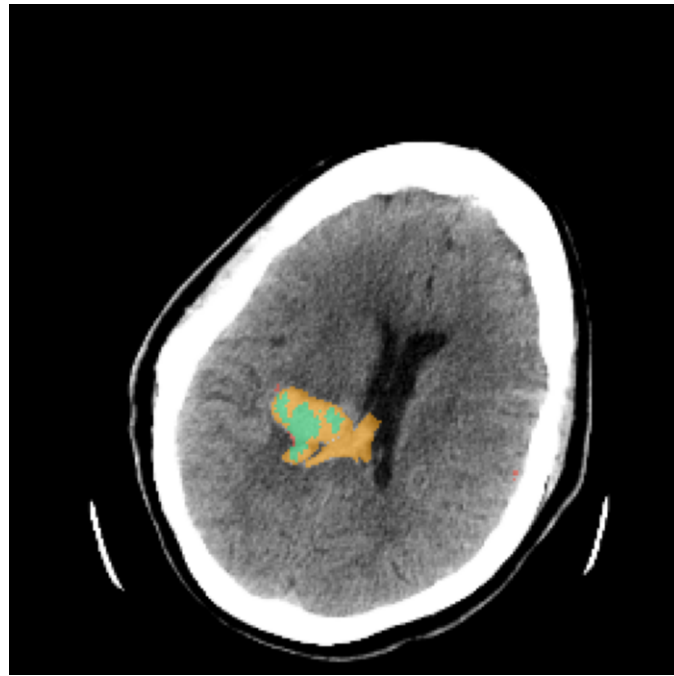

Patient: BHSD_0118
Dice: 0.3377 | IoU: 0.2031
Prec: 0.3064 | Rec: 0.3760 | Spec: 0.9994
TP: 1117 | FP: 2528 | FN: 1854 | TN: 4188805
GT Vol: 2971 | Pred Vol: 3645
Over-seg: +85.1% | Under-seg: -62.4%

Diagnosis:
Severe over-segmentation; spurious false-positive clusters present.

True Positive (TP)
False Positive (FP)
False Negative (FN)
Ground Truth

Coronal Image



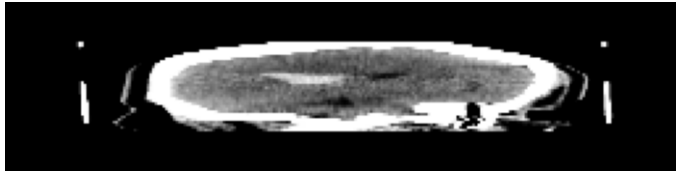

Coronal Ground Truth



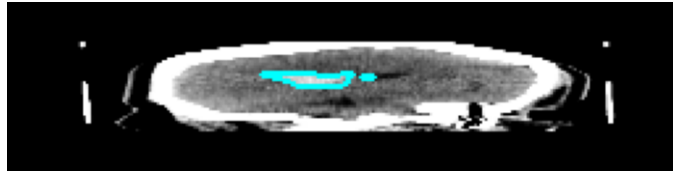

Coronal Eval Composite



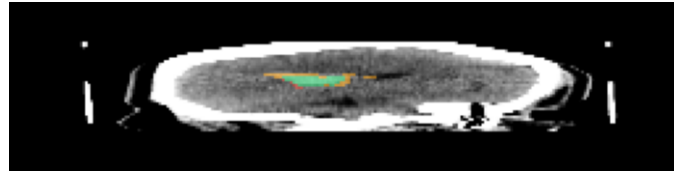

Sagittal Image



Sagittal Ground Truth



Sagittal Eval Composite

