Axial Image



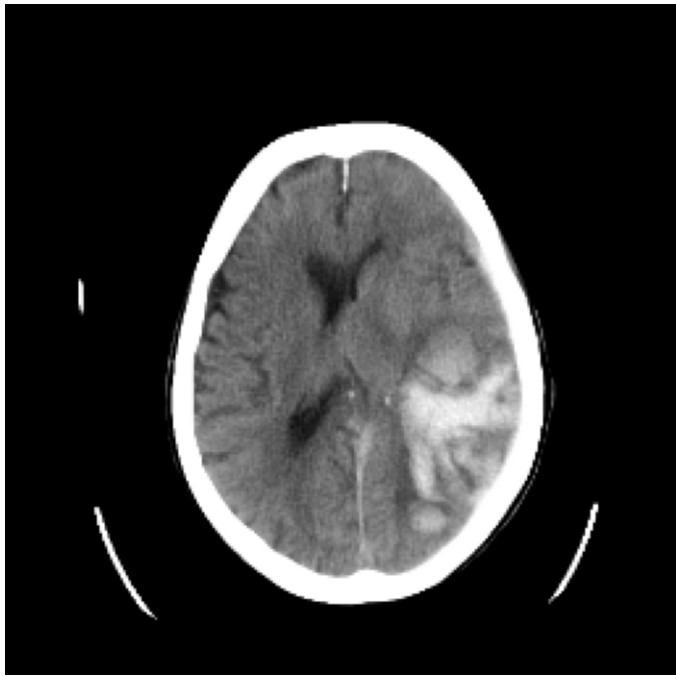

Axial Ground Truth



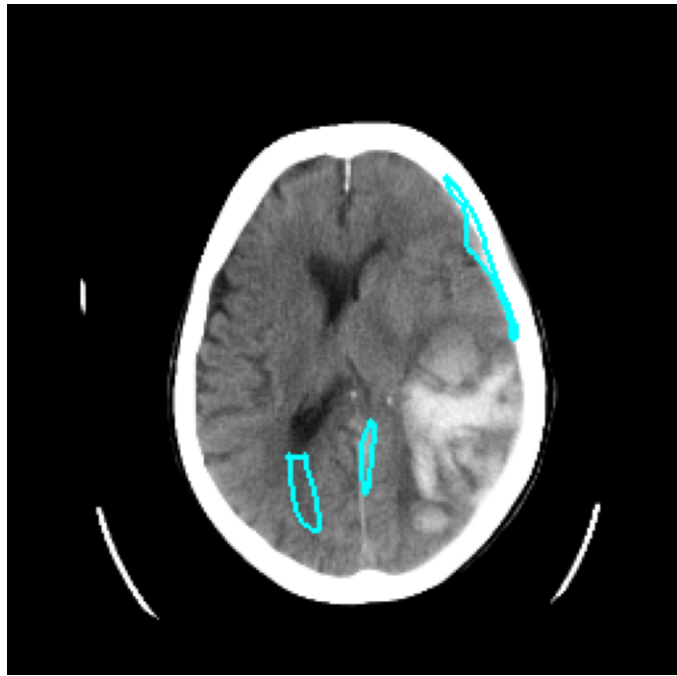

Axial Eval Composite

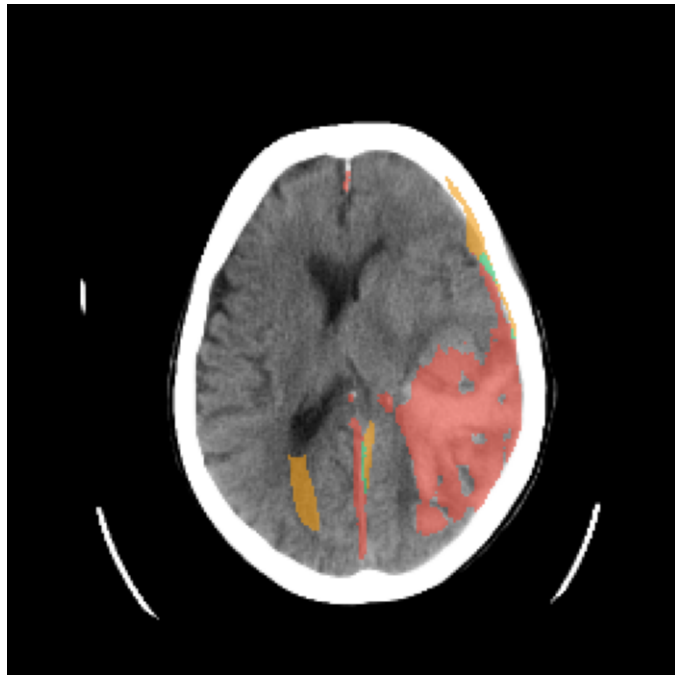

Patient: BHSD_0121
Dice: 0.0544 | IoU: 0.0280
Prec: 0.0311 | Rec: 0.2166 | Spec: 0.9935
TP: 868 | FP: 27031 | FN: 3140 | TN: 4163265
GT Vol: 4008 | Pred Vol: 27899
Over-seg: +674.4% | Under-seg: -78.3%

Diagnosis:
Severe over-segmentation; spurious false-positive clusters present.

True Positive (TP)
False Positive (FP)
False Negative (FN)
Ground Truth

Coronal Image



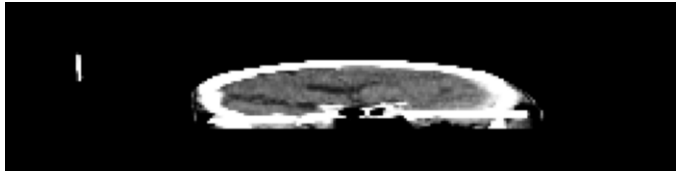

Coronal Ground Truth



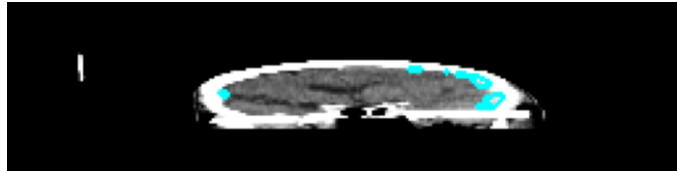

Coronal Eval Composite



Sagittal Image



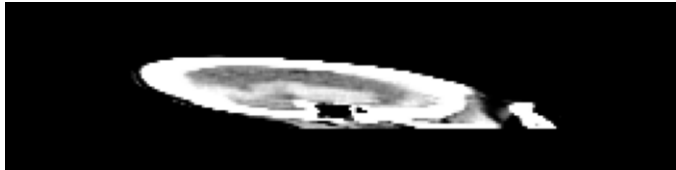

Sagittal Ground Truth



Sagittal Eval Composite

