Axial Image



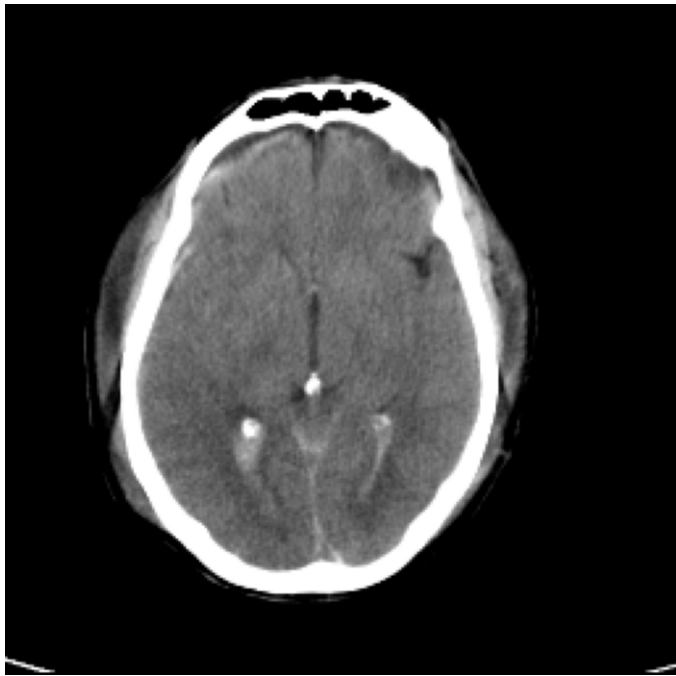

Axial Ground Truth



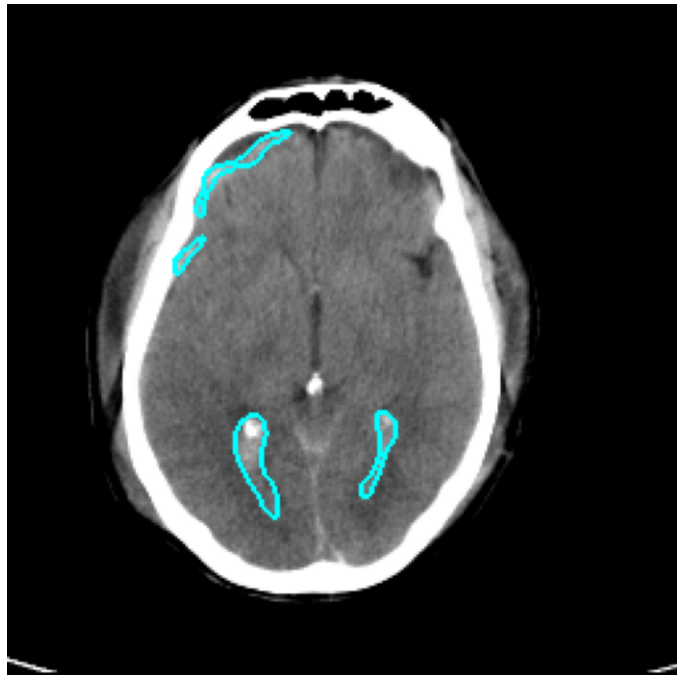

Axial Eval Composite

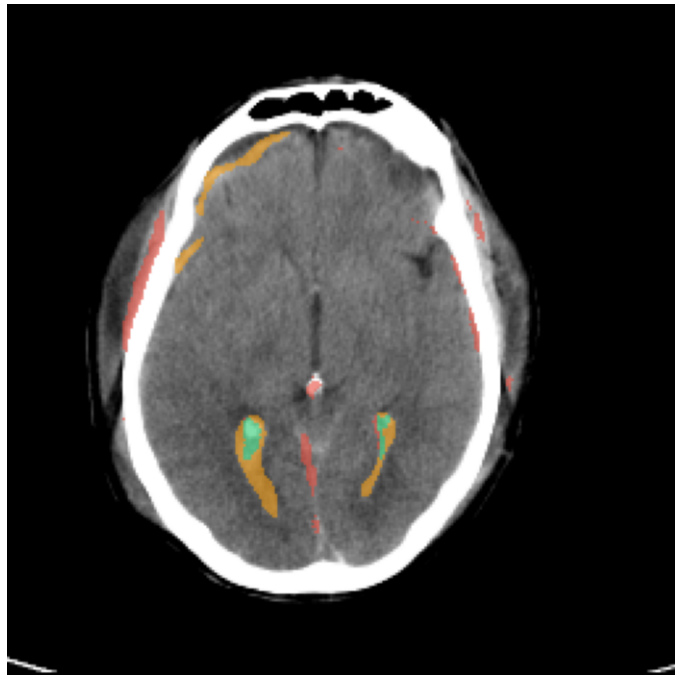

Patient: BHSD_0124
Dice: 0.1209 | IoU: 0.0643
Prec: 0.1149 | Rec: 0.1276 | Spec: 0.9985
TP: 791 | FP: 6095 | FN: 5410 | TN: 4182008
GT Vol: 6201 | Pred Vol: 6886
Over-seg: +98.3% | Under-seg: -87.2%

Diagnosis:
Severe over-segmentation; spurious false-positive clusters present.

True Positive (TP)
False Positive (FP)
False Negative (FN)
Ground Truth

Coronal Image



Coronal Ground Truth



Coronal Eval Composite



Sagittal Image



Sagittal Ground Truth



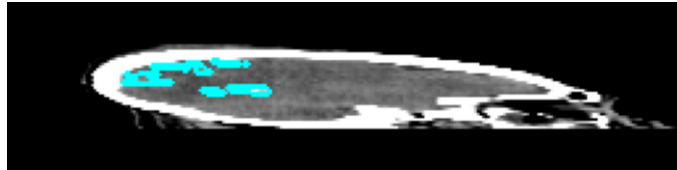

Sagittal Eval Composite

