Axial Image



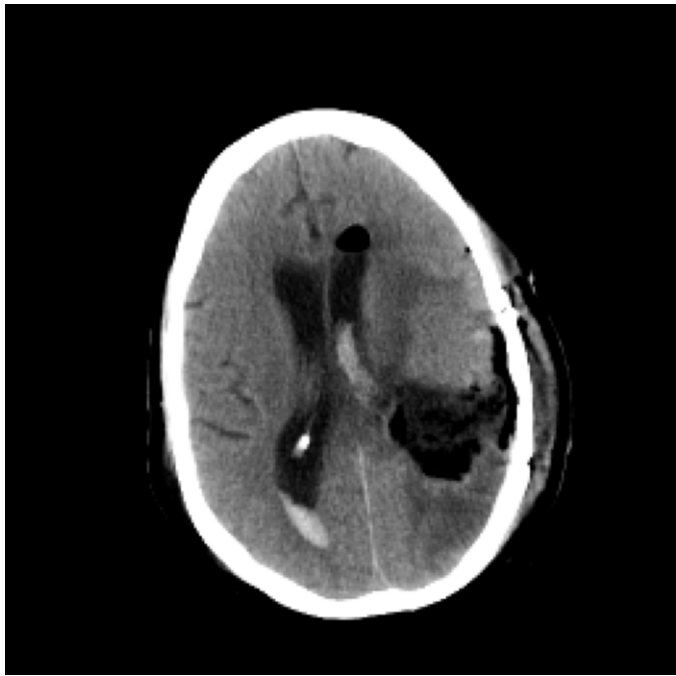

Axial Ground Truth



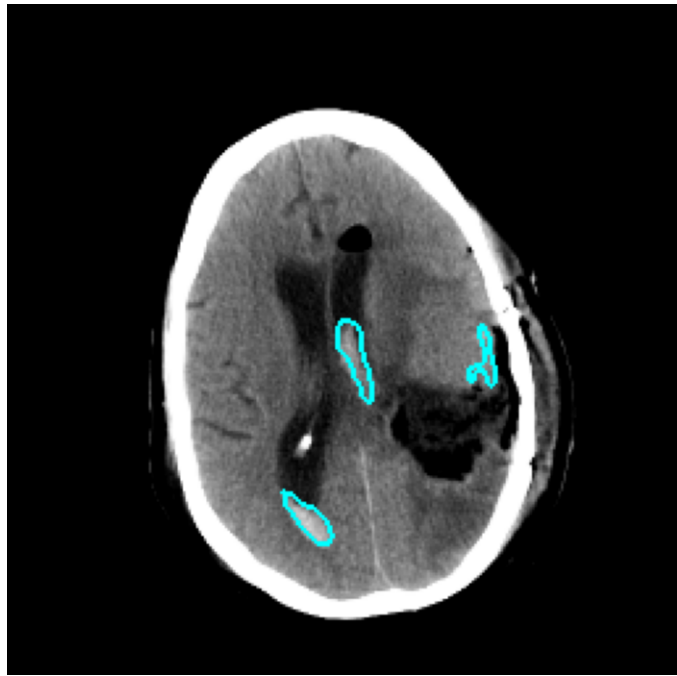

Axial Eval Composite



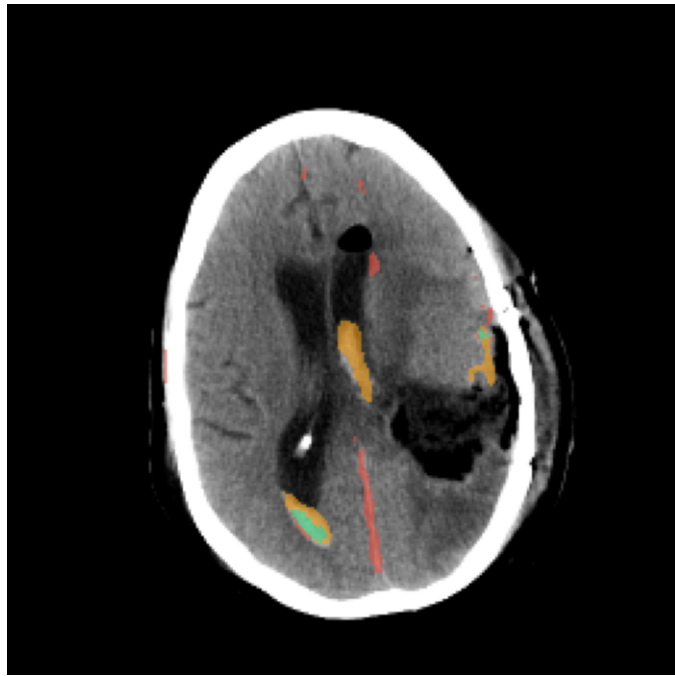

Patient: BHSD_0126
Dice: 0.0502 | IoU: 0.0257
Prec: 0.0292 | Rec: 0.1786 | Spec: 0.9983
TP: 217 | FP: 7218 | FN: 998 | TN: 4185871
GT Vol: 1215 | Pred Vol: 7435
Over-seg: +594.1% | Under-seg: -82.1%

Diagnosis:
Severe over-segmentation; spurious false-positive clusters present.

- True Positive (TP)
- False Positive (FP)
- False Negative (FN)
- Ground Truth

Coronal Image



Coronal Ground Truth



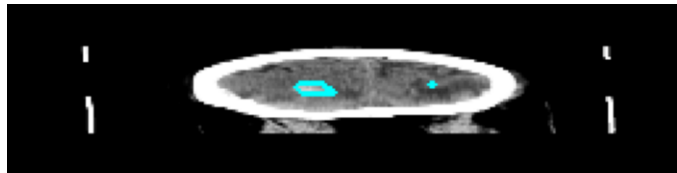

Coronal Eval Composite



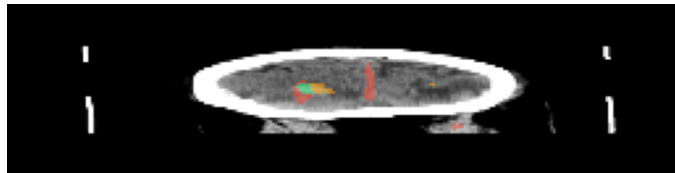

Sagittal Image



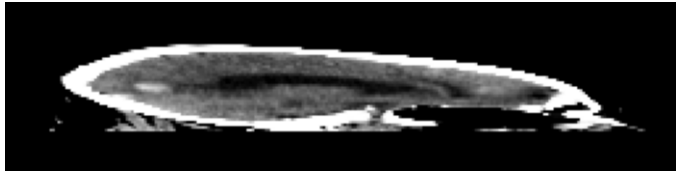

Sagittal Ground Truth



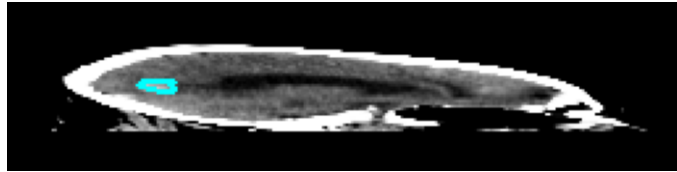

Sagittal Eval Composite

