Axial Image



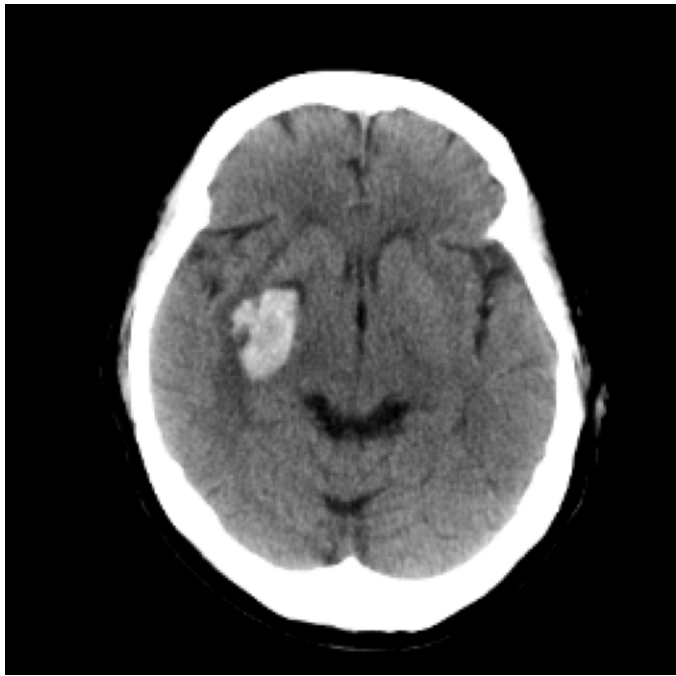

Axial Ground Truth



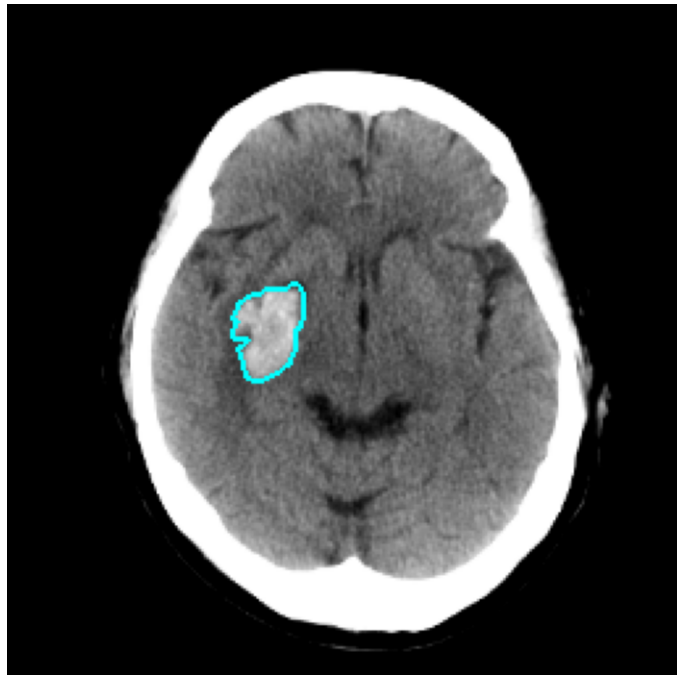

Axial Eval Composite



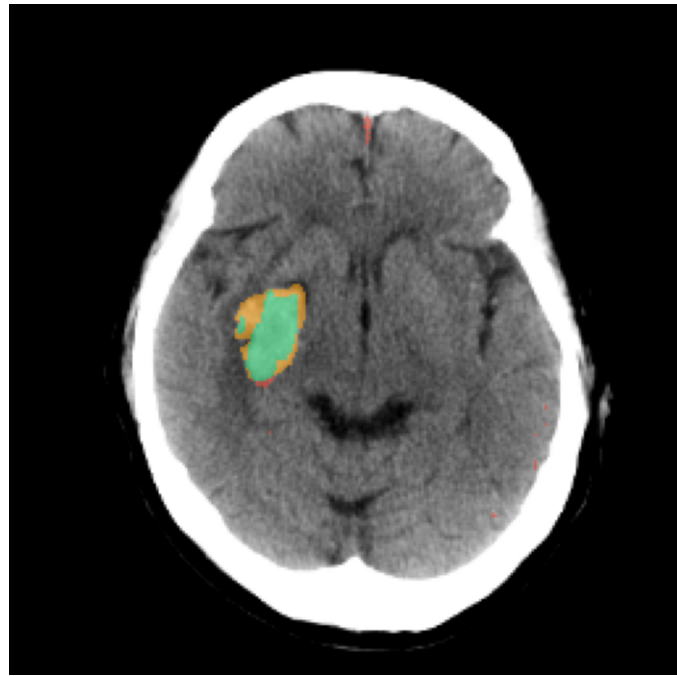

Patient: BHSD_0137
Dice: 0.5167 | IoU: 0.3483
Prec: 0.4127 | Rec: 0.6907 | Spec: 0.9992
TP: 2284 | FP: 3250 | FN: 1023 | TN: 4187747
GT Vol: 3307 | Pred Vol: 5534
Over-seg: +98.3% | Under-seg: -30.9%

Diagnosis:
Severe over-segmentation; spurious false-positive clusters present.

- True Positive (TP)
- False Positive (FP)
- False Negative (FN)
- Ground Truth

Coronal Image



Coronal Ground Truth



Coronal Eval Composite



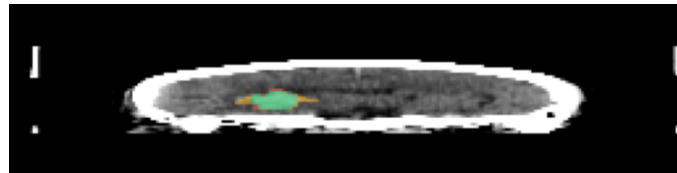

Sagittal Image



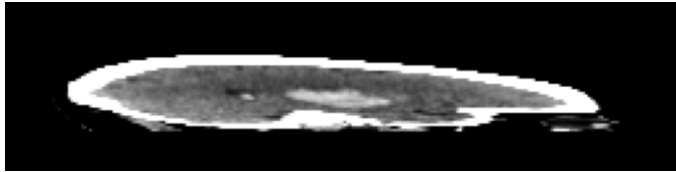

Sagittal Ground Truth



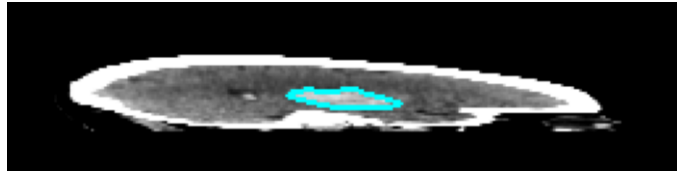

Sagittal Eval Composite

