Axial Image



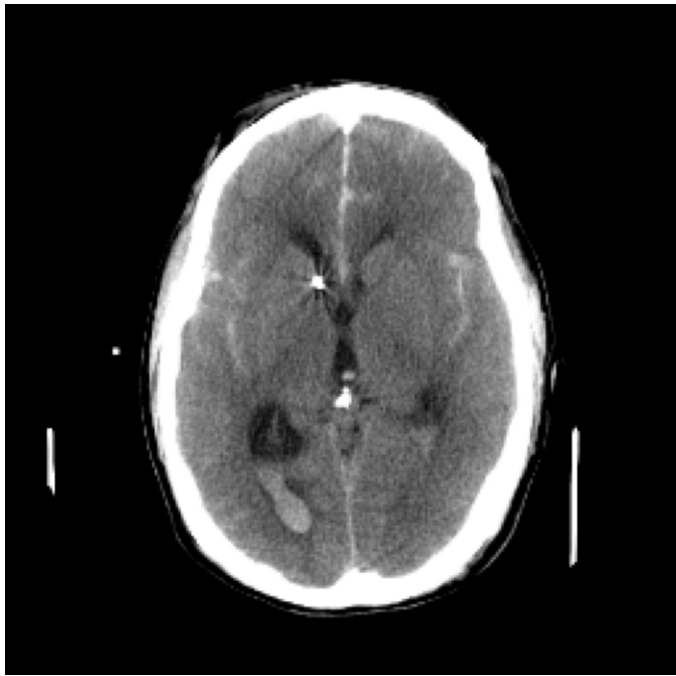

Axial Ground Truth



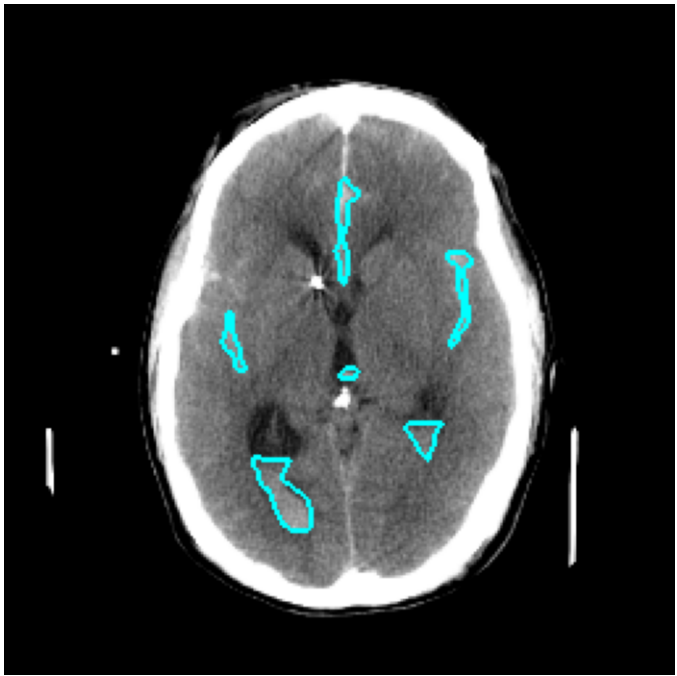

Axial Eval Composite

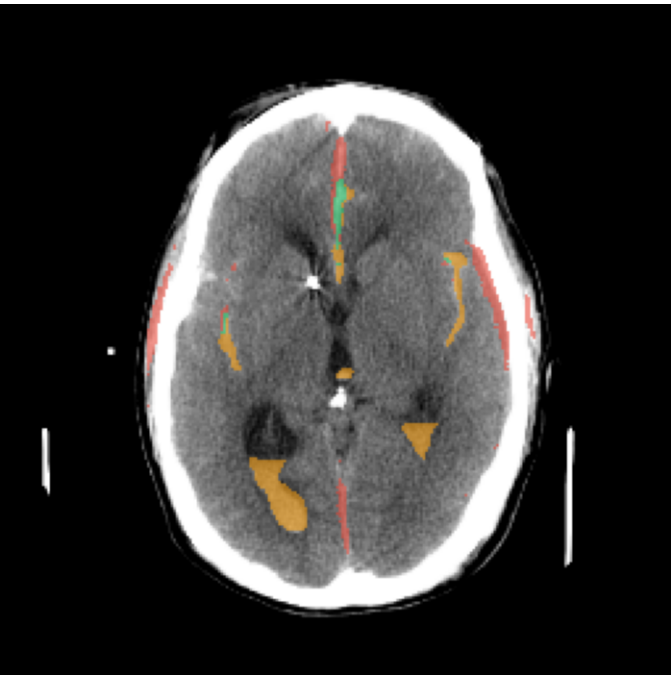

Patient: BHSD_0139
Dice: 0.0920 | IoU: 0.0482
Prec: 0.0674 | Rec: 0.1451 | Spec: 0.9982
TP: 546 | FP: 7556 | FN: 3217 | TN: 4182985
GT Vol: 3763 | Pred Vol: 8102
Over-seg: +200.8% | Under-seg: -85.5%

Diagnosis:
Severe over-segmentation; spurious false-positive clusters present.

- True Positive (TP)
- False Positive (FP)
- False Negative (FN)
- Ground Truth

Coronal Image



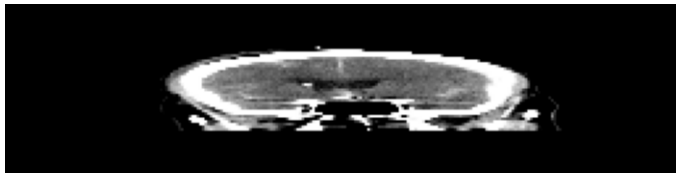

Coronal Ground Truth



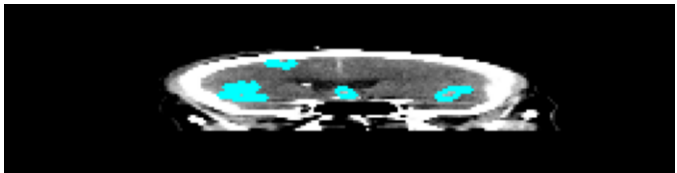

Coronal Eval Composite



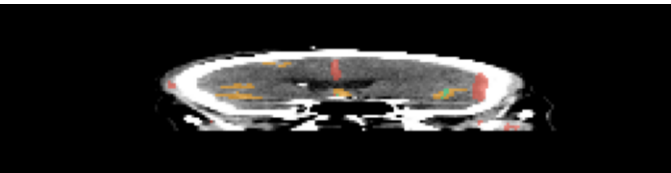

Sagittal Image



Sagittal Ground Truth



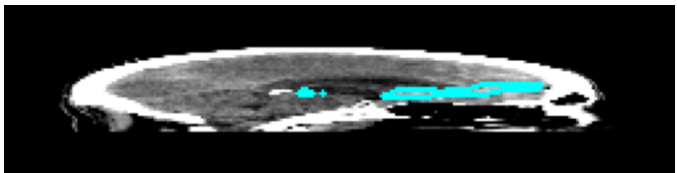

Sagittal Eval Composite

