Axial Image



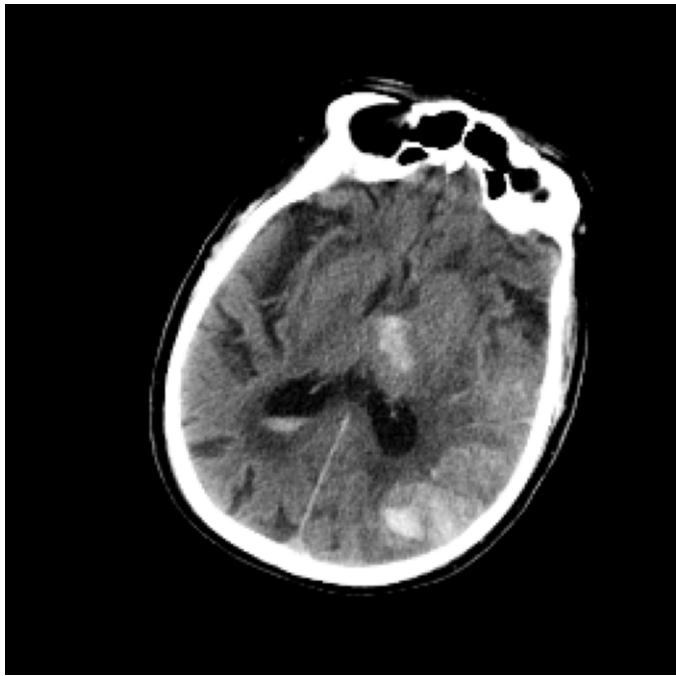

Axial Ground Truth



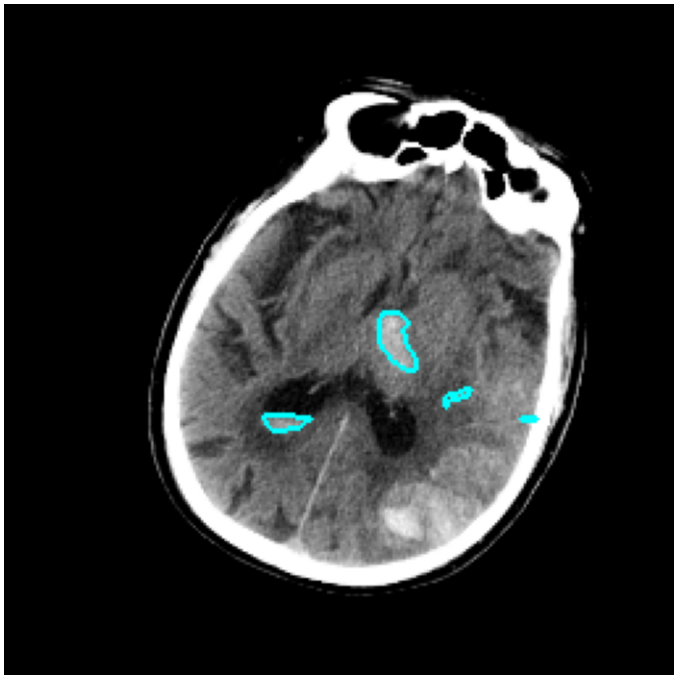

Axial Eval Composite

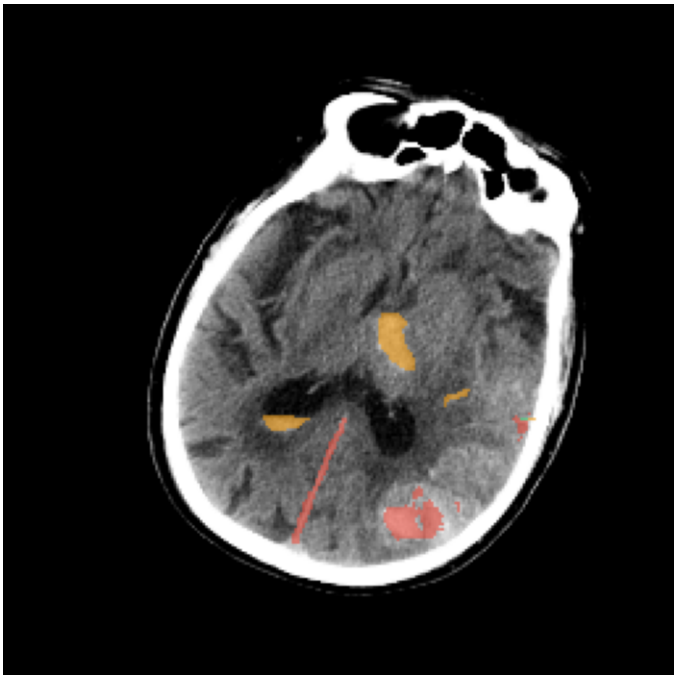

Patient: BHSD_0142
Dice: 0.0108 | IoU: 0.0054
Prec: 0.0070 | Rec: 0.0239 | Spec: 0.9989
TP: 31 | FP: 4428 | FN: 1264 | TN: 4188581
GT Vol: 1295 | Pred Vol: 4459
Over-seg: +341.9% | Under-seg: -97.6%

Diagnosis:
Severe over-segmentation; spurious false-positive clusters present.

- True Positive (TP)
- False Positive (FP)
- False Negative (FN)
- Ground Truth

Coronal Image



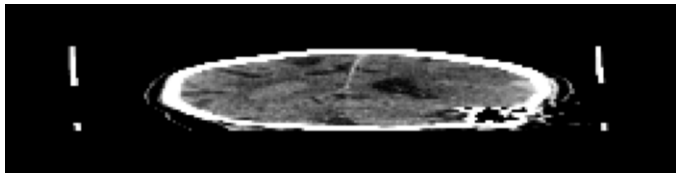

Coronal Ground Truth



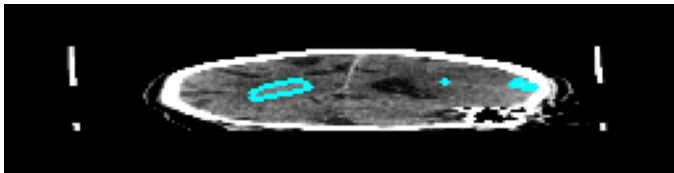

Coronal Eval Composite



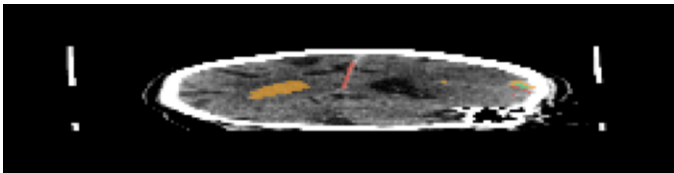

Sagittal Image



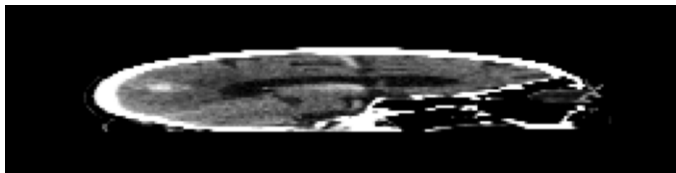

Sagittal Ground Truth



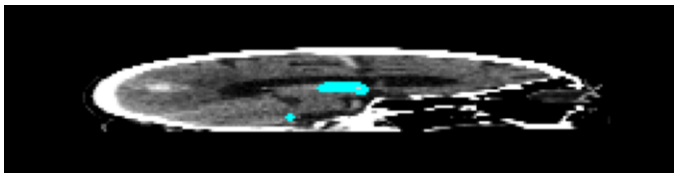

Sagittal Eval Composite

