Axial Image



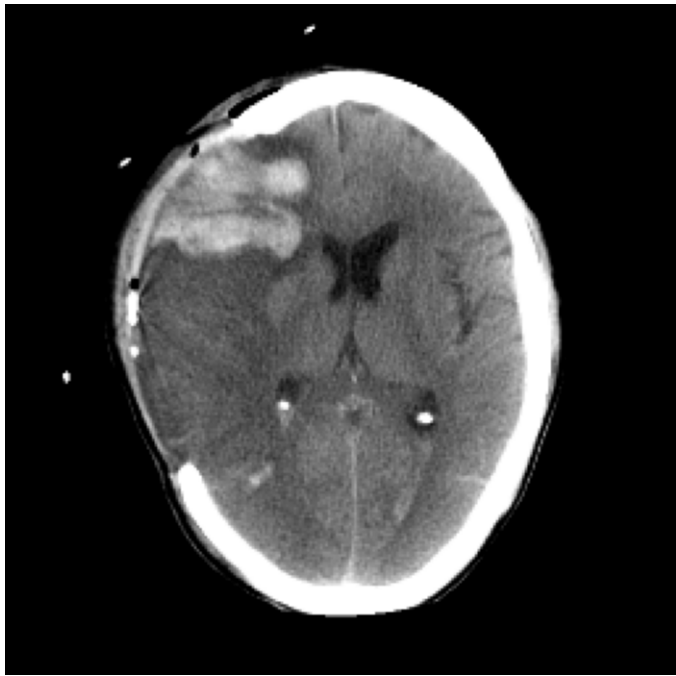

Axial Ground Truth



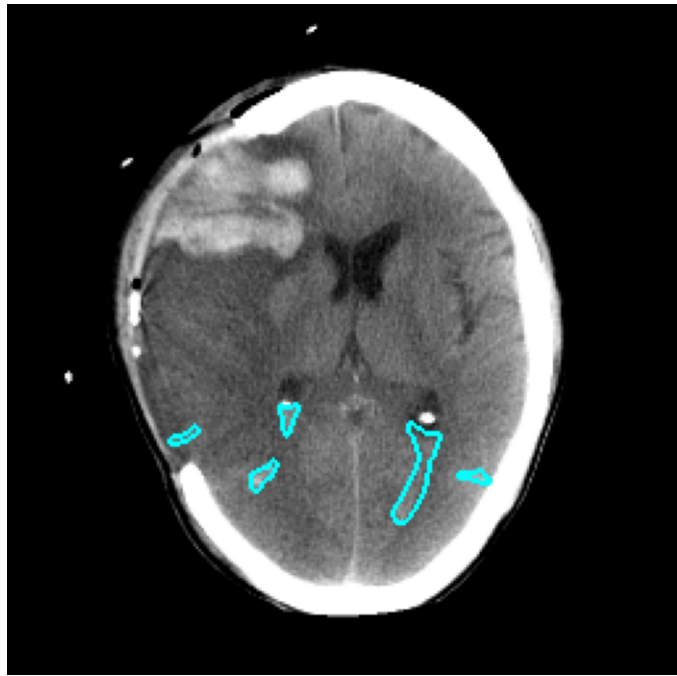

Axial Eval Composite



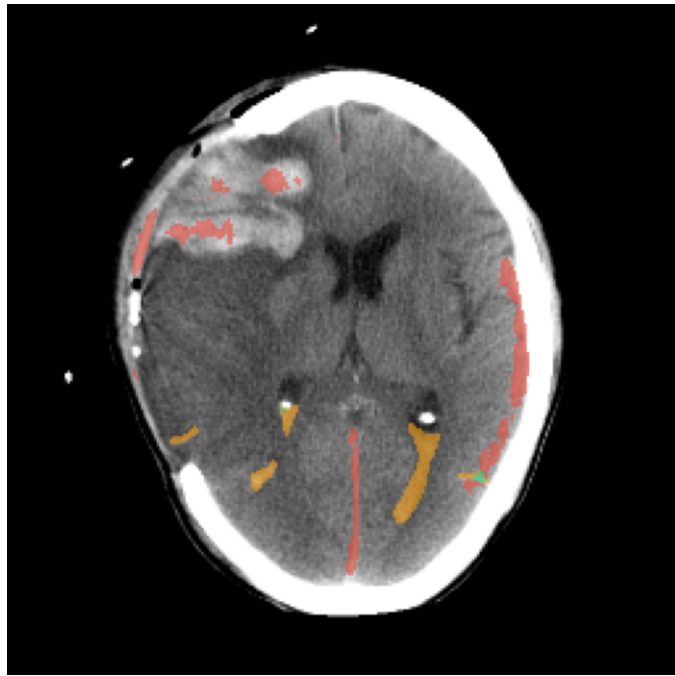

Patient: BHSD_0145
Dice: 0.0031 | IoU: 0.0015
Prec: 0.0017 | Rec: 0.0131 | Spec: 0.9975
TP: 18 | FP: 10348 | FN: 1354 | TN: 4182584
GT Vol: 1372 | Pred Vol: 10366
Over-seg: +754.2% | Under-seg: -98.7%

Diagnosis:
Severe over-segmentation; spurious false-positive clusters present.

- True Positive (TP)
- False Positive (FP)
- False Negative (FN)
- Ground Truth

Coronal Image



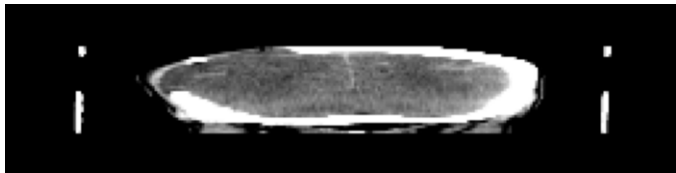

Coronal Ground Truth



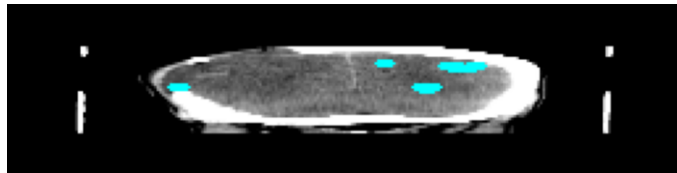

Coronal Eval Composite



Sagittal Image



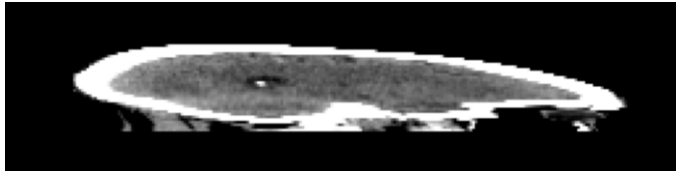

Sagittal Ground Truth



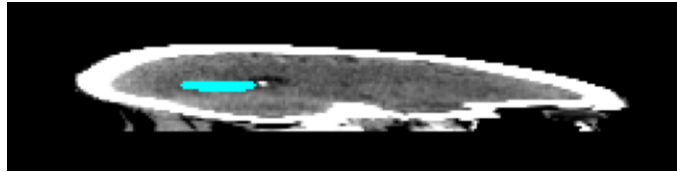

Sagittal Eval Composite

