Axial Image



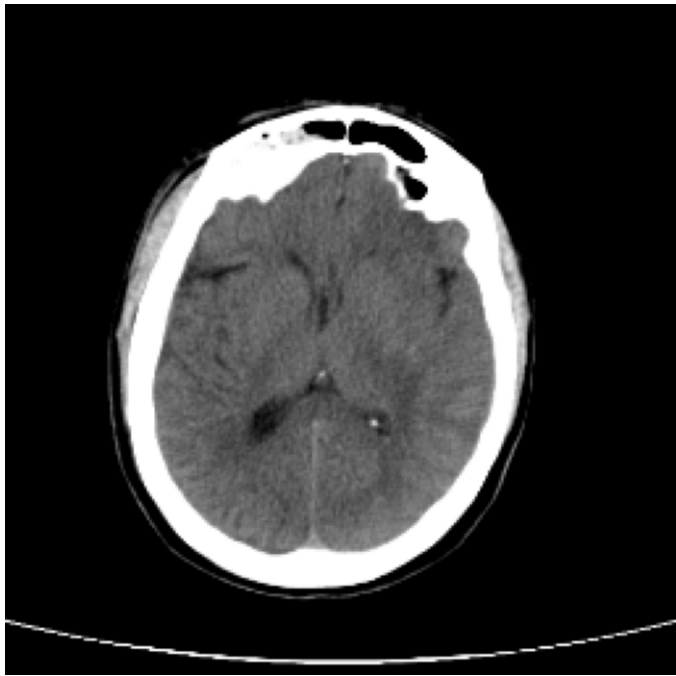

Axial Ground Truth



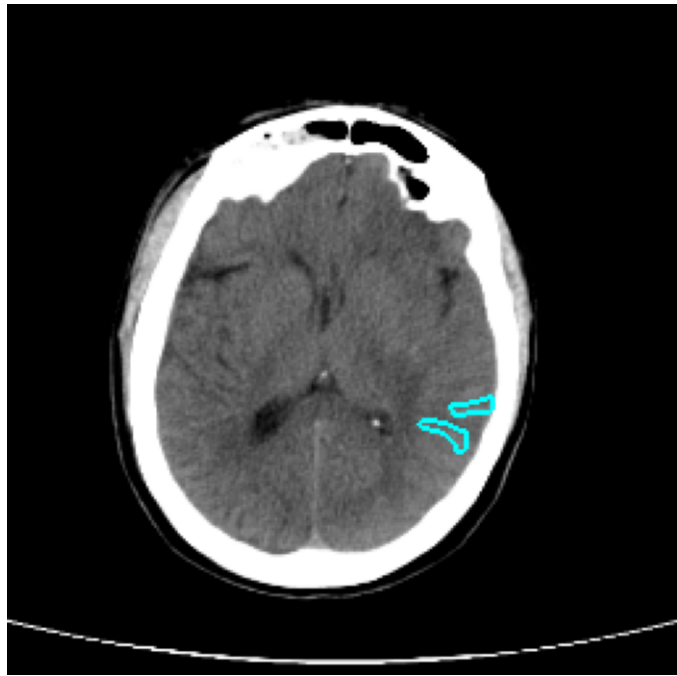

Axial Eval Composite



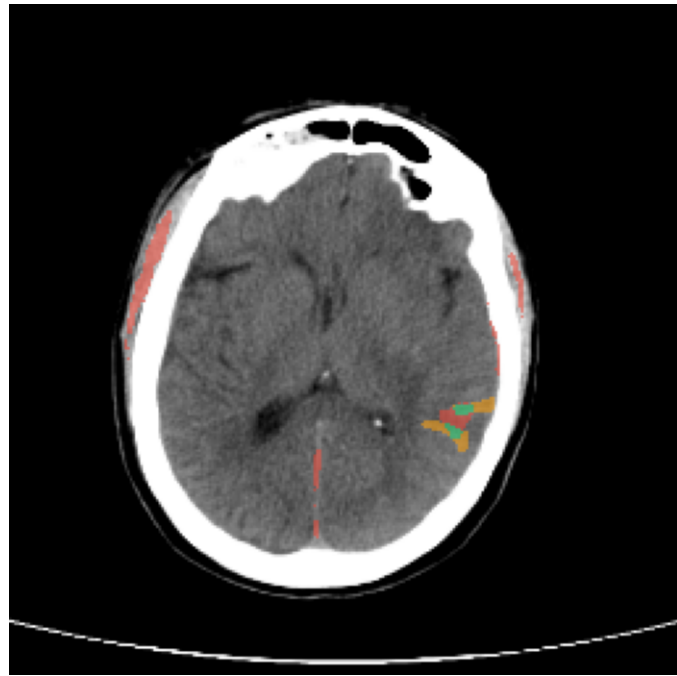

Patient: BHSD_0147
Dice: 0.0215 | IoU: 0.0108
Prec: 0.0123 | Rec: 0.0821 | Spec: 0.9981
TP: 97 | FP: 7765 | FN: 1085 | TN: 4185357
GT Vol: 1182 | Pred Vol: 7862
Over-seg: +656.9% | Under-seg: -91.8%

Diagnosis:
Severe over-segmentation; spurious false-positive clusters present.

- True Positive (TP)
- False Positive (FP)
- False Negative (FN)
- Ground Truth

Coronal Image



Coronal Ground Truth



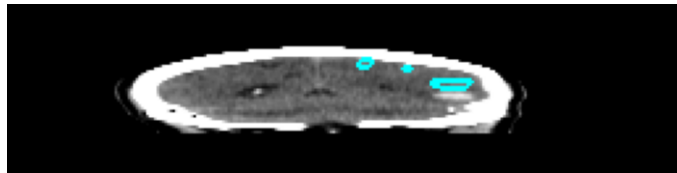

Coronal Eval Composite



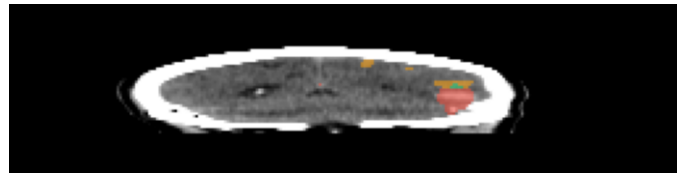

Sagittal Image



Sagittal Ground Truth



Sagittal Eval Composite

