Axial Image



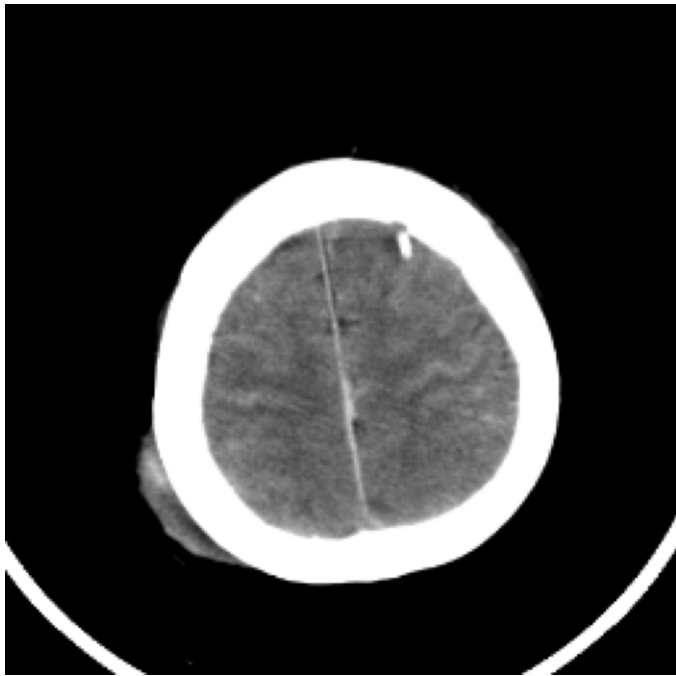

Axial Ground Truth



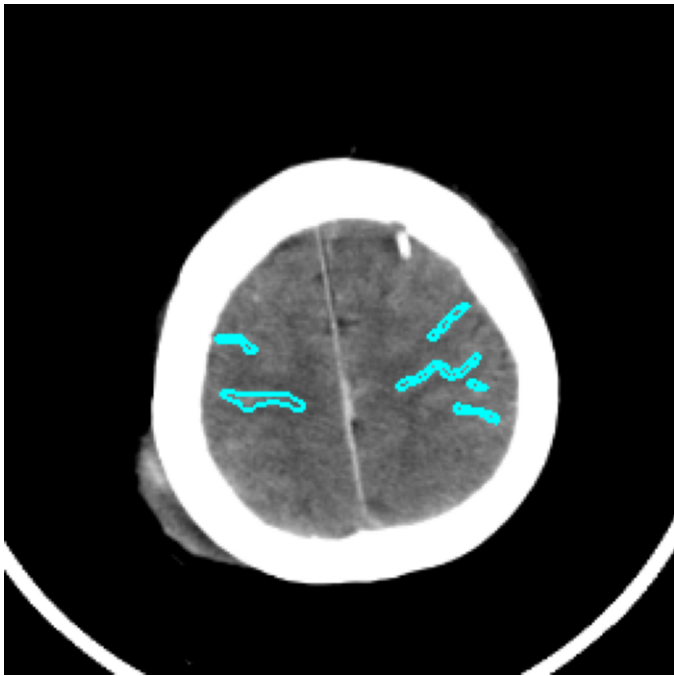

Axial Eval Composite



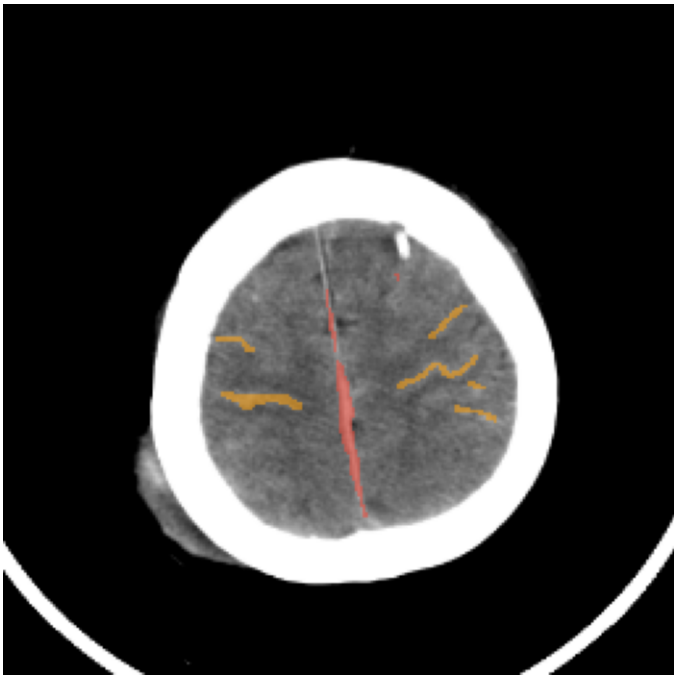

Patient: BHSD_0150
Dice: 0.0039 | IoU: 0.0020
Prec: 0.0022 | Rec: 0.0223 | Spec: 0.9963
TP: 34 | FP: 15694 | FN: 1492 | TN: 4177084
GT Vol: 1526 | Pred Vol: 15728
Over-seg: +1028.4% | Under-seg: -97.8%

Diagnosis:
Severe over-segmentation; spurious false-positive clusters present.

- True Positive (TP)
- False Positive (FP)
- False Negative (FN)
- Ground Truth

Coronal Image



Coronal Ground Truth



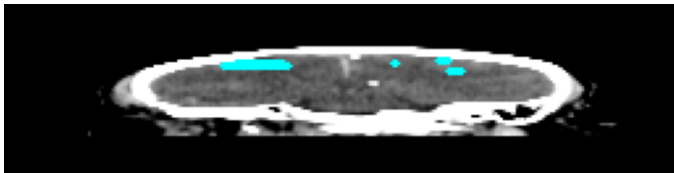

Coronal Eval Composite



Sagittal Image



Sagittal Ground Truth



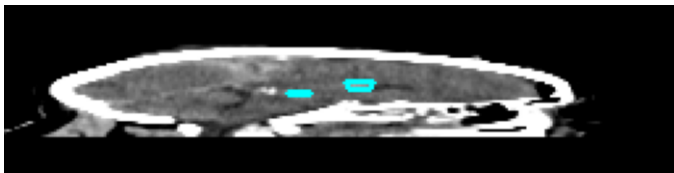

Sagittal Eval Composite

