Axial Image



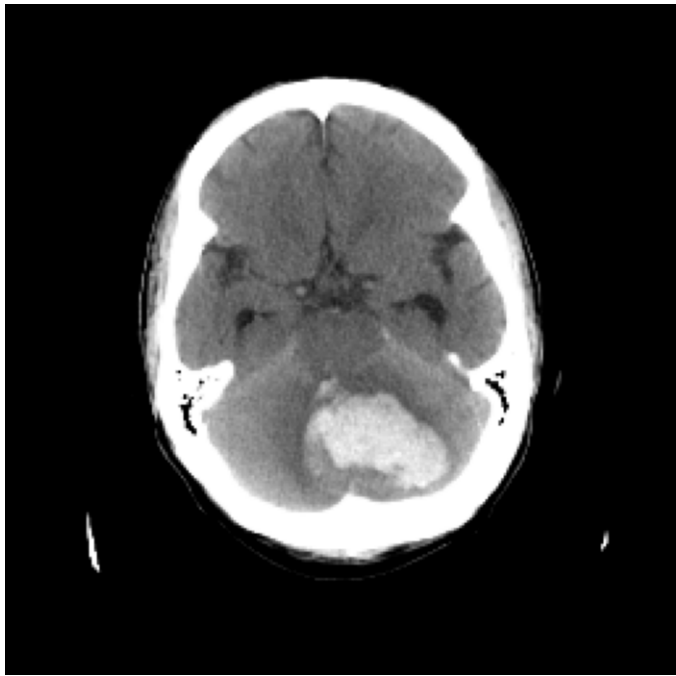

Axial Ground Truth



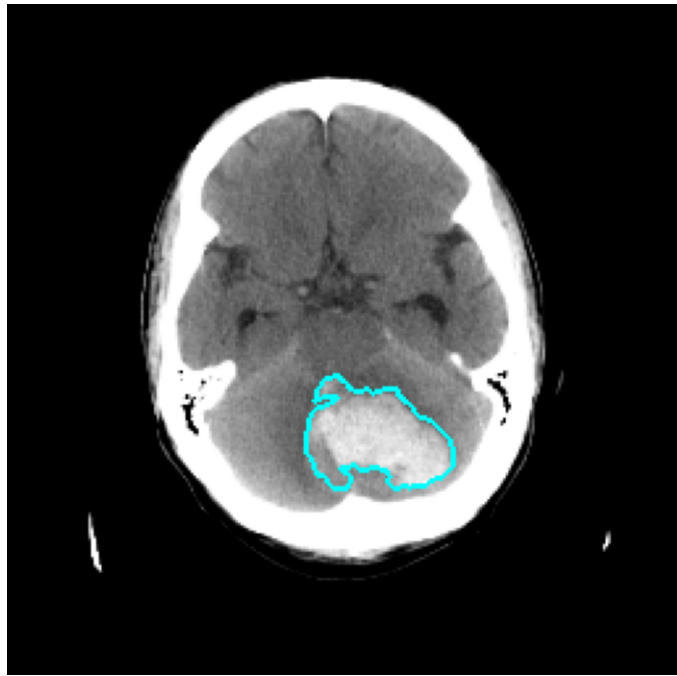

Axial Eval Composite



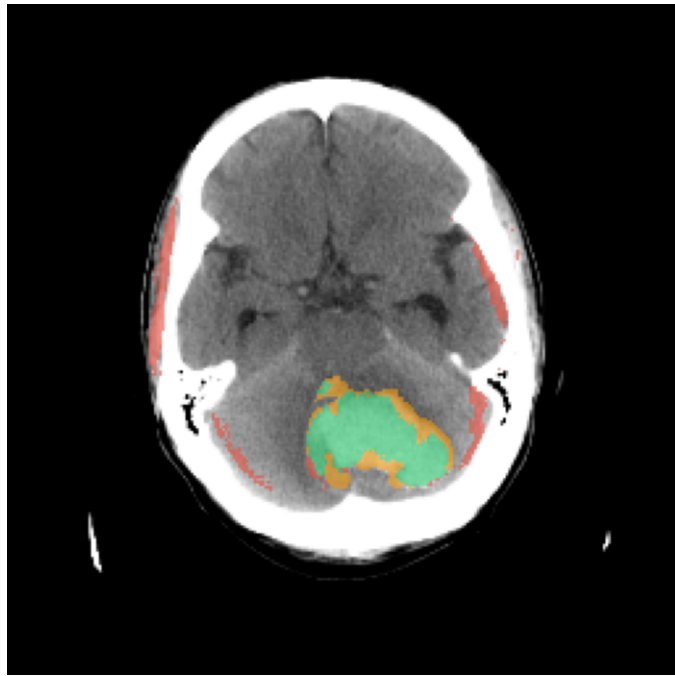

Patient: BHSD_0152
Dice: 0.4445 | IoU: 0.2858
Prec: 0.3272 | Rec: 0.6928 | Spec: 0.9978
TP: 4438 | FP: 9125 | FN: 1968 | TN: 4178773
GT Vol: 6406 | Pred Vol: 13563
Over-seg: +142.4% | Under-seg: -30.7%

Diagnosis:
Severe over-segmentation; spurious false-positive clusters present.

True Positive (TP)
False Positive (FP)
False Negative (FN)
Ground Truth

Coronal Image



Coronal Ground Truth



Coronal Eval Composite



Sagittal Image



Sagittal Ground Truth



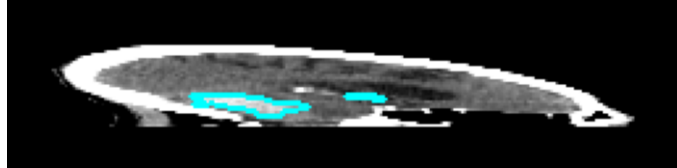

Sagittal Eval Composite

