Axial Image



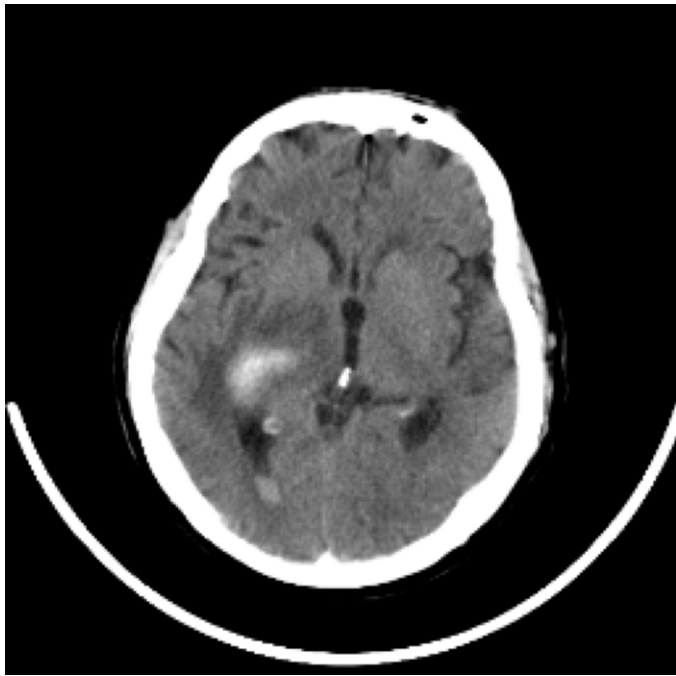

Axial Ground Truth



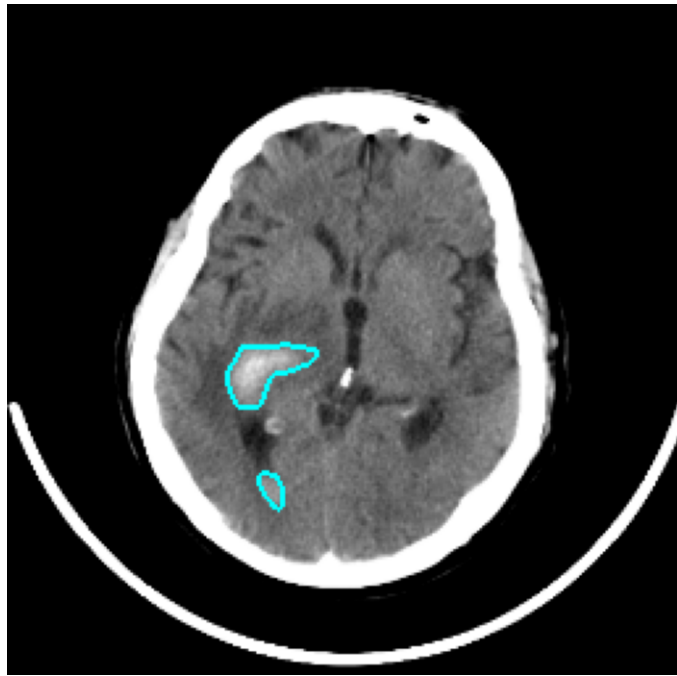

Axial Eval Composite



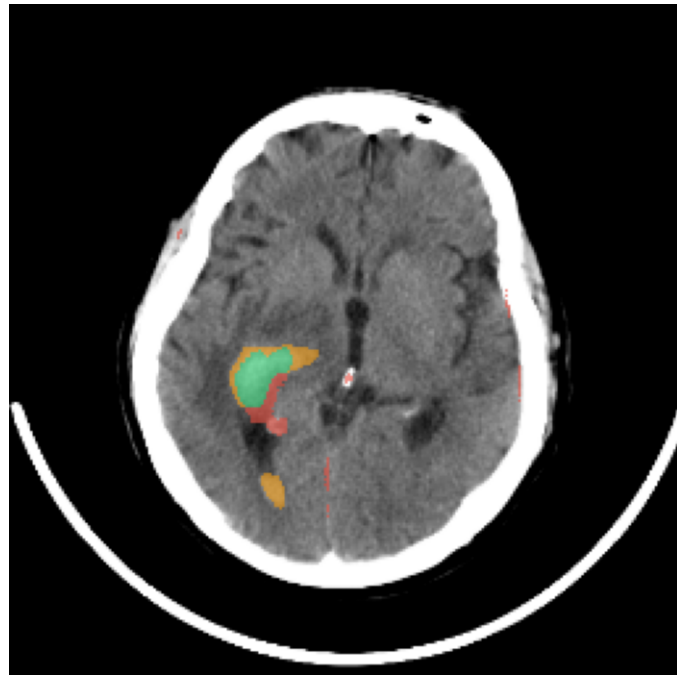

Patient: BHSD_0158
Dice: 0.4010 | IoU: 0.2508
Prec: 0.2950 | Rec: 0.6262 | Spec: 0.9990
TP: 1767 | FP: 4223 | FN: 1055 | TN: 4187259
GT Vol: 2822 | Pred Vol: 5990
Over-seg: +149.6% | Under-seg: -37.4%

Diagnosis:
Severe over-segmentation; spurious false-positive clusters present.

- True Positive (TP)
- False Positive (FP)
- False Negative (FN)
- Ground Truth

Coronal Image



Coronal Ground Truth



Coronal Eval Composite



Sagittal Image



Sagittal Ground Truth



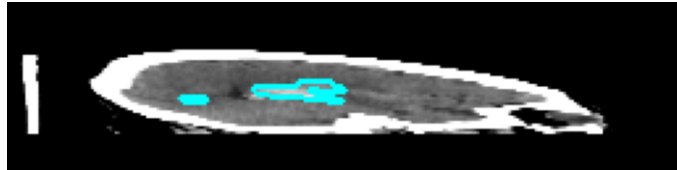

Sagittal Eval Composite

