Axial Image



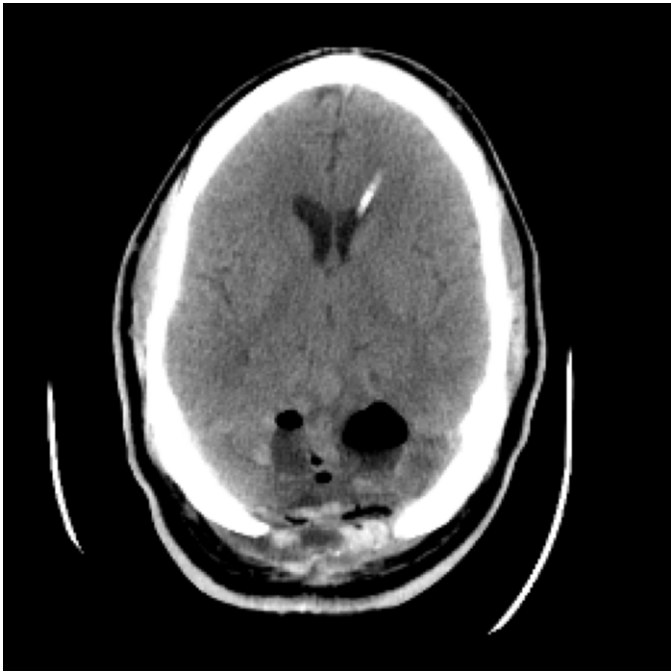

Axial Ground Truth



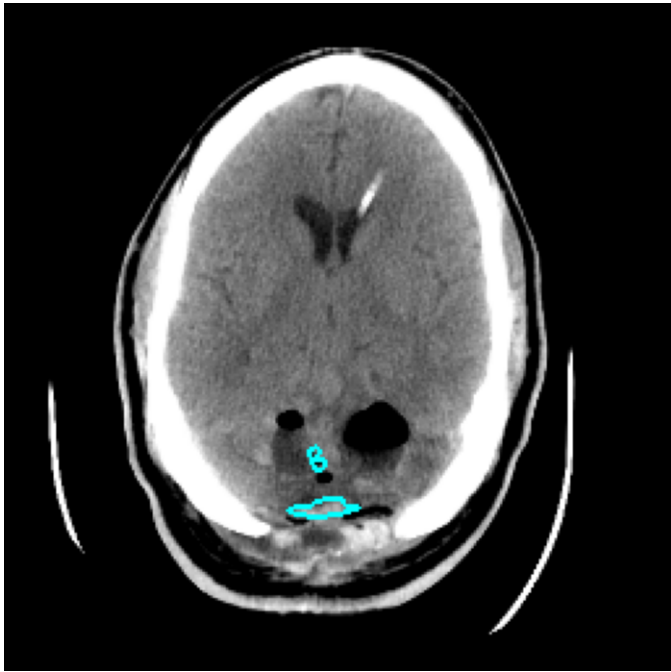

Axial Eval Composite

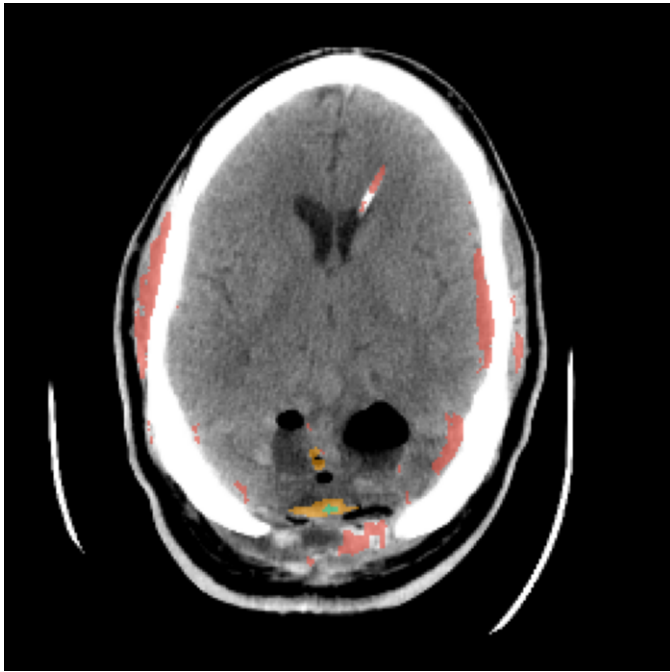

Patient: BHSD_0163
Dice: 0.0067 | IoU: 0.0033
Prec: 0.0036 | Rec: 0.0445 | Spec: 0.9978
TP: 33 | FP: 9109 | FN: 709 | TN: 4184453
GT Vol: 742 | Pred Vol: 9142
Over-seg: +1227.6% | Under-seg: -95.6%

Diagnosis:
Model struggled to segment small lesion structure.

- True Positive (TP)
- False Positive (FP)
- False Negative (FN)
- Ground Truth

Coronal Image



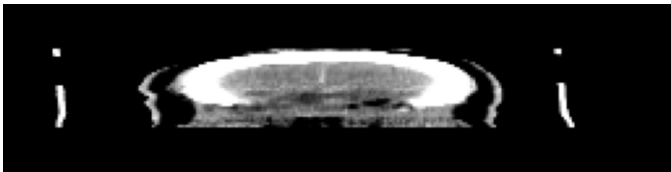

Coronal Ground Truth



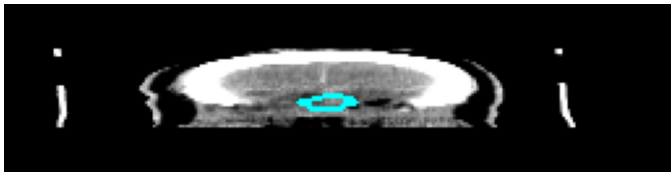

Coronal Eval Composite



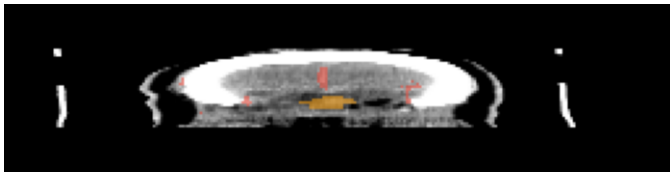

Sagittal Image



Sagittal Ground Truth



Sagittal Eval Composite

