Axial Image



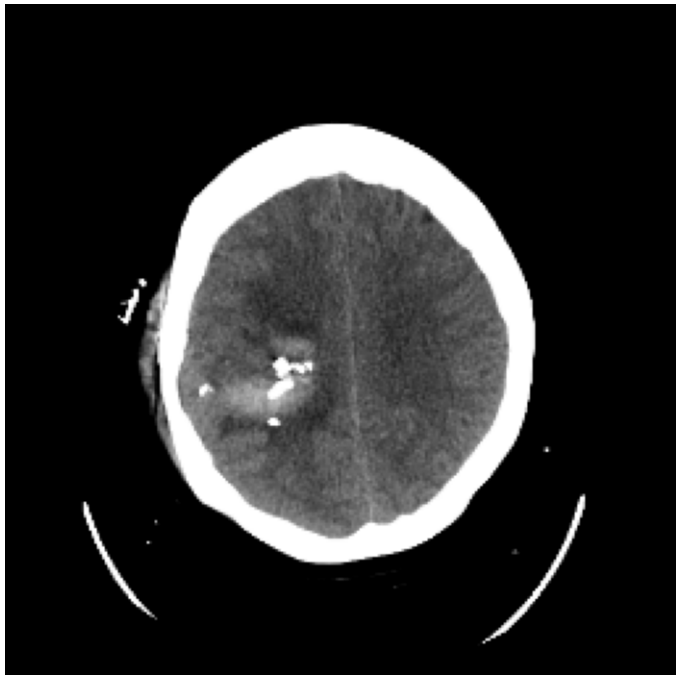

Axial Ground Truth



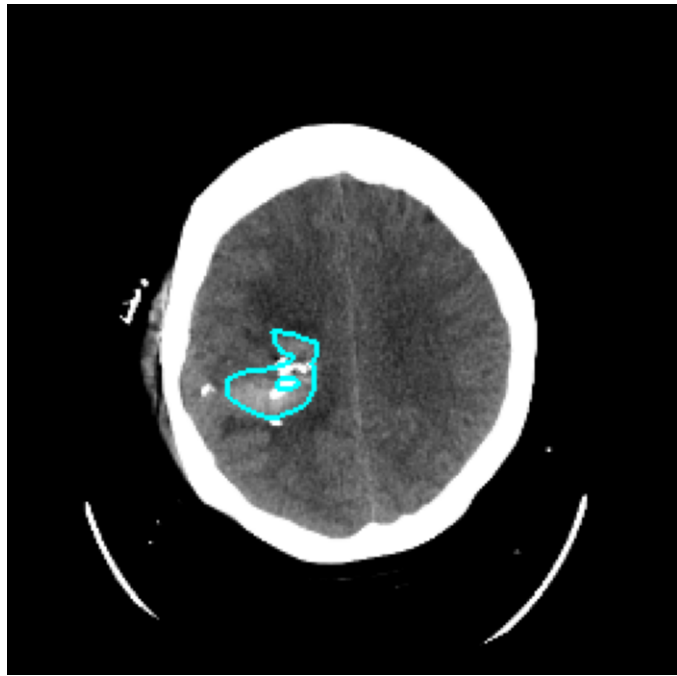

Axial Eval Composite

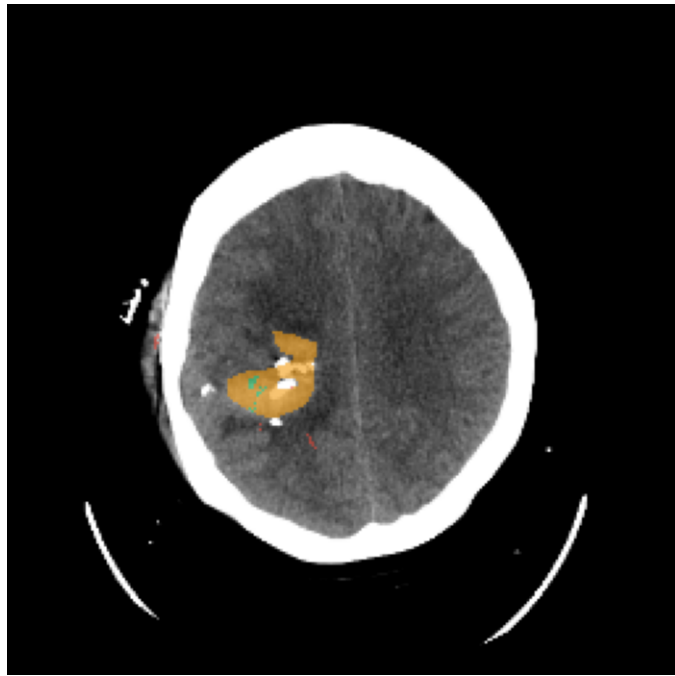

Patient: BHSD_0166
Dice: 0.0134 | IoU: 0.0068
Prec: 0.0130 | Rec: 0.0139 | Spec: 0.9996
TP: 22 | FP: 1669 | FN: 1563 | TN: 4191050
GT Vol: 1585 | Pred Vol: 1691
Over-seg: +105.3% | Under-seg: -98.6%

Diagnosis:
Severe over-segmentation; spurious false-positive clusters present.

True Positive (TP)
False Positive (FP)
False Negative (FN)
Ground Truth

Coronal Image



Coronal Ground Truth



Coronal Eval Composite



Sagittal Image



Sagittal Ground Truth



Sagittal Eval Composite

