Axial Image



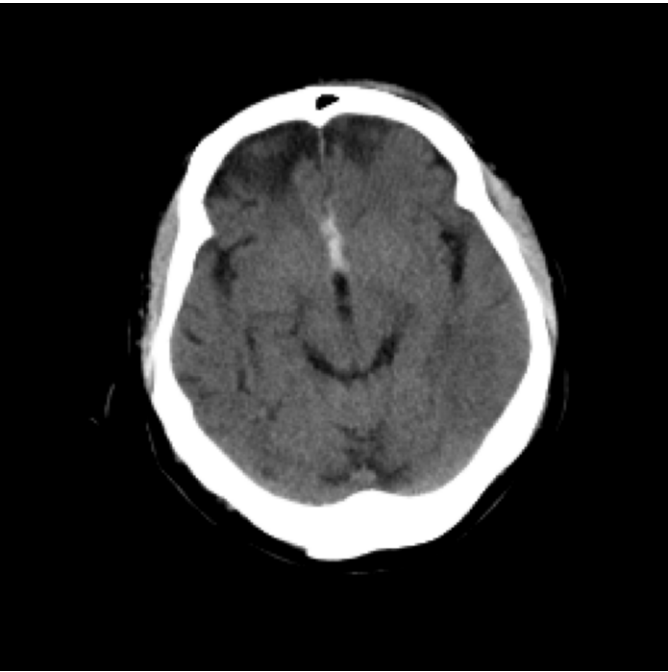

Axial Ground Truth



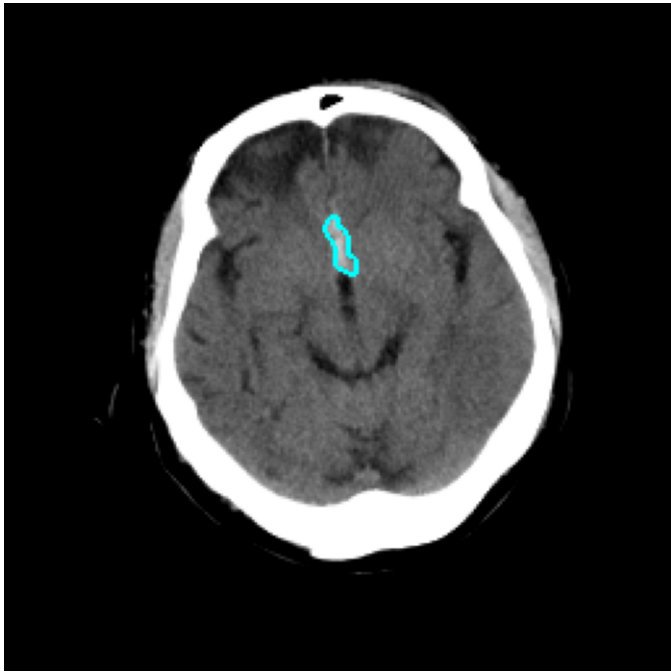

Axial Eval Composite

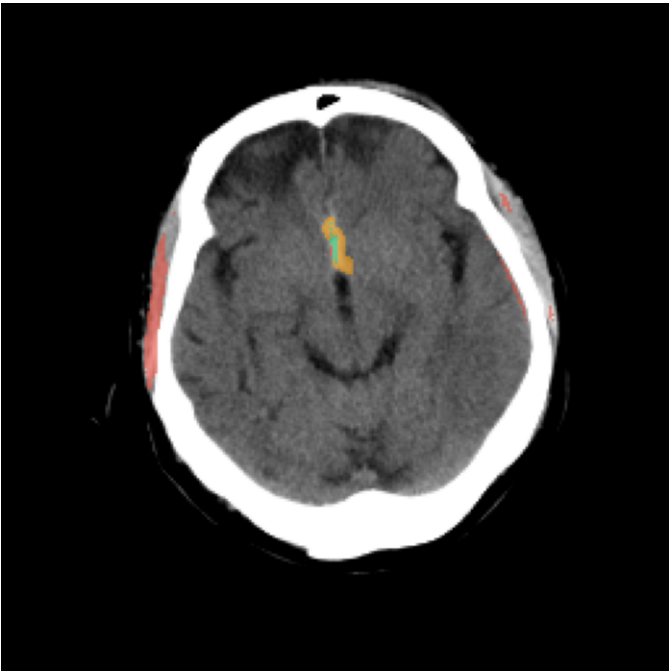

Patient: BHSD_0169
Dice: 0.0064 | IoU: 0.0032
Prec: 0.0033 | Rec: 0.1157 | Spec: 0.9980
TP: 28 | FP: 8527 | FN: 214 | TN: 4185535
GT Vol: 242 | Pred Vol: 8555
Over-seg: +3523.6% | Under-seg: -88.4%

Diagnosis:
Model struggled to segment small lesion structure.

- True Positive (TP)
- False Positive (FP)
- False Negative (FN)
- Ground Truth

Coronal Image



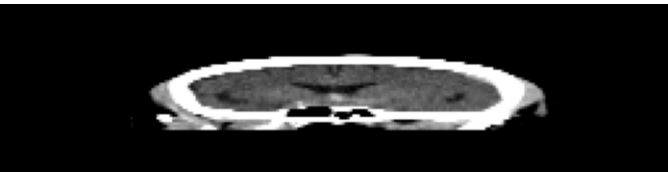

Coronal Ground Truth



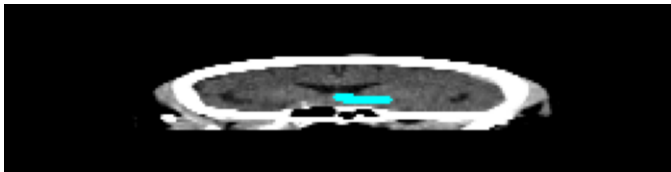

Coronal Eval Composite



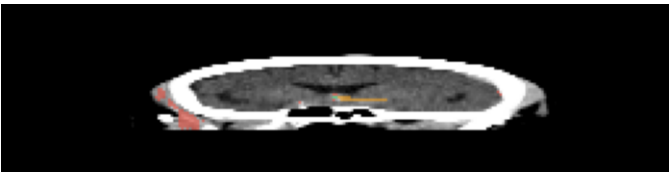

Sagittal Image



Sagittal Ground Truth



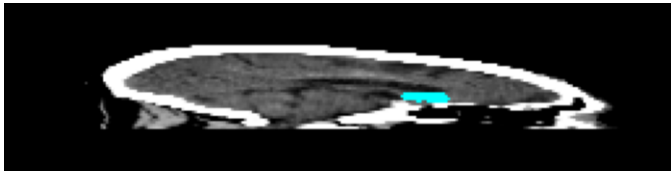

Sagittal Eval Composite

