Axial Image



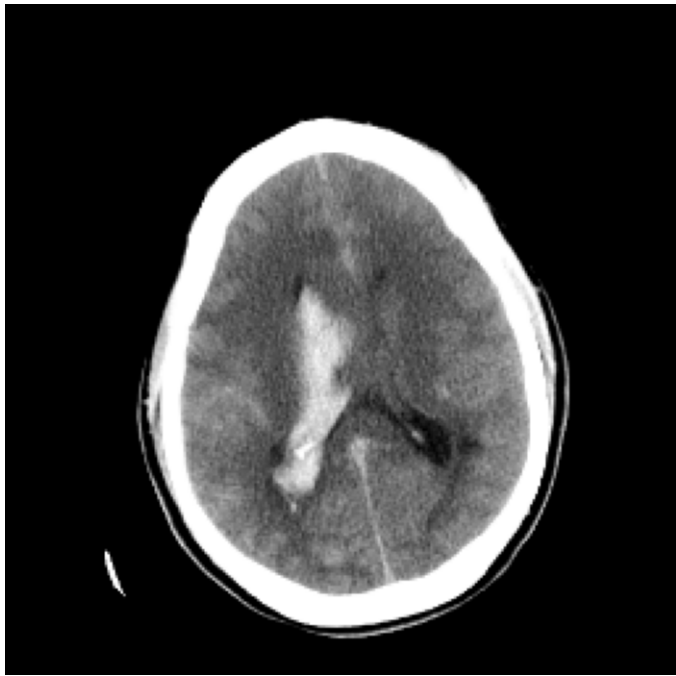

Axial Ground Truth



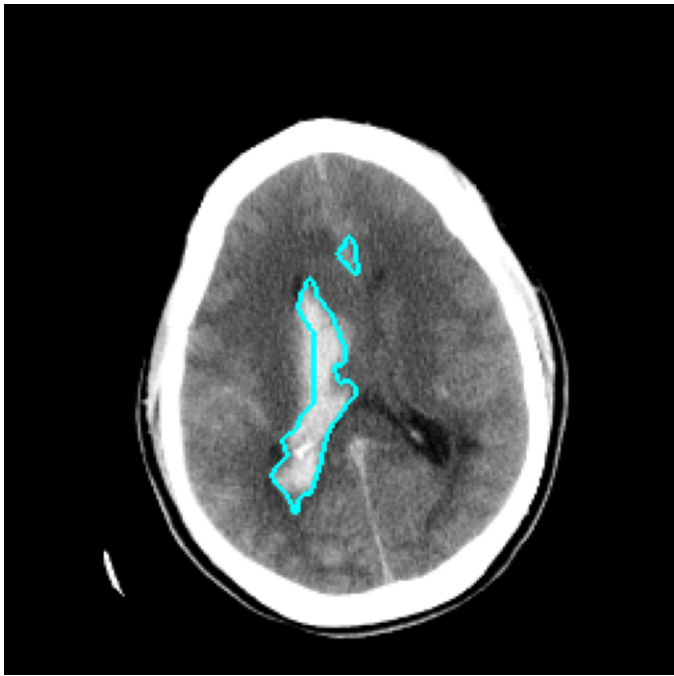

Axial Eval Composite



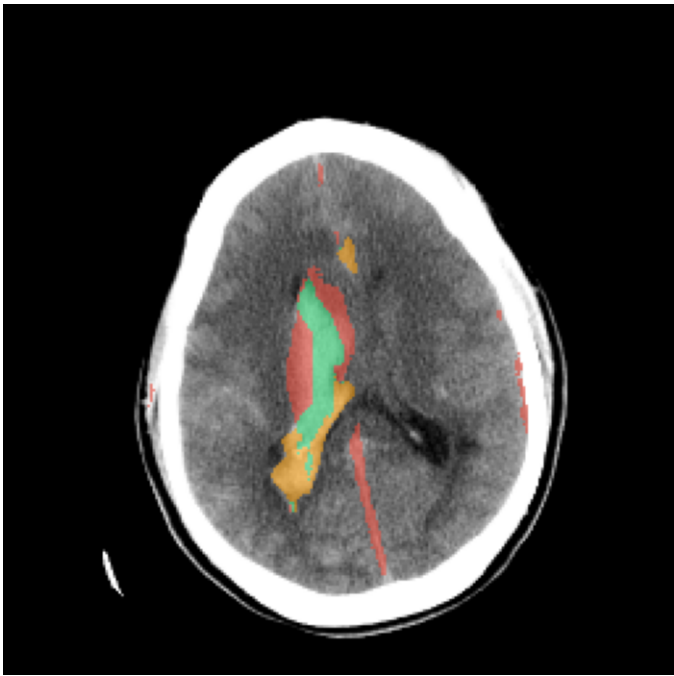

Patient: BHSD_0172
Dice: 0.1176 | IoU: 0.0625
Prec: 0.0678 | Rec: 0.4445 | Spec: 0.9956
TP: 1353 | FP: 18617 | FN: 1691 | TN: 4172643
GT Vol: 3044 | Pred Vol: 19970
Over-seg: +611.6% | Under-seg: -55.6%

Diagnosis:
Severe over-segmentation; spurious false-positive clusters present.

- True Positive (TP)
- False Positive (FP)
- False Negative (FN)
- Ground Truth

Coronal Image



Coronal Ground Truth



Coronal Eval Composite



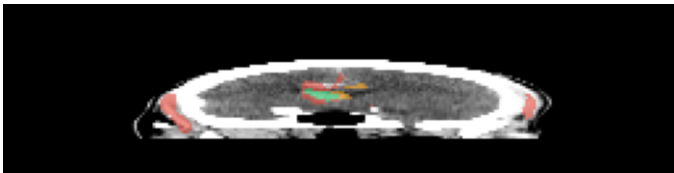

Sagittal Image



Sagittal Ground Truth



Sagittal Eval Composite

