Axial Image



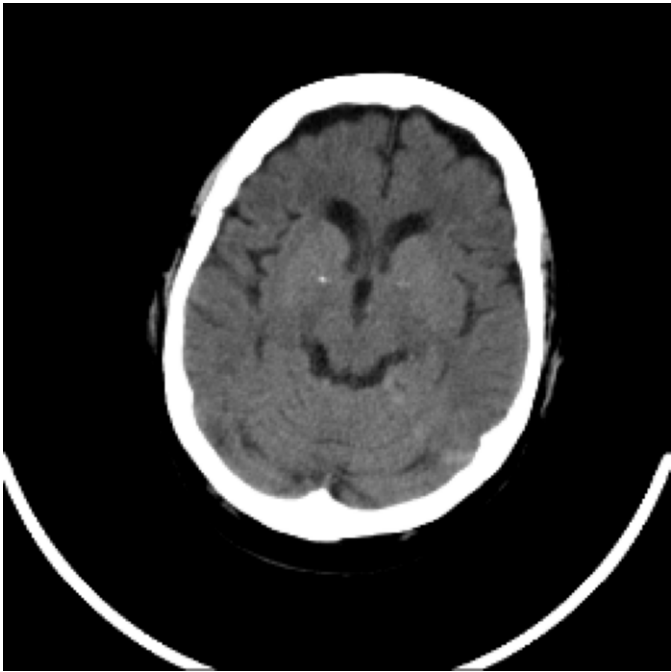

Axial Ground Truth



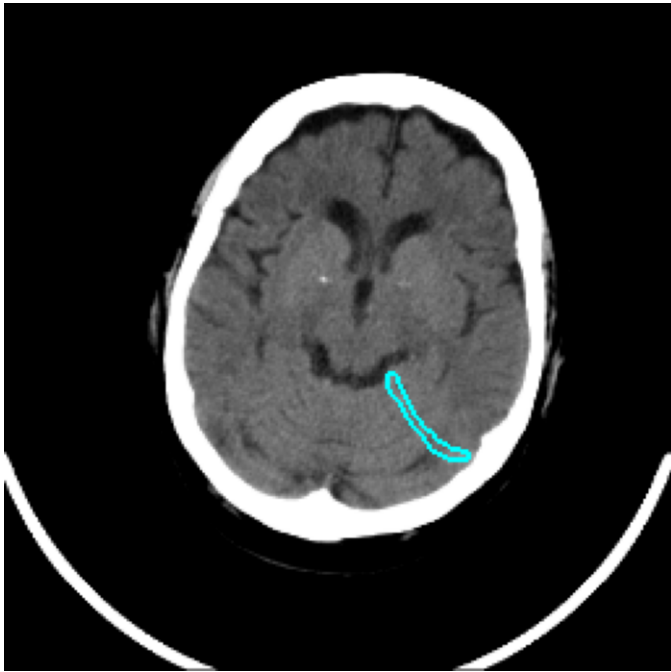

Axial Eval Composite

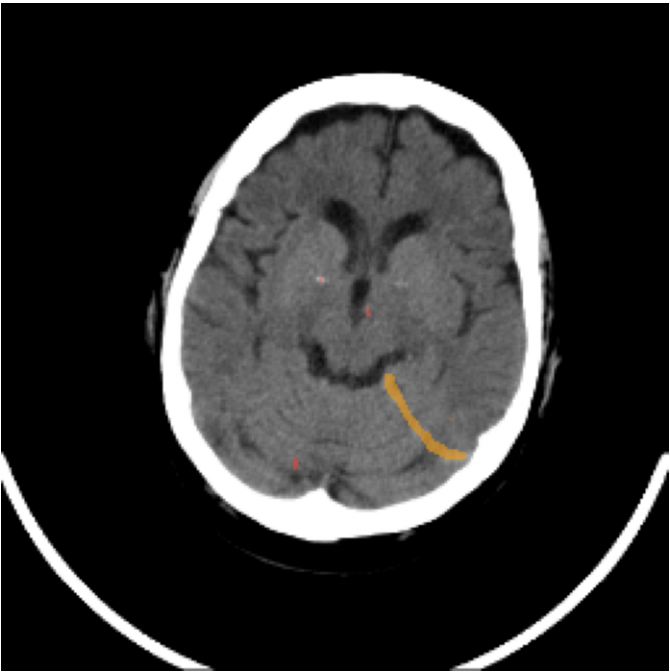

Patient: BHSD_0175
Dice: 0.1127 | IoU: 0.0597
Prec: 0.2005 | Rec: 0.0784 | Spec: 0.9999
TP: 75 | FP: 299 | FN: 882 | TN: 4193048
GT Vol: 957 | Pred Vol: 374
Over-seg: +31.2% | Under-seg: -92.2%

Diagnosis:
Model struggled to segment small lesion structure.

- True Positive (TP)
- False Positive (FP)
- False Negative (FN)
- Ground Truth

Coronal Image



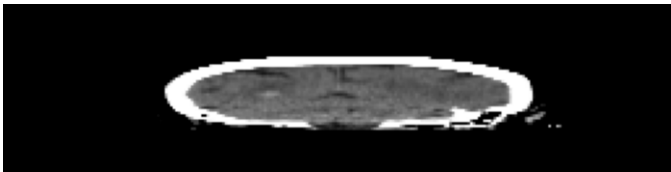

Coronal Ground Truth



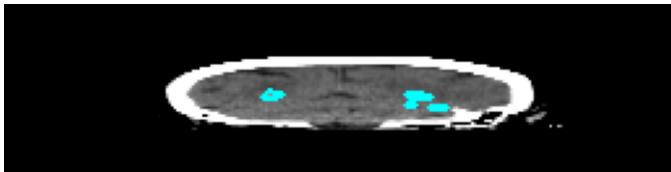

Coronal Eval Composite



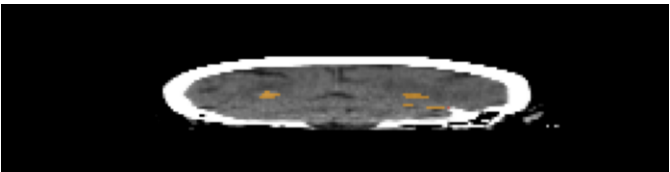

Sagittal Image



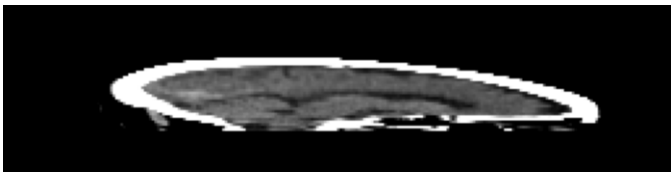

Sagittal Ground Truth



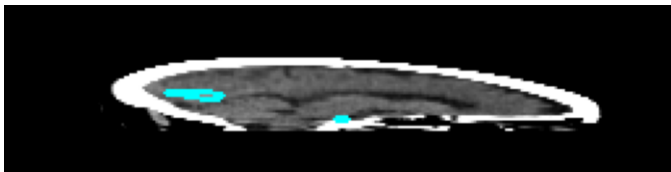

Sagittal Eval Composite

