Axial Image



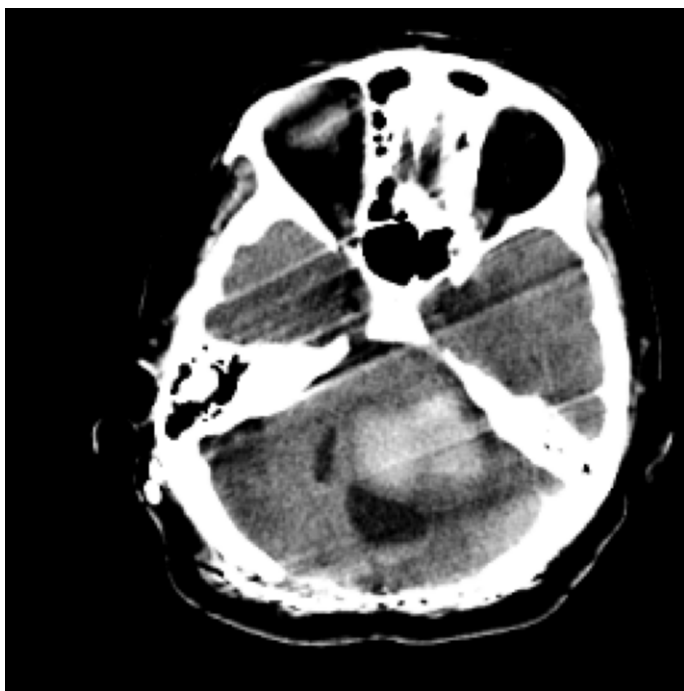

Axial Ground Truth



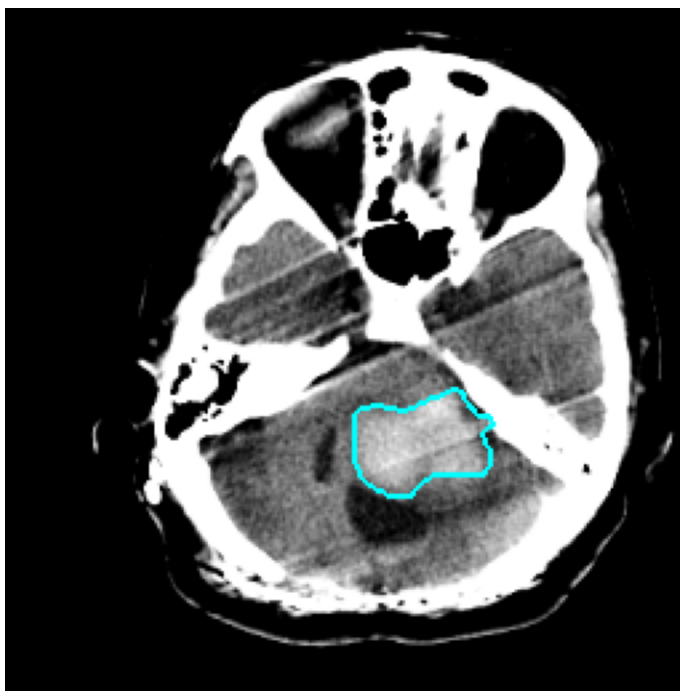

Axial Eval Composite



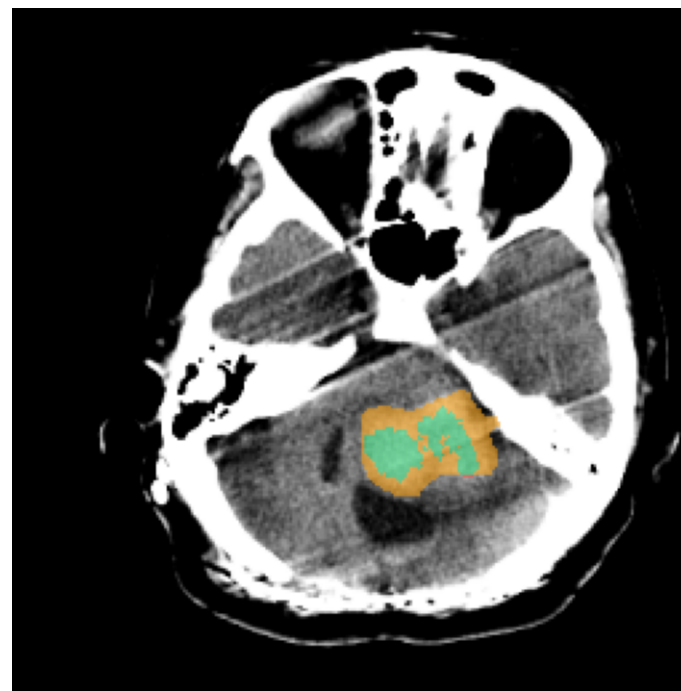

Patient: BHSD_0179
 Dice: 0.4503 | IoU: 0.2906
 Prec: 0.7760 | Rec: 0.3172 | Spec: 0.9999
 TP: 1569 | FP: 453 | FN: 3378 | TN: 4188904
 GT Vol: 4947 | Pred Vol: 2022
 Over-seg: +9.2% | Under-seg: -68.3%

Diagnosis:
 Severe under-segmentation; missed significant hemorrhage portions.

True Positive (TP)
 False Positive (FP)
 False Negative (FN)
 Ground Truth

Coronal Image



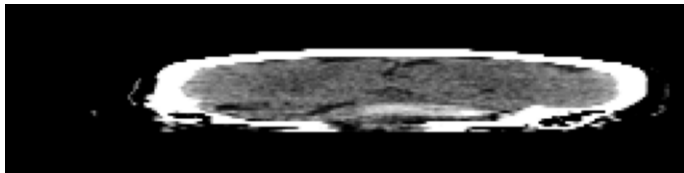

Coronal Ground Truth



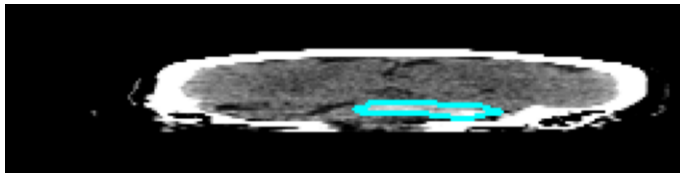

Coronal Eval Composite



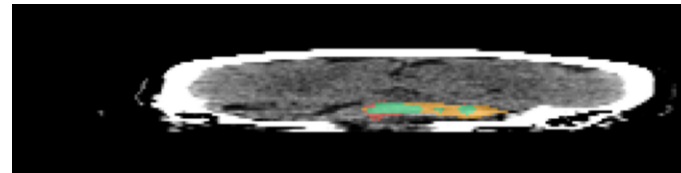

Sagittal Image



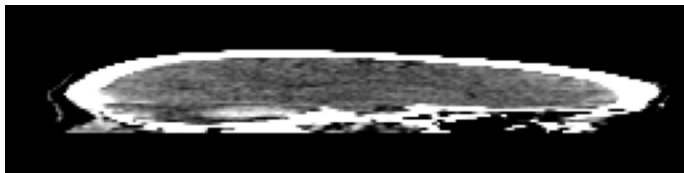

Sagittal Ground Truth



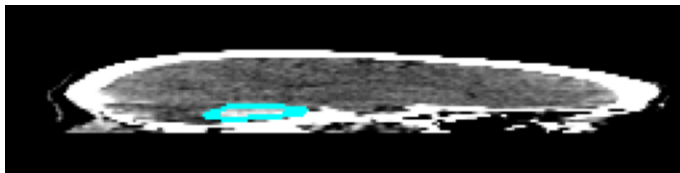

Sagittal Eval Composite

