Axial Image



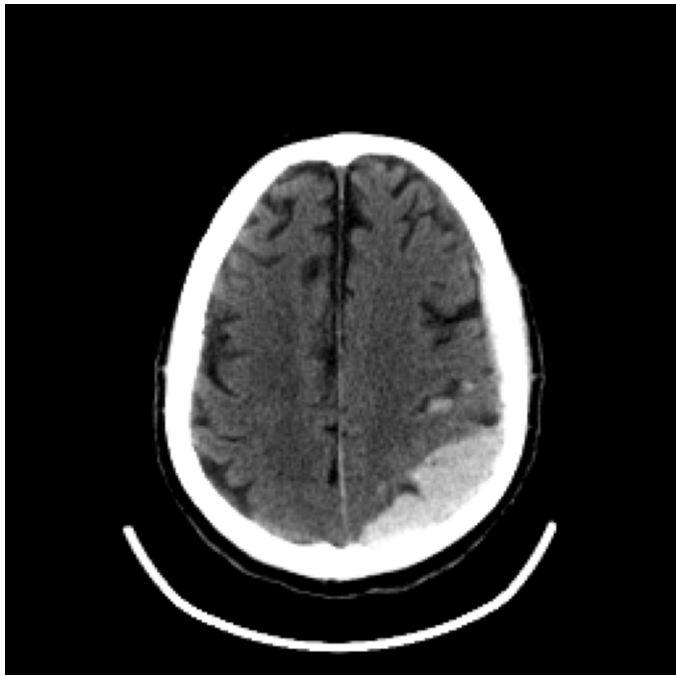

Axial Ground Truth



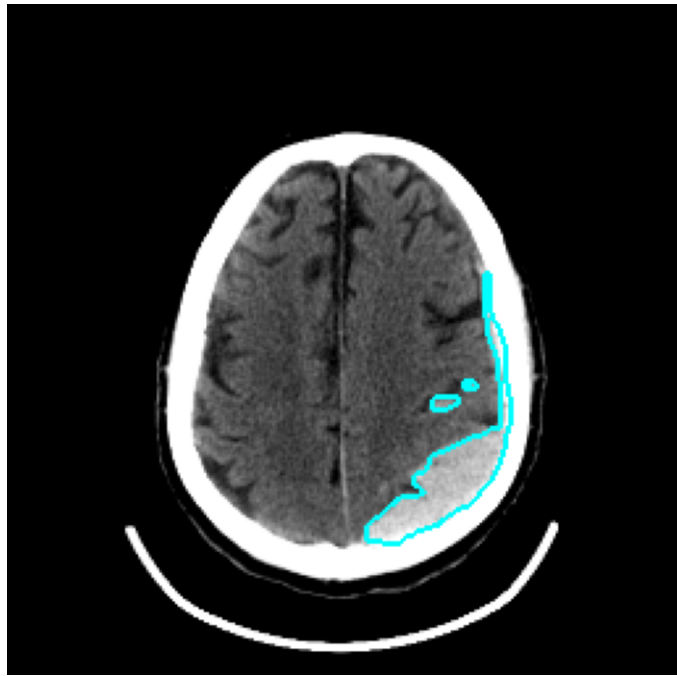

Axial Eval Composite

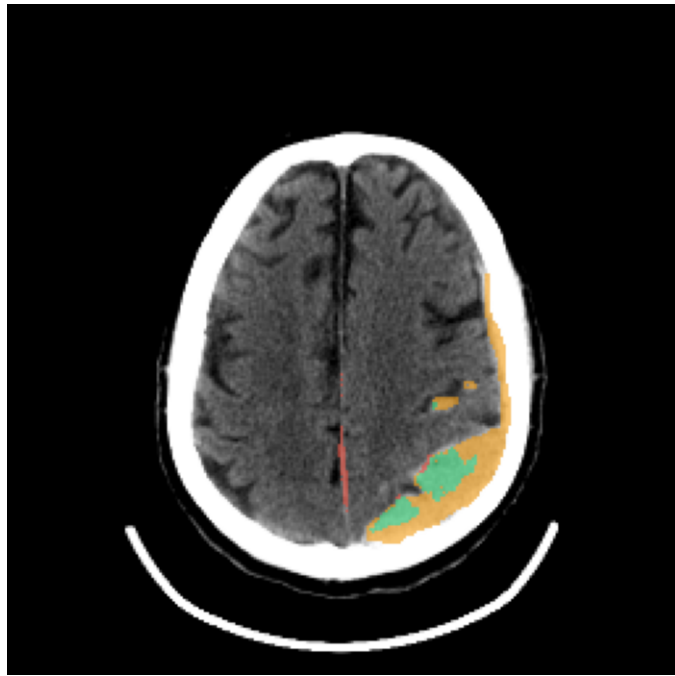

Patient: BHSD_0180
Dice: 0.1684 | IoU: 0.0919
Prec: 0.1647 | Rec: 0.1723 | Spec: 0.9983
TP: 1396 | FP: 7079 | FN: 6708 | TN: 4179121
GT Vol: 8104 | Pred Vol: 8475
Over-seg: +87.4% | Under-seg: -82.8%

Diagnosis:
Severe over-segmentation; spurious false-positive clusters present.

True Positive (TP)
False Positive (FP)
False Negative (FN)
Ground Truth

Coronal Image



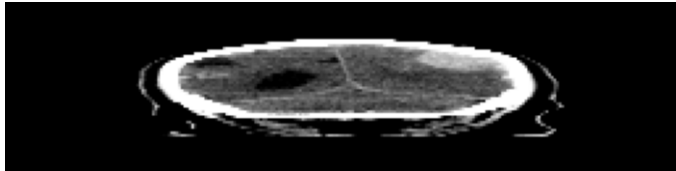

Coronal Ground Truth



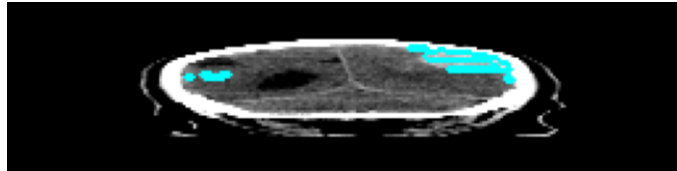

Coronal Eval Composite



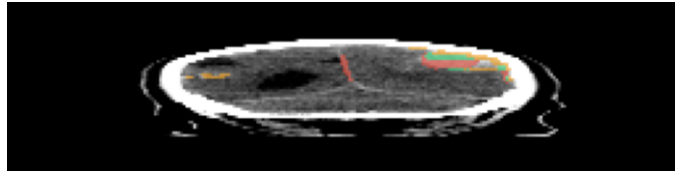

Sagittal Image



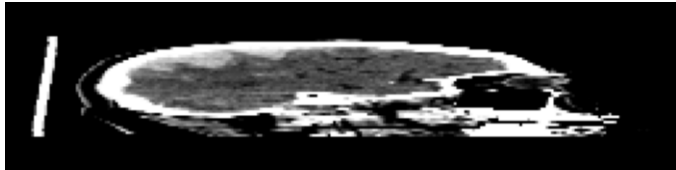

Sagittal Ground Truth



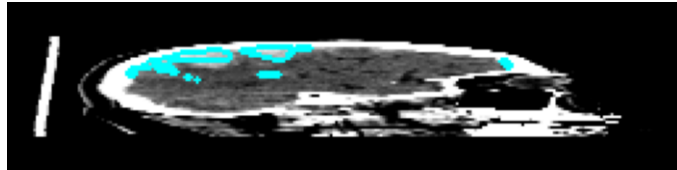

Sagittal Eval Composite

