Axial Image



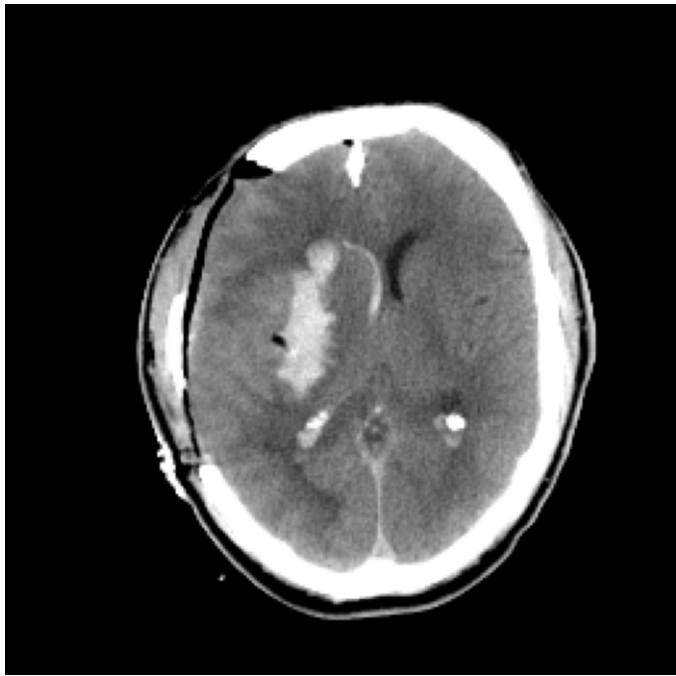

Axial Ground Truth



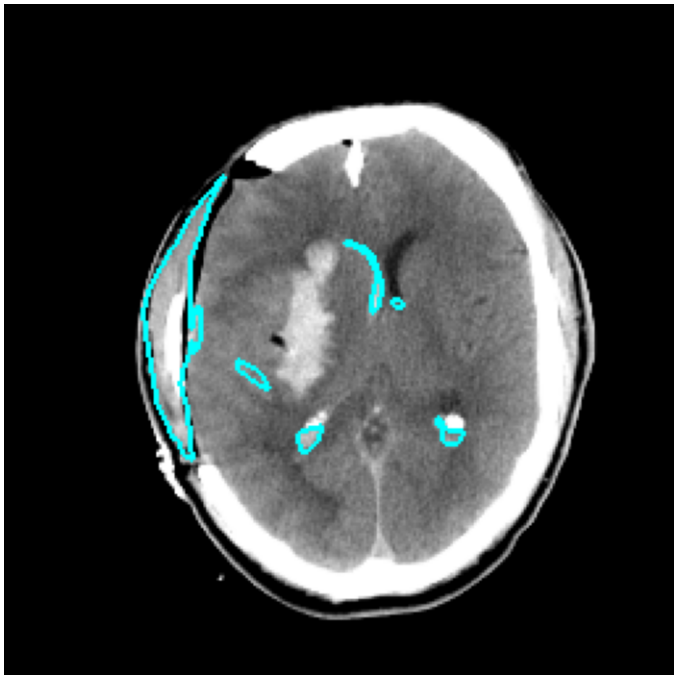

Axial Eval Composite

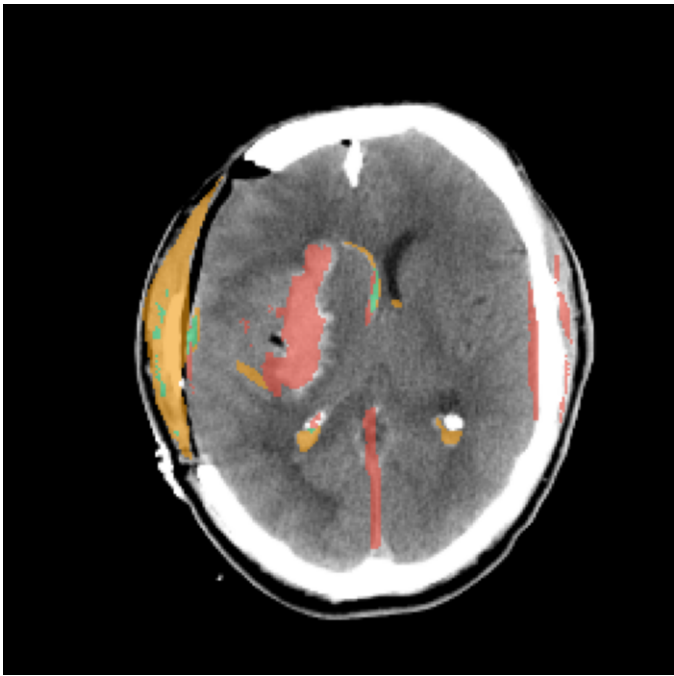

Patient: BHSD_0189
Dice: 0.1299 | IoU: 0.0695
Prec: 0.1132 | Rec: 0.1525 | Spec: 0.9965
TP: 1867 | FP: 14632 | FN: 10375 | TN: 4167430
GT Vol: 12242 | Pred Vol: 16499
Over-seg: +119.5% | Under-seg: -84.7%

Diagnosis:
Severe over-segmentation; spurious false-positive clusters present.

- True Positive (TP)
- False Positive (FP)
- False Negative (FN)
- Ground Truth

Coronal Image



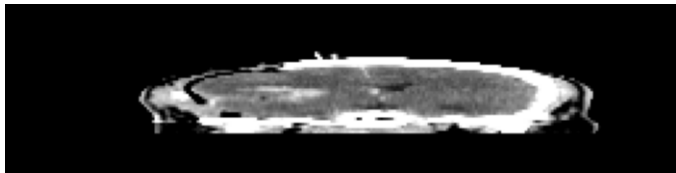

Coronal Ground Truth



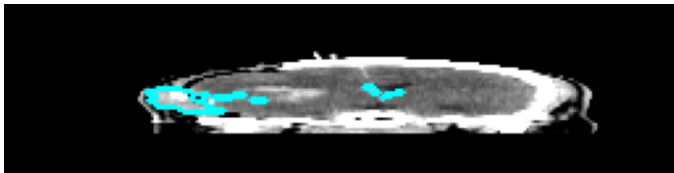

Coronal Eval Composite



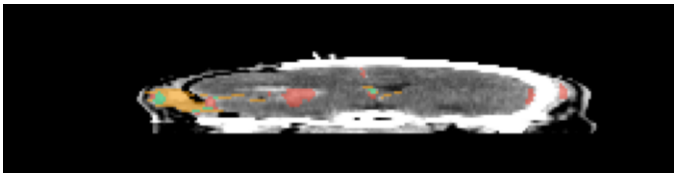

Sagittal Image



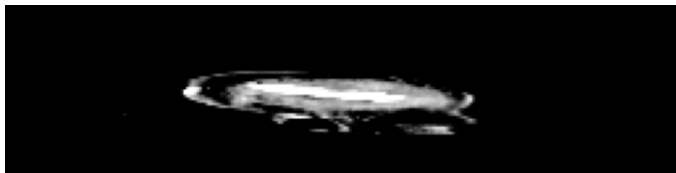

Sagittal Ground Truth



Sagittal Eval Composite

