Axial Image



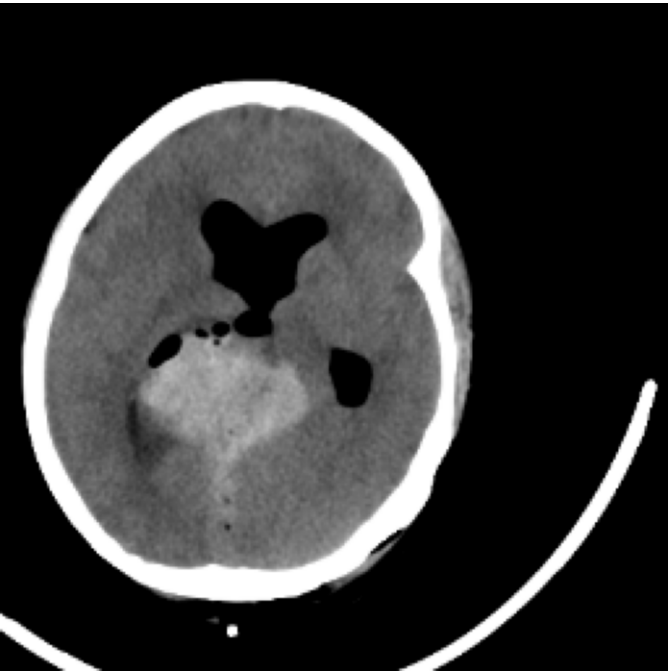

Axial Ground Truth



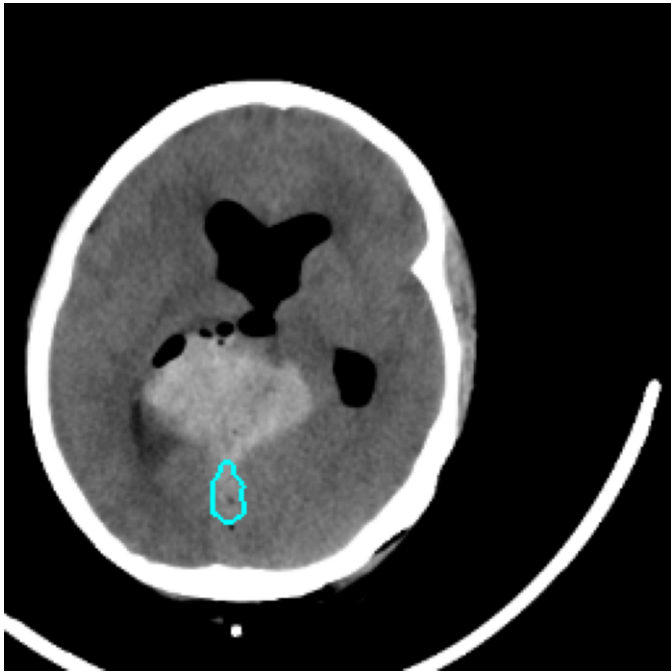

Axial Eval Composite



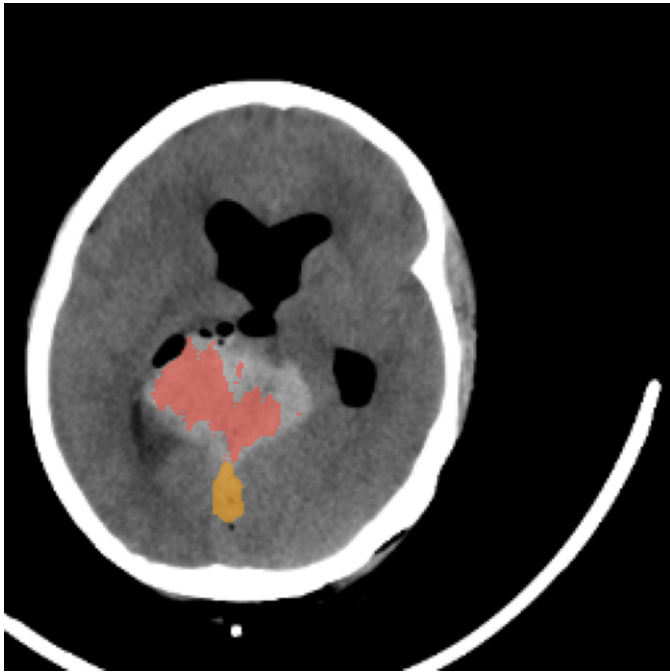

Patient: BHSD_0190
Dice: 0.0055 | IoU: 0.0028
Prec: 0.0031 | Rec: 0.0221 | Spec: 0.9984
TP: 21 | FP: 6665 | FN: 931 | TN: 4186687
GT Vol: 952 | Pred Vol: 6686
Over-seg: +700.1% | Under-seg: -97.8%

Diagnosis:
Model struggled to segment small lesion structure.

- True Positive (TP)
- False Positive (FP)
- False Negative (FN)
- Ground Truth

Coronal Image



Coronal Ground Truth



Coronal Eval Composite



Sagittal Image



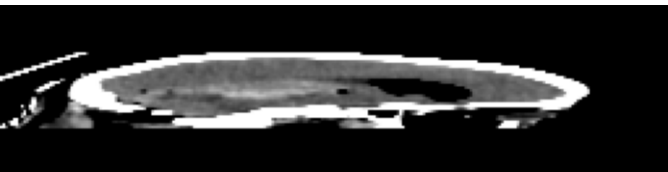

Sagittal Ground Truth



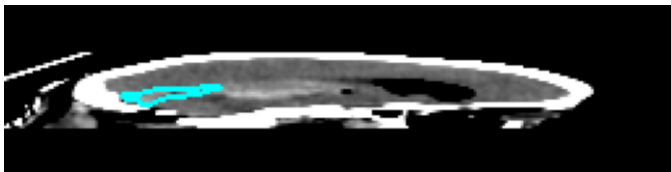

Sagittal Eval Composite

