Axial Image



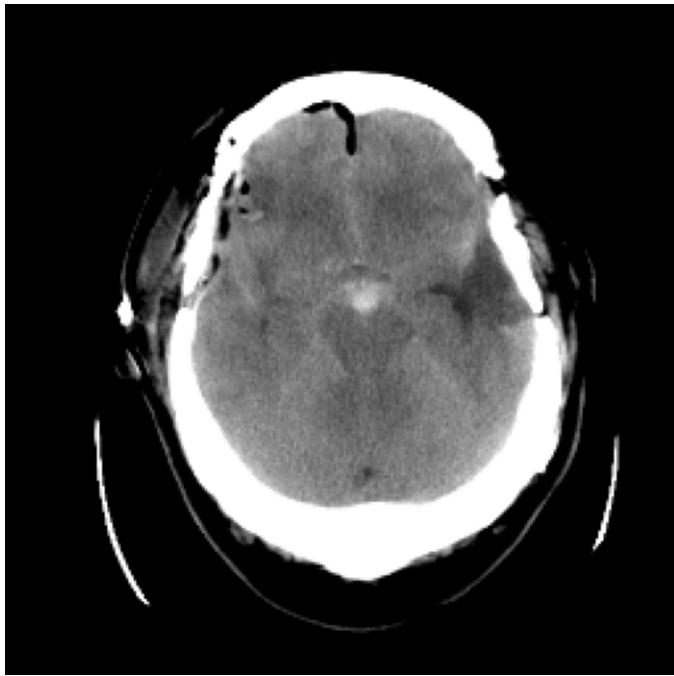

Axial Ground Truth



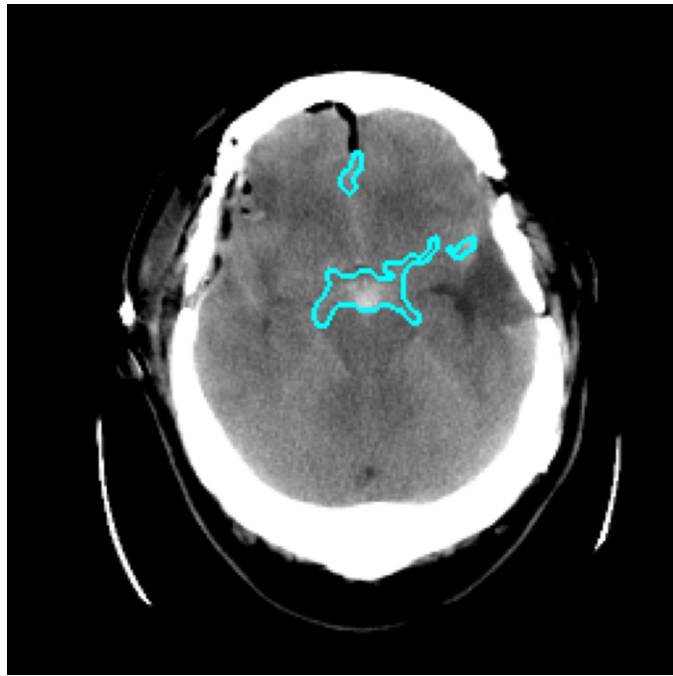

Axial Eval Composite



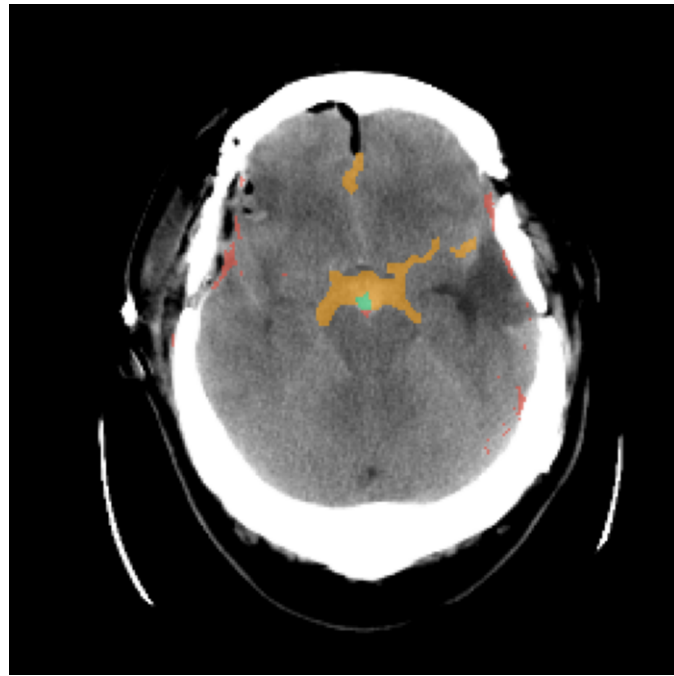

Patient: BHSD_0191
Dice: 0.0336 | IoU: 0.0171
Prec: 0.0246 | Rec: 0.0529 | Spec: 0.9988
TP: 128 | FP: 5079 | FN: 2292 | TN: 4186805
GT Vol: 2420 | Pred Vol: 5207
Over-seg: +209.9% | Under-seg: -94.7%

Diagnosis:
Severe over-segmentation; spurious false-positive clusters present.

True Positive (TP)
False Positive (FP)
False Negative (FN)
Ground Truth

Coronal Image



Coronal Ground Truth



Coronal Eval Composite



Sagittal Image



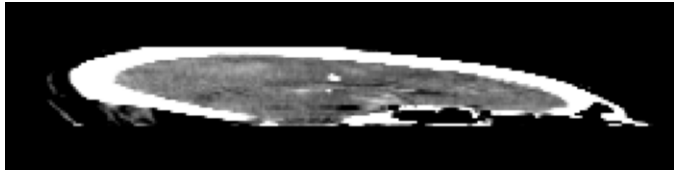

Sagittal Ground Truth



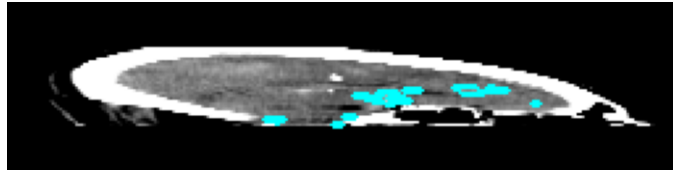

Sagittal Eval Composite

